**OPEN ACCESS** 

entire Editorial Board visit : University
//www.surgicalneurologyint.com

James I. Ausman, MD, PhD University of California, Los Angeles, CA, USA

Case Report

# Postoperative cerebral myiasis: A rare cause of wound dehiscence in developing countries

Juliano N. Navarro, Raphael V. Alves

Department of Neurosurgery, Hospital Municipal Pimentas Bonsucesso, Guarulhos, São Paulo, Brazil

 $E\text{-}mail:*Juliano\:N.\:Navarro:-navarrojuliano@gmail.com;\:Raphael\:V.\:Alves:-raphaelvalves@yahoo.com.br*Corresponding author$ 

Received: 20 January 16 Accepted: 26 May 16 Published: 23 June 16

#### **Abstract**

**Background:** Cerebral myiasis is a rare parasitic disease, especially in postoperative neurological surgery.

**Case Description:** We report a case of postoperative myiasis in a patient who underwent a craniotomy for resection of metastatic melanoma, evolving with wound dehiscence due to myiasis in the operative wound.

**Conclusion:** Myiasis infestation should be a differential diagnosis of surgical wound dehiscence, particularly when the classic signs of inflammation are not present and computed tomography of the brain shows signs suggestive of this disease entity.

**Key Words:** Myiasis, neurosurgical procedure, postoperative period

#### Video Available on: www.surgicalneurologyint.com

### Access this article online

## Website:

www.surgicalneurologyint.com

#### DOI:

10.4103/2152-7806.184581

Quick Response Code:



#### **INTRODUCTION**

Myiasis is an infection caused by a fly larva, usually occurring in tropical and subtropical areas. There are many ways for flies to transmit their larvae to human beings. Some flies attach their eggs on mosquitoes and wait for them to bite a human host, and then the larvae enter through these lesions.<sup>[1]</sup>

Other flies' larvae burrow into the skin. They can enter the skin through people's bare feet when they walk through soil containing fly eggs or attach themselves to people's clothes and then burrow into their skin. Some flies put their larvae on or near a wound or sore, depositing eggs in sloughing-off dead tissue.<sup>[1]</sup>

Human cerebral myiasis is an exceedingly rare condition and is almost never encountered by physicians.<sup>[2,5]</sup> There are no reports of post-craniotomy brain myiasis in the literature, even in developing countries.

Jan *et al.* described intranasal myiasis after a transnasal skull base surgery. [4] Terterov *et al.* mentioned that only eight cases of cerebral myiasis in humans have been reported worldwide and just one in the United States until their publication in 2010. [5]

#### **CASE DESCRIPTION**

A 36-year-old patient was taken into the emergency room with an acute decreased level of consciousness. On clinical examination, he was comatose, had 8 points on the Glasgow Coma Scale, no apparent focal deficit, and right inguinal lymphadenomegaly. His wife reported that he had been subjected to the treatment of cutaneous melanoma at another hospital for approximately 1 year.

Emergency brain computed tomography (CT) showed the left frontal tumor lesion with significant mass effect [Figure 1a] that was operated by craniectomy immediately [Figure 1b]. Because of the clinical stage of comatose on admission and evidence of cerebral edema

This is an open access article distributed under the terms of the Creative Commons Attribution-NonCommercial-ShareAlike 3.0 License, which allows others to remix, tweak, and build upon the work non-commercially, as long as the author is credited and the new creations are licensed under the identical terms.

For reprints contact: reprints@medknow.com

How to cite this article: Navarro JN, Alves RV. Postoperative cerebral myiasis: A rare cause of wound dehiscence in developing countries. Surg Neurol Int 2016;7:69. http://surgicalneurologyint.com/Postoperative-cerebral-myiasis:-A-rare-cause-of-wound-dehiscence-in-developing-countries/

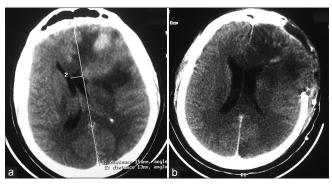

Figure I: (a) Computed tomography (CT) of the skull showing cerebral mass, with marked mass effect. (b) CT showing tumor resection

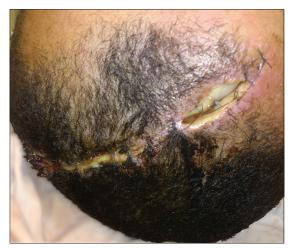

Figure 2: Dehiscence, without secretion, hyperthermia or important hyperemia

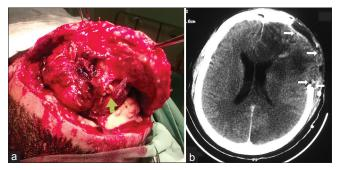

Figure 3:(a) Surgical reapproach showing the presence of larvae on the surgical bed (arrow). (b) Computed tomography showing small, rounded, and regular hypodense images at the surgical site (arrows)

during surgical resection of the lesion, we chose to keep the patient in deep sedation and neurological intensive care for intracranial hypertension. On the 7<sup>th</sup> postoperative day, his level of awareness did not improve, and the wound became dehiscent [Figure 2]. Reoperation showed the presence of larvae on the surgical bed [Figure 3a; Video 1] that were removed and treated using tweezers, place cleaning, debridement, administering ivermectin by nasogastric tube, along with broad-spectrum antibiotics.

Faced with unexpected intraoperative findings, the postoperative CT was revised. Hypodense small, rounded, and regular images were identified at the surgical site [Figure 3b]. These images suggest the radiological diagnosis of the parasite larvae.<sup>[3]</sup>

He developed partial neurological improvement and received medical release with a Prognostic Glasgow Score of 2. Metastatic melanoma was the pathological diagnosis of the previously resected tumor.

We believe that the last infestation route, cited earlier in this article, has occurred in our case (flies lay their larvae in or near an operative wound).

#### CONCLUSION

Although rare, brain myiasis should be a differential diagnosis of surgical wound dehiscence in developing countries. This differential diagnosis should be remembered, particularly when the classic signs of inflammation are not present and brain CT shows hypodense round and regular lesions on imaging.

# Financial support and sponsorship

#### **Conflicts of interest**

There are no conflicts of interest.

#### **REFERENCES**

- cdc.gov/parasites/myiasis. Atlanta, GA: Centers for Disease Control and Prevention. Available from: www.cdc.gov/parasites/myiasis. [Last accessed on 2016 Feb 01].
- Cheshier SH, Bababeygy SR, Higgins D, Parsonnet J, Huhn SL. Cerebral myiasis associated with angiosarcoma of the scalp: Case report. Neurosurgery 2007;61:E167.
- Fidalgo LE, López-Beceiro AM, Vila-Pastor M, Martínez-Carrasco C, Barreiro-Vázquez JD, Pérez JM. Use of computed tomography as a non-invasive method for diagnosing cephenemyiosis in roe deer (Capreolus capreolus). Med Vet Entomol 2015;29:110-3.
- Jan TA, Redjal N, Walcott BP, Sheth SA. Intranasal myiasis: A rare complication of transnasal skull base surgery. J Clin Neurosci 2013;20:1178-80.
- Terterov S, Taghva A, MacDougall M, Giannotta S. Posttraumatic human cerebral myiasis. World Neurosurg 2010;73:557-9.