

SNI: Neuro-Oncology

**OPEN ACCESS** 

For entire Editorial Board visit : http://www.surgicalneurologyint.com Daniel Silbergeld, University of Washington Medical Center, Seattle, Washington, USA

## Case Report

# Discrepancy between radiological and histological findings in ganglioglioma of the optic chasm: Case report

Yoshito Sugita, Masahiro Sawada, Toshihiro Munemitsu, Tatsuya Higashi<sup>1</sup>, Masato Hojo

Department of Neurosurgery, Shiga Medical Center for Adults, <sup>1</sup>Shiga Medical Center Research Institute, Shiga, Japan

E-mail:Yoshito Sugita - sugita4410@gmail.com; Masahiro Sawada - masahirosawada1@gmail.com; Toshihiro Munemitsu - evzwnb5150@gmail.com; Tatsuya Higashi - higashi.tatsuya@qst.go.jp; \*Masato Hojo - mhojo@kuhp.kyoto-u.ac.jp \*Corresponding author

Received: 15 July 16 Accepted: 07 May 17 Published: 11 July 17

#### Abstract

**Background:** Gangliogliomas involving the optic nerve or chiasm are extremely rare tumors, which can be confused radiologically with other neoplasms.  $\alpha$ -[*N*-methyl-<sup>11</sup>C]-methylaminoisobutyric acid (<sup>11</sup>C-MeAIB) is a new artificial amino acid positron emission tomography (PET) tracer, which is metabolically more stable *in vivo* and may be more specific for tumors than <sup>11</sup>C-methionine. However, the utility of <sup>11</sup>C-MeAIB PET in the diagnosis of brain tumors has not yet been reported.

**Case Description:** A 26-year-old man presented with visual field defects and headache, and magnetic resonance imaging demonstrated a suprasellar mass involving the optic chiasm. A biopsy and partial tumor resection were performed via an interhemispheric approach. We diagnosed the tumor as ganglioglioma (WHO grade I) involving the optic chiasm. Although this lesion was histologically benign, <sup>11</sup>C-MeAIB PET, 2-deoxy-2-[<sup>18</sup>F] fluoro-D-glucose (<sup>18</sup>F-FDG) PET and proton magnetic resonance spectroscopy indicated malignant features.

**Conclusion:** The discrepancy between radiological and histological findings implies that this new amino acid tracer PET may have a limitation in the diagnosis of gangliogliomas. Although further study is necessary, gangliogliomas should be included in the differential diagnosis of suprasellar tumors, even if PET findings show malignant features.



Access this article online

Key Words: Ganglioglioma, MeAIB PET, optic chiasm

## **INTRODUCTION**

Gangliogliomas, which are composed of both neuronal and glial components, are rare and account for only 0.3–1.3% of all brain tumors.<sup>[11]</sup> Gangliogliomas usually occur in the temporal lobe but can arise anywhere in the central nerve system, including the brain stem and spinal cord. However, gangliogliomas involving the optic nerve, chiasm, or tract are extremely rare, and it is difficult to diagnose these lesions radiologically.<sup>[6,11,13]</sup> To date, gangliogliomas of the optic chiasm, which are evaluated by positron emission tomography (PET) or proton magnetic resonance spectroscopy (MRS), have not been reported.  $\alpha$ -[N-methyl-<sup>11</sup>C]-methylaminoisobutyric acid (<sup>11</sup>C-MeAIB) is a new artificial amino acid PET tracer, which is

For reprints contact: reprints@medknow.com

How to cite this article: Sugita Y, Sawada M, Munemitsu T, Higashi T, Hojo M. Discrepancy between radiological and histological findings in ganglioglioma of the optic chasm: Case report. Surg Neurol Int 2017;8:146.

http://surgicalneurologyint.com/Discrepancy-between-radiological-and-histological-findings-in-ganglioglioma-of-the-optic-chasm:-Case-report/

This is an open access article distributed under the terms of the Creative Commons Attribution-NonCommercial-ShareAlike 3.0 License, which allows others to remix, tweak, and build upon the work non-commercially, as long as the author is credited and the new creations are licensed under the identical terms.

#### Surgical Neurology International 2017, 8:146

metabolically more stable *in vivo* and may be more specific for tumors than <sup>11</sup>C-methionine (<sup>11</sup>C-MET). However, the utility of <sup>11</sup>C-MeAIB PET in the diagnosis of brain tumors has not yet been reported. Here, we report the first case of ganglioglioma of the optic chiasm, which was evaluated by <sup>11</sup>C-MeAIB PET, 2-deoxy-2-[<sup>18</sup>F] fluoro-D-glucose (<sup>18</sup>F-FDG) PET and MRS. We also show discrepancies between radiological and histological findings in this lesion.

## **CASE DESCRIPTION**

A 26-year-old man presented with a 1-month history of progressive visual field defects and headache. Neuro-ophthalmological examination revealed temporal hemianopsia and bilateral papilledema. As part of the diagnostic work-up at our institution, computed tomography (CT), magnetic resonance imaging (MRI), MRS (Ingenia 3.0T, Philips Medical System, Amsterdam, Nederland), and PET (GE Advance, GE Healthcare, Waukesha WI, USA) were performed. CT revealed a mixed-dense suprasellar mass lesion without signs of calcification, as well as hydrocephalus caused by obstruction of the foramina of Monro. MRI demonstrated a suprasellar mass involving the optic chiasm, which had cystic components. The lesion was hypointense on T1-weighted images (WI), hyperintense on T2-WI, and showed marked enhancement after the administration of contrast material [Figure 1].

<sup>11</sup>C-MeAIB PET revealed remarkably high uptake of MeAIB ]standardized uptake value (SUV) max = 9.8] consistent with enhanced lesion on MRI, and lesion to gray matter ratio (LGR) was 56.9 [Figure 2]. <sup>18</sup>F-FDG PEt also showed high uptake of FDG (SUVmax = 9.97and LGR = 1.6) [Figure 2]. MRS demonstrated peak-height that choline/creatine (Cho/Cr) and Cho/Cr peak-area values were 2.85 and 2.33, respectively (TR/TE = 2000/32) [Figure 3]. Cho/N-acetylaspartate (NAA) peak-height and Cho/NAA peak-area values were 1.32 and 0.93, respectively. <sup>11</sup>C-MeAIB PET, <sup>18</sup>F-FDG PET, and MRS data suggested a malignant behavior.

A biopsy and partial tumor resection were performed via an interhemispheric approach. The intraoperative findings were that the tumor originated from the optic chiasm without a clear plane of dissection. Therefore, total resection was abandoned to avoid damage to the optic nerve. Histopathological evaluation of the tumor revealed that the tumor comprised both neoplastic glial and ganglion cells. Immunohistochemical staining demonstrated that dysmorphic ganglion cells were positive for synaptophysin, and pleomorphic glial cells were positive for glial fibrillary acid protein (GFAP). No high-grade neoplastic feature was detected, and Ki-67 immunoreactivity was less than 3%. We diagnosed the tumor as ganglioglioma (WHO grade I) involving the

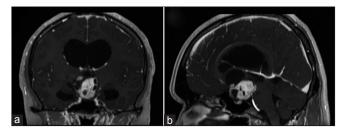

Figure I: Contrast-enhancedTI-weighted MR images, coronal (a) and sagittal (b) views, show a suprasellar mass lesion with cystic components

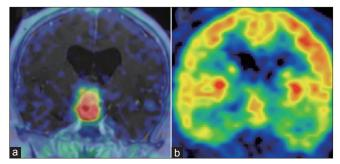

Figure 2: Both <sup>11</sup>C-MeAIB PET (a) and <sup>18</sup>F-FDG PET (b) show high accumulation in the suprasellar lesion

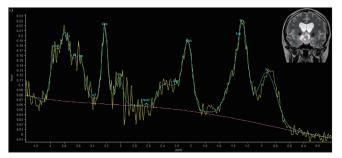

Figure 3: MRS demonstrates elevated Cho peak in the tumor (TR/TE = 2000/32)

optic chiasm. Although <sup>11</sup>C-MeAIB PET, <sup>18</sup>F-FDG PET, and MRS indicated malignant features, the lesion was histologically benign. Because ventricular dilatation did not improve, a ventriculoperitoneal shunt was performed. Postoperative course was uneventful. Although the role of postoperative radiotherapy is controversial, most cases of optic gangliogliomas reported in the literature have received adjuvant radiation when only biopsy or subtotal resection could be performed.<sup>[11,13]</sup> We performed fractionated stereotactic radiotherapy (54 Gy in 30 fractions).

#### DISCUSSION

Gangliogliomas of the optic chiasm are extremely rare and radiologically difficult to distinguish from other suprasellar tumors.<sup>[6,11,13,14]</sup> <sup>18</sup>F-FDG PET has been used for glioma grading and the differentiation of recurrent lesions from radiation necrosis.<sup>[12]</sup> However,

#### Surgical Neurology International 2017, 8:146

to date, <sup>18</sup>F-FDG PET features of gangliogliomas of the optic chiasm have not been reported, while cerebral gangliogliomas scanned with <sup>18</sup>F-FDG PET usually show hypometabolism. In 8 of 9 cerebral low-grade gangliogliomas, <sup>18</sup>F-FDG PET showed hypometabolism, and the other showed isometabolism.<sup>[4]</sup> In 10 cerebral low-grade gangliogliomas scanned with <sup>18</sup>F-FDG PET, 8 cases showed hypometabolism, and one case showed isometabolism.<sup>[3]</sup> However, one case demonstrated hypermetabolic activity.<sup>[3]</sup> In 11 cerebral low-grade gangliogliomas, only one patient showed a moderately hypermetabolic lesion.<sup>[10]</sup> Löbel et al. have reported a case of cerebellar low-grade ganglioglioma which showed striking hypermetabolism on <sup>18</sup>F-FDG PET.<sup>[7]</sup> Mayer et al. have also reported a case of low-grade cerebral ganglioglioma, which showed hypermetabolism on <sup>18</sup>F-FDG PET.<sup>[8]</sup> In the present case, <sup>18</sup>F-FDG PET showed a markedly hypermetabolic suprasellar lesion, while the histopathological examination revealed a low-grade ganglioglioma (WHO grade I). Hypermetabolism shown by <sup>18</sup>F-FDG PET may reflect the larger neuronal cell population of gangliogliomas.

It is well known that 11C-MET PET is more sensitive for brain tumors than <sup>18</sup>F-FDG-PET. Im et al. have reported a case of cerebral ganglioglioma, which showed hypometabolism on <sup>11</sup>C-MET PET.<sup>[3]</sup> Conversely, Phi et al. have reported that 3 of 6 cases of low-grade cerebral gangliogliomas showed markedly hypermetabolic lesions.<sup>[10]</sup> The mean LGR of <sup>11</sup>C-MET uptake was 2.114  $\pm$  0.723. In contrast, <sup>11</sup>C-MeAIB is a new artificial amino acid PET tracer, which is metabolically more stable in vivo than <sup>11</sup>C-MET.<sup>[9,15]</sup> It has been shown that <sup>11</sup>C-MeAIB is a useful tracer for measurement of amino acid uptake in the diagnosis of lung malignancies, malignant lymphomas, and head and neck cancers.<sup>[9,15]</sup> However, the utility of <sup>11</sup>C-MeAIB PET in the diagnosis of brain tumors has not yet been reported. To our knowledge, the present report shows the first case of brain tumor, which was examined by <sup>11</sup>C-MeAIB PET. In the present case, <sup>11</sup>C-MeAIB PET showed high accumulation in the lesion, although it was a low-grade ganglioglioma (WHO grade I). The LGR of <sup>11</sup>C-MeAIB uptake was extremely high (39.01). These findings suggest that <sup>11</sup>C-MeAIB PET may reflect metabolic features other than proliferative activities of gangliogliomas. This discrepancy between radiological and histological findings implies that this new amino acid tracer PET may have a limitation in the diagnosis of gangliogliomas.

MRS provides useful information on tumor metabolism and has been proposed as a method for tumor grading.<sup>[1,2]</sup> However, to date, MRS findings of gangliogliomas of the optic chiasm have not been reported, whereas several cases of cerebral gangliogliomas evaluated by MRS have been reported. Im *et al.* have reported 9 cerebral or cerebellar low-grade gangliogliomas evaluated by MRS, which showed increased Cho/NAA ratios.<sup>[3]</sup> Löbel *et al.* have also reported a case of cerebellar low-grade gangliogliomas showing increased Cho/NAA ratio within the tumor.<sup>[7]</sup> Kumabe *et al.* have reported 2 cases of cerebral low-grade gangliogliomas evaluated by MRS, which showed increased Cho values.<sup>[5]</sup> These findings are suggestive of high-grade tumors, although all cases were histologically benign. In the present case, Cho/NAA ratio was increased, while it was a low-grade ganglioglioma (WHO grade I). This discrepancy is consistent with previous findings reported in cerebral low-grade gangliogliomas. This increased Cho/ NAA ratio may indicate high glial and myelin content of gangliogliomas.

## CONCLUSIONS

We have shown the first case of ganglioglioma of the optic chiasm, which was evaluated by <sup>11</sup>C-MeAIB PET, <sup>18</sup>F-FDG PET, and MRS. Although this lesion was histologically benign, <sup>11</sup>C-MeAIB PET, <sup>18</sup>F-FDG PET, and MRS indicated malignant features. Since this report shows only one case, further study is necessary to confirm the advantages and limitations of these diagnostic modalities. Gangliogliomas should be included in the differential diagnosis of suprasellar tumors, even if PET and MRS findings show malignant features.

## Acknowledgements

We thank Shigeru Tanaka, Miki Ito, Yusuke Chaya, and Takuma Hayashi for technical help.

## Disclosure

The authors report no conflict of interest concerning the materials or methods used in this study or the findings specified in this paper.

#### **Financial support and sponsorship** Nil.

#### **Conflicts of interest**

There are no conflicts of interest.

## **REFERENCES**

- Fink JR, Carr RB, Matsusue E, Iyer RS, Rockhill JK, Haynor DR, et al. Comparison of 3 Tesla proton MR spectroscopy, MR perfusion and MR diffusion for distinguishing glioma recurrence from posttreatment effects. J Magn Reson Imaging 2012;35:56-63.
- Hwang JH, Egnaczyk GF, Ballard E, Dunn RS, Holland SK, Ball WS, Jr. Proton MR spectroscopic characteristics of pediatric pilocytic astrocytomas. AJNR Am J Neuroradiol 1998;19:535-40.
- Im SH, Chung CK, Cho BK, Wang KC, Yu IK, Song IC, et al. Intracranial ganglioglioma: Preoperative characteristics and oncologic outcome after surgery. J Neuro-oncol 2002;59:173-83.
- Kincaid PK, El-Saden SM, Park SH, Goy BW. Cerebral gangliogliomas: Preoperative grading using FDG-PET and 201TI-SPECT. AJNR Am J Neuroradiol 1998;19:801-6.
- Kumabe T, Shimizu H, Sonoda Y, Shirane R. Thallium-201 single-photon emission computed tomographic and proton magnetic resonance spectroscopic characteristics of intracranial ganglioglioma: Three technical case reports. Neurosurgery 1999;45:183-7; discussion 187.

#### Surgical Neurology International 2017, 8:146

http://www.surgicalneurologyint.com/content/8/1/146

- Liu GT, Galetta SL, Rorke LB, Bilaniuk LT, Vojta DD, Molloy PT, et al. Gangliogliomas involving the optic chiasm. Neurology 1996;46:1669-73.
- Löbel U, Ellison DW, Shulkin BL, Patay Z. Infiltrative cerebellar ganglioglioma: Conventional and advanced MRI, proton MR spectroscopic, and FDG PET findings in an 18-month-old child. Clinical Radiol 2011;66:194-201.
- Meyer PT, Spetzger U, Mueller HD, Zeggel T, Sabri O, Schreckenberger M. High F-18 FDG uptake in a low-grade supratentorial ganglioma: A positron emission tomography case report. Clin Nucl Med 2000;25:694-7.
- Nishii R, Higashi T, Kagawa S, Kishibe Y, Takahashi M, Yamauchi H, et al. Diagnostic usefulness of an amino acid tracer, α-[N-methyl-11C]-methylam inoisobutyric acid (11C-MeAIB), in the PET diagnosis of chest malignancies. Ann Nucl Med 2013;27:808-21.
- Phi JH, Paeng JC, Lee HS, Wang KC, Cho BK, Lee JY, et al. Evaluation of focal cortical dysplasia and mixed neuronal and glial tumors in pediatric epilepsy patients using I8F-FDG and IIC-methionine pet. J Nucl Med 2010;51:728-34.

- Rolston JD, Han SJ, Cotter JA, El-Sayed IH, Aghi MK. Gangliogliomas of the optic pathway. J Clin Neurosci 2014;21:2244-9.
- Saga T, Kawashima H, Araki N, Takahashi JA, Nakashima Y, Higashi T, et al. Evaluation of primary brain tumors with FLT-PET: Usefulness and limitations. Clin Nucl Med 2006;31:774-80.
- Shuangshoti S, Kirsch E, Bannan P, Fabian VA. Ganglioglioma of the optic chiasm: Case report and review of the literature. AJNR Am J Neuroradiol 2000;21:1486-9.
- Spennato P, Giordano M, Ruggiero C, Aliberti F, Buonocore MC, Nastro A, et al. Optic pathway ganglioglioma with intraventricular cyst. J Neuro-oncol 2011;102:499-508.
- Sutinen E, Jyrkkio S, Alanen K, Nagren K, Minn H. Uptake of [N-methyl-I1C] alpha-methylaminoisobutyric acid in untreated head and neck cancer studied by PET. Eur J Nucl Med Mol Imaging 2003;30:72-7.