

SURGICAL NEUROLOGY INTERNATIONAL

SNI: Spine

**OPEN ACCESS** 

For entire Editorial Board visit : http://www.surgicalneurologyint.com Nancy E. Epstein, MD Winthrop Hospital, Mineola

### Case Report

# Acute tetraplegia following laryngotracheal reconstruction surgery

## Belgin Erhan, Rahsan Kemerdere<sup>1</sup>, Osman Kizilkilic<sup>2</sup>, Berrin Gunduz<sup>3</sup>, Murat Hanci<sup>1</sup>

Department of Physical Medicine and Rehabilitation, Gaziosmanpasa Taksim Training and Research Hospital, <sup>1</sup>Department of Neurosurgery, <sup>2</sup>Department of Radiology, Subdivision of Neuroradiology, Istanbul University Cerrahpasa Medical Faculty, <sup>3</sup>Department of Physical Medicine and Rehabilitation, Istanbul Physical Medicine and Rehabilitation, Istanbul, Turkey

E-mail: Belgin Erhan - dr.belginerhan@gmail.com; \*Rahsan Kemerdere - rahsank@istanbul.edu.tr; Osman Kizilkilic - osmank@istanbul.edu.tr; Berrin Gunduz - gunduzberrin@gmail.com; Murat Hanci - murath@istanbul.edu.tr \*Corresponding author

Received: 30 October 17 Accepted: 24 November 17 Published: 16 January 18

#### Abstract

**Background:** Paraplegia following thoracic spinal surgery or abdominal operations is usually attributed to spinal cord ischemia due to interruption of the segmental spinal vascular supply. Alternatively, the etiology of spinal cord ischemia following cervical surgery is less clear.

**Case Description:** A 14-year-old male became acutely tetraplegic with a C4 sensory level and sphincteric dysfunction 12 h following surgery for tracheal stenosis due to prior intubation. Signs included loss of pain and temperature below the level of C4 with preservation of deep sensations (position and vibration) and mute plantar responses. The cervical magnetic resonance imaging revealed diffuse intramedullary cord swelling between C2-C7 and hyperintense signal changes in the anterior and posterior columns of the cord on T2-weighted images. Various etiologies for this finding included a cervical hyperextension or hyperflexion injury vs. anterior spinal artery syndrome.

**Conclusions:** Postoperative treatment of spinal cord ischemia attributed to cervical and thoracoabdominal surgery is largely ineffective in reversing major neurological deficits. Therefore, it is critical to prevent ischemia during these procedures by the avoidance of coagulopathies, anemia, hypotension, and hyperflexion/hyperextension maneuvers.

**Key Words:** Anterior spinal artery syndrome, cervical, spinal cord injury, tracheal surgery



#### **INTRODUCTION**

Cervical myelopathy and spinal cord injury may result hyperflexion/hyperextension occurring from during surgical positioning.<sup>[9]</sup> Other etiologies of spinal cord ischemia, however, include: epidural anesthesia, embolism, cardiovascular arrest, global ischemia. anemia.<sup>[3]</sup> hypovolemia/hypotension, and Cord ischemia is most frequently attributed to interruption of the segmental arterial vascular supply to the

This is an open access article distributed under the terms of the Creative Commons Attribution-NonCommercial-ShareAlike 3.0 License, which allows others to remix, tweak, and build upon the work non-commercially, as long as the author is credited and the new creations are licensed under the identical terms.

For reprints contact: reprints@medknow.com

How to cite this article: Erhan B, Kemerdere R, Kizilkilic O, Gunduz B, Hanci M. Acute tetraplegia following laryngotracheal reconstruction surgery. Surg Neurol Int 2018;9:11.

http://surgicalneurologyint.com/Acute-tetraplegia-following-laryngotracheal-reconstruction-surgery/

#### Surgical Neurology International 2018, 9:11

spinal cord following thoracic or abdominal vascular surgery.<sup>[1]</sup> Rarely, however, the ischemia is attributed to head and neck surgery as in this case, due to laryngotracheal reconstruction.

#### **CASE REPORT**

A 14-year-old male became acutely tetraplegic 12 h following treatment for tracheal stenosis. Three months earlier, after treatment for a metatarsal fracture, he sustained a respiratory arrest for 30 min; this was attributed to a massive pulmonary embolism. He was hospitalized in the intensive care unit (ICU) for the next 2 months. After discharge, he suffered from tracheal stenosis requiring tracheal resection/reconstruction. His neurological status before surgery was normal except for 4/5 motor power in his left distal lower extremity. Within 12 h of surgery, he became acutely tetraplegic with a C4 sensory level. His neurological examination revealed dissociated sensory loss with preservation of deep sensations (position and vibration). Anal tone was absent and plantar responses were mute.

#### **Diagnostic studies**

The T2-weighted cervical magnetic resonance imaging revealed a diffuse hyperintense signal, with accompanying diffuse cord swelling from C2-C7 [Figure 1]. The sagittal cervical computed tomography (CT) additionally demonstrated cervical kyphosis and stenosis [Figure 2]. Although the diagnosis of an anterior spinal artery syndrome (ASAS) was established, resulting in the administration of high-dose methylprednisolone (30 mg/kg loading dose, 5.4 mg/kg maintenance dose) for 5 days, his deficit remained unchanged.

#### DISCUSSION

The ASAS is largely attributed to vascular compromise to the spinal cord due to systemic hypotension, particularly in elderly patients.<sup>[6]</sup> The various etiologies of spinal cord compression include epidural hematoma, spinal stenosis, and spinal anatomic variants.<sup>[5]</sup> Coagulopathies, anemia, and intraoperative hypotension are the other risk factors.<sup>[4,11]</sup> The anterior spinal artery originates from the vertebral artery at the level of medulla oblongata. It receives contributions from segmental medullary vessels arising from the costocervical trunk and the extracranial vertebral arteries have rich anastomotic connections with arteries at the level of C3 and C6-C7 in the neck.<sup>[8]</sup>

The diagnosis of ASAS is generally based on clinical findings. Compromise of anterior spinal artery results in upper motor neuron signs (flaccid paralysis, areflexia), loss of pain and temperature sensation, bladder and bowel dysfunction.<sup>[10]</sup> This characteristic pattern of clinical profile was detected in our patient with tetraplegia and dissociated sensory loss.

Spinal cord infarction is usually due to occlusion of segmental vessels rather than direct involvement of anterior spinal artery. Here, a hyperextension injury, episodic hypotension, or a direct injury to branches from the vertebral arteries during tracheal reconstruction were all potential contributors to spinal cord ischemia.<sup>[10]</sup>

# Treatment and prevention options for spinal cord ischemia

Paraplegia/tetraplegia due to spinal cord ischemia with no compressive etiology is not likely to recover. However, some strategies developed to protect the spinal cord from injury occurring during thoracic spinal and/or thoracoabdominal surgery include deep hypothermia, maintaining mean arterial blood pressure on the upper limit of normal, and cerebrospinal fluid drainage.<sup>[2]</sup> Although its efficacy in prevention or treatment of spinal cord ischemia is still controversial,<sup>[7]</sup> high-dose steroid treatment was advocated postoperatively in our case.

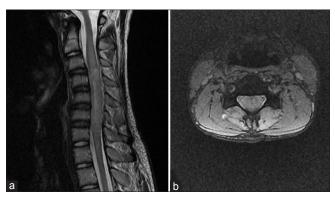

Figure 1: T2-weighted cervical magnetic resonance images. (a) Sagittal image showing long segment swelling of the cervical spinal cord and increased signal intensity. (b) Axial image demonstrating increased signal intensity of the whole cord and swelling of the cervical spinal cord

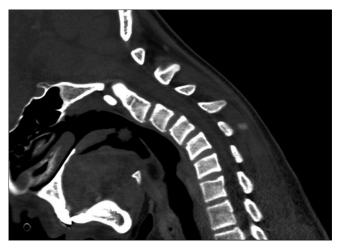

Figure 2: Sagittal reconstruction of CT image showing cervical kyphosis and narrowing of the cervical spinal canal

#### CONCLUSION

While the thoracic spinal cord is more susceptible to vascular ischemia/events following spinal or abdominal surgery, it can occur postoperatively in the cervical region as well. Because postoperative treatments are ineffective, measures to prevent spinal cord ischemia should include avoiding systemic hypotension, anemia, hyperextension/ hyperflexion during positioning, and inadvertent vascular dissection.

#### **Declaration of patient consent**

The authors certify that they have obtained all appropriate patient consent forms. In the form the patient(s) has/have given his/her/their consent for his/her/ their images and other clinical information to be reported in the journal. The patients understand that their names and initials will not be published and due efforts will be made to conceal their identity, but anonymity cannot be guaranteed.

#### **Financial support and sponsorship** Nil.

#### **Conflicts of interest**

There are no conflicts of interest.

#### REFERENCES

- Augoustides JG, Stone ME, Drenger B. Novel approaches to spinal cord protection during thoracoabdominal aortic interventions. Curr Opin Anaesthesiol 2014;27:98-105.
- Blacker DJ, Wijdicks EF, Ramakrishna G. Resolution of severe paraplegia due to aortic dissection after CSF drainage. Neurology 2003;61:142-3.
- Cheshire WP, Santos CC, Massey EW, Howard JF Jr. Spinal cord infarction: Etiology and outcome. Neurology 1996;47:321-30.
- De Tommaso O, Caporuscio A, Tagariello V. Neurological complications following central neuraxial blocks: Are there predictive factors? Eur J Anaesthesiol 2002;19:705-16.
- Drummond JC, Lee RR, Owens EL. Spinal cord ischemia occurring in association with induced hypotension for colonic surgery. Anesth Analg 2012;114:1297-300.
- Hobai IA, Bittner EA, Grecu L. Perioperative spinal cord infarction in nonaortic surgery: Report of three cases and review of the literature. J Clin Anesth 2008;20:307-12.
- Hurlbert RJ. Strategies of medical intervention in the management of acute spinal cord injury. Spine 2006;31:S16-21.
- Johnson MH, Thorisso HM, DiLuna ML. Vascular Anatomy: The Head, Neck, and Skull Base. Neurosurg Clin N Am 2009;20:239-58.
- Martínez-Lage JF, Almagro MJ, Izura V, Serrano C, Ruiz-Espejo AM, Sánchez-Del-Rincón I. Cervical spinal cord infarction after posterior fossa surgery: A case-based update. Childs Nerv Syst 2009;25: 1541-6.
- Ortega R, Suzuki S, Sekhar P, Stram JR, Rengasamy SK. Paraplegia after mastoidectomy under general anesthesia. Am J Otolaryngol 2009;30:340-2.
- Weinberg L, Harvey WR, Marshall RJ. Post-operative paraplegia following spinal cord infarction. Acta Anaesthesiol Scand 2002;46:469-72.