

SURGICAL NEUROLOGY INTERNATIONAL

SNI: Neuro-Oncology

OPEN ACCESS

For entire Editorial Board visit : http://www.surgicalneurologyint.com Ekkehard Kasper, M.D., Harvard Medical School, Boston, MA, USA

Original Article

Adaptive hypofractionated gamma knife radiosurgery in the acute management of brainstem metastases

Georges Sinclair, Hamza Benmakhlouf¹, Heather Martin², Markus Maeurer^{3,4}, Ernest Dodoo

Departments of Neurosurgery, ¹Medical Radiation Physics and Nuclear Medicine, ²Neuroradiology, Karolinska University Hospital, Solna, ³Department of Laboratory Medicine (LABMED), Therapeutic Immunology Unit (TIM), Karolinska Institutet, Stockholm, ⁴Division of Therapeutic Immunology, Department of Laboratory Medicine, Karolinska Institute, Centre for Allogeneic Stem Cell Transplantation, Karolinska University Hospital, Solna, Sweden

E-mail: *Georges Sinclair - georges.sinclair@gmail.com; Hamza Benmakhlouf - hamza.benmakhlouf@sll.se; Heather Martin - heather.martin@sll.se; Markus Maeurer - markus.maeurer@gmail.com; Ernest Dodoo - mailernest@me.com *Corresponding author

Received: 11 February 18 Accepted: 29 October 18 Published: 29 January 19

Abstract

Background: Intrinsic brainstem metastases are life-threatening neoplasms requiring rapid, effective intervention. Microsurgery is considered not feasible in most cases and systemic treatment seldom provides a successful outcome. In this context, radiation therapy remains the best option but adverse radiation effects (ARE) remain a major concern. A dose-adaptive gamma knife procedure coined as Rapid Rescue Radiosurgery (3R) offers the possibility to treat these lesions whilst reducing the risk of ARE evolvement. We report the results of 3R applied to a group of patients with brainstem metastases.

Methods: Eight patients with nine brainstem metastases, having undergone three separate, dose-adapted gamma knife radiosurgery (GKRS) procedures over 7 days, were retrospectively analyzed in terms of tumor volume reduction, local control rates, and ARE-development under the period of treatment and at least 6 months after treatment completion.

Results: Mean peripheral doses at GKRS 1, GKRS 2, and GKRS 3 were 7.4, 7.7, and 8.2 Gy (range 6–9 Gy) set at the 35–50% isodose lines. Mean tumor volume reduction between GKRS 1 and GKRS 3 was –15% and –56% at first follow-up. Four patients developed radiologic signs of ARE but remained clinically asymptomatic. One patient developed a local recurrence at 34 months. Mean survival from GKRS 1 was 13 months. Two patients were still alive at the time of paper submission (10 and 23 months from GKRS 1).

Conclusions: In this study, 3R proved effective in terms of tumor volume reduction, rescue/preservation of neurological function, and limited ARE evolvement.

Key Words: Adaptive hypofractionated radiosurgery, adverse radiation effects, brainstem metastases, gamma knife, recursive partitioning analysis



This is an open access journal, and articles are distributed under the terms of the Creative Commons Attribution-NonCommercial-ShareAlike 4.0 License, which allows others to remix, tweak, and build upon the work non-commercially, as long as appropriate credit is given and the new creations are licensed under the identical terms.

For reprints contact: reprints@medknow.com

How to cite this article: Sinclair G, Benmakhlouf H, Martin H, Maeurer M, Dodoo E. Adaptive hypofractionated gamma knife radiosurgery in the acute management of brainstem metastases. Surg Neurol Int 2019;10:14.

http://surgicalneurology int.com/Adaptive-hypofractionated-gamma-knife-radiosurgery-in-the-acute-management-of-brainstem-metastases/surgicalneurology int.com/Adaptive-hypofractionated-gamma-knife-radiosurgery-in-the-acute-management-of-brainstem-hypofractionated-gamma-knife-management-of-brain

INTRODUCTION

The brainstem is delicately structured in a network of highly functional, well-organized distinct centers with unique neuro-physiological functions crucial for survival. Although only accounting for about 5% of all intracranial metastases,^[39] intraparenchymal brainstem metastases require prompt, effective treatment to avoid severe neurological impairment and ultimately death. However, there is no general consensus for optimal management of these lesions, particularly in cases with local in field recurrences after radiation therapy. Microsurgery is often considered not suitable due to the complex anatomy and the potential for profound iatrogenic neurological deficits. With the exception of high-dose methotrexate (such as in cases of systemic lymphoma), most chemotherapy remains inefficient due to the constraints imposed by the blood-brain barrier.^[23,84] Despite substantial advances in the field of immunotherapy, the overall/long-term therapeutic effects on brain metastases remain limited for most patients with different tumor histologies.^[9] Due to the latter reasons, radiation therapy is often considered as the treatment of choice. In this context, wholebrain radiation therapy (WBRT) is often contemplated, particularly in the presence of coexisting lesions other than those located in the brainstem. Yet, the efficiency of WBRT may be limited in the face of radioresistant neoplasms such as melanoma or renal cell cancer and is intrinsically associated with the development of neurological side effects.[14,21,47,51,65] WBRT is therefore increasingly postponed if the patient has significant remaining life expectancy from a systemic perspective.

For such cases, single fraction radiosurgery has emerged as a valid treatment alternative in the management of small metastatic brainstem lesions.[6,28,35,39,50,79,86,89] However, due to the risk of adverse radiation effects (ARE), single fraction radiosurgery may not be suitable in the setting of brainstem metastases larger than 1 cm³,^[42,44,76] particularly in cases with significant perilesional edema and in the framework of previous radiotherapy to the region of interest. Several authors have described effective treatment via stereotactic hypofractionation for large brain metastases in terms of local control and a limited risk of ARE.[15,19,29,34,40,73,76,78,90] Through a previous publication, our group reported the effects of adaptive hypofractionated gamma knife radiosurgery (GKRS) in the management of a large brainstem metastasis;^[76] the systematic application of this procedure in distinct acute/subacute settings has been coined Rapid Rescue Radiosurgery (3R).^[76,78] Since the initial report, we have treated seven further patients with metastatic brainstem lesions. The objective of this retrospective analysis is to study the short- and long-term effects of such 3R treatment in the management of brainstem metastases in a total of eight patients with a focus on local tumor control, ARE development, and preservation of neurological function.

MATERIALS AND METHODS

For this study, a total of eight patients with nine intrinsic brainstem lesions were analyzed after treatment with 3R at our Gamma Knife unit (Department of Neurosurgery, Karolinska University Hospital, Stockholm) between November 2013 and October 2016. Patient characteristics are summarized in Table 1. A retrospective analysis of all medical records, treatment and follow-up imaging, and LGP (Leksell Gamma Plan) volume data was performed in all patients with institutional and ethic committee approval. This retrospective study included patients having completed 3R treatment (GKRS 1–3) with at least one follow-up MRI. The inclusion criteria for 3R treatments were as followed:

- 1. Patients who were not suitable candidates for microsurgical removal, other forms of radiotherapy, or systemic treatment targeting the intracranial lesion at hand (multidisciplinary selection)
- 2. Patients who were not suitable candidates for single fraction GKRS due to following constraints: $V_{10Gy} > 1$ cm³ (outside the tumor bed) when applying a peripheral prescription dose of 16–18 Gy with prior radiotherapeutic focal impact on the brainstem (such as WBRT) or $V_{10Gy} > 3$ cm³ when applying a peripheral prescription dose of 16–18 Gy without previous radiotherapy
- 3. Karnofsky performance status (KPS) at least 70 and Recursive partinioning analysis (RPA) of 1-2 when possible. However, exceptions were considered (KPS <70, RPA 3) in cases of compression of the fourth ventricle requiring acute salvage of neurological function and/or avoidance of imminent neurological death ("compassionate" treatment)
- 4. Presence of compression of the fourth ventricle and/or perilesional edema was not a hindrance for treatment (regardless of extension). Although absent in all cases, radiological evidence of evolving hydrocephalus was not a contraindication, particularly if cerebrospinal fluid (CSF)-diversion procedures were deemed not possible/indicated.

The 3R-treatment plan consisted of three separate GKRS sessions scheduled/delivered every 60–72 h over a period of 7 days. The Leksell Coordinate Frame G (Elekta AB, Stockholm) was mounted utilizing local anesthesia prior to each session, which included a stereotactic MRI and subsequent GKRS. No margins were added to the gross tumor volume (GTV) due to the rigid skeletal fixation of the G-frame (GTV = PTV [planning target volume]). Planning MRI was performed on a 1.5-T GE Discovery 450 MR (General Electric) with the fiducial box attached to the mounted frame. The stereotactic MRI examination

Patient	Diagnosis	Age	KPS/RPA at GKRS 1	Cortisone at GKRS 1	Tum. vol. (cm³) GKRS 1-3	Prescription dose (Gy), GKRS 1-3	10 Gy cov. (%) at GKRS 1-3	Brainstem location
1	Melanoma	54	100/2	Yes	1.4/1.0/1.1	8.0/8.0/8.5	78/79/86	Midbrain (central)
2	Breast cancer	74	80/2	Yes	2.9/2.7/2.5	8.0/8.5/9.0	82/83/94	Pons
3	Lung adenocarcinoma	71	90/2	Yes	1.8/1.6/1.5	8.0/8.5/8.5	86/92/92	Pons
4	Lung adenocarcinoma	41	90/2	Yes	9.2/9.3/7.6	6.0/6.0/7.0	43/47/64*	Pons
5	Breast cancer	51	80/2	Yes	0.3/0.2/0.2	7.0/8.0/8.0	48/77/74	Midbrain (sup colliculus)
					0.5/0.4/0.3	7.0/8.0/8.5	49/68/83	Midbrain (inferior colliculus)
6	Ovarian cancer	61	70/3	Yes	4.8/5.1/5.1	7.0/7.0/8.0	59/69/78*	Pons/Medulla oblongata
7	Lung adenocarcinoma	78	70/2	Yes	7.1/8/7.6	8.0/8.0/8.0	75/78/75	Pons
8	Breast cancer	64	90/2	Yes	5.2/5.1/5	7.5/7.5/8.5	69/70/83	Pons

 Table 1: Patient characteristics at the time of 3R treatment (GKRS 1-GKRS3). *Lower 10 Gy-coverage due to prior WBRT (patient 4) and local anatomo-topographical constraints (patient 6)

for each session included sagittal T1 spin echo sequences at a slice thickness of 4 mm as well as a 4 mm axial T2-weighted propeller sequence to assess the extent of perilesional edema. For GTV delineation, we used post-gadolinium (0.4 ml/kg of dotarem 279.3 mg/ml, range 20–35 ml) contrast-enhanced axial T1-weighted fast spin echo sequences supplemented by 3D T1-weighted FSPGR MR. All images were reviewed in detail by experienced neuroradiologists and gamma knife surgeons prior to the planning phase (LGP treatment planning system, version 10.1.1, Elekta instruments AB, Stockholm).

In this small series of eight individual patients, there were two men and six women aged 41–78 years (mean 61.8 years). The primary tumor pathology had been identified as lung adenocarcinoma in three cases, breast cancer in three cases, and malignant melanoma and ovarian cancer in the remaining two subjects, respectively [see Table 1]. Five patients had ongoing systemic treatment at the time of 3R. Two patients had undergone WBRT prior to their 3R (patients 4 and 5); all patients received cortisone treatment for their lesions. One patient was treated for two synchronous lesions in the brainstem (patient 5). The Karnofsky score for all patients at the time of GKRS 1 was 70 or higher, and seven patients were categorized as RPA class 2 [Table 1].

Prescription doses at GKRS 1 were set upon the following variables: (1) dose-volume estimates required to achieve ablation (including potential V_{10Gy} -associated responses, see "Discussion" section) whilst minimizing the risk of ARE-development, (2) regional factors such as the presence of edema and the degree of subregional functionality/sensitivity, (3) added biological dose estimates from previous focal or adjacent radiation in terms of past dose distributions to the intended target and surrounding healthy tissues (with or without previous ARE), (4) optimal assessment of overall metastatic disease in- and outside the central nervous system, (5) concurrent clinical status at the time of treatment (KPS/RPA), and (6) the identification of histology surrogate predictors of "natural" response to radiation ("radiosensitive"

vs. "radioresistant" tumors) including a concise analysis on past responses to extra- and intracranial therapies.^[1,6,8,28,31,32,36,39,43,48,51,57,67,76,78,85,59] Prescription doses at GKRS 2 and 3 were set upon the above variables and tumor volume dynamics during treatment.^[76,78] With respect to variable (1), intratumoral (ablative) dose-volume thresholds for 3R-treatment planning (at each GKRS) were set at $V_{10Gv} > 70\%$ (when possible).

In this regard, the mean dose prescribed for the respective treatment session (termed GKRS 1–3) was 7.4, 7.7, and 8.2 Gy, respectively. The lowest mean prescription dose was 6.0 Gy and the highest dose employed was 9.0 Gy. The prescription isodose varied from 35% to 50%. Technical treatment details are summarized in Table 1.

RESULTS

Mean overall survival time for the entire cohort from GKRS 1 to last follow-up MRI was 13 months (range: 1 month-38 months, see Table 2). Amongst the patients included here, six out of our total of eight survived at least 6 months after GKRS 1; in this subgroup (n = 6), long-lasting tumor control until last follow-up was achieved in five patients [Table 2]. The remaining patient (patient 1) developed a recurrence in the field of treatment at 34 month follow-up; the corresponding sequential MR- and PET-imaging post-3R demonstrated a residual component not having fully responded to treatment [Figure 1]. This is possibly due to the radioresistant nature of the underlying histology (melanoma) and insufficient 10-Gy-coverage [see Table 1]. Despite these adverse circumstances, the patient survived 38 months after GKRS 1; he died of both intra- and extracranial disease progression. Overall, two patients were still alive at the time submission of this manuscript. Of note, all other patients succumbed due to their extracranial disease. The lowest prescription dose was prescribed in patient 4 due to previous WBRT and given an underlying radiosensitive pathology (lung adenocarcinoma). In the subgroup of

Table 2: Treatment outcome in terms o	f tumor volume dynamics, development of	f ARE, KPS/RPA, and survival from GKRS 1

Patient	GKRS-induced ARE	Tumor vol. at first follow-up MRI (cm³)	KPS/RPA at first follow-up MRI'	Tumor vol. at last follow-up MRI (cm³)	Time of survival from GKRS 1
1	No	0.9	90/1	4.67**	38 mo.
2	Yes	0.4	80/2	0.484	16 mo.
3	No	1.0	60/3	1.00	2 mo.
4	Yes	3.1	100/1	5.34***	15 mo.
5	Yes	0.1	80/2	0.043	10 mo.*
		0.1		0.09	
6	Yes	2.2	80/2	0.995	8 mo.
7	-	3.4	40/3	3.39	1 mo.
8	No	3.5	100/2	0.038	23 mo.*

*Patients still alive at the time of paper submission. **Size increase compared to follow-up MRI at 1 month due to recurrence. ***Size increase compared to follow-up MRI at 1 month due to ARE.

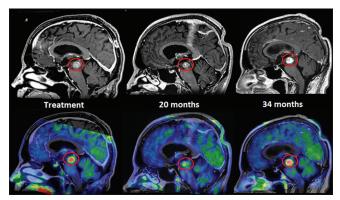

Figure 1: T1-weighted MR- (top row) and Methionine PET images (bottom row), sagittal cross-sections for patient 1. Left: at GKRS I (first fraction). Center: Follow-up at 20 months showing tumor volume reduction (MRI) and decreased methionine uptake (PET). Right: Follow-up at 34 months with evidence of tumor regrowth (MRI) and increased uptake (PET). We believe the recurrence was due to insufficient 10 Gy-volume tumor bed coverage (<80%) at GKRS I and 2. The areas interpreted as tumor have been highlighted with a thick solid red line

patients who survived less than 6 months (patients 3 and 7, n = 2), no further tumor growth or ARE was reported at the time of the first follow-up; however, effective tumor control could not be confirmed due to the short posttreatment survival time.

Posttreatment tumor volume changes over the follow-up period are illustrated for each patient in Figure 2. Figure 2a shows a significant volume reduction in five of the treated metastases up to the last follow-up. Figure 2b shows the normalized posttreatment volumes of four of the tumors that did not show the same response pattern seen in Figure 2a; in this subgroup, three of the metastases increased in volume secondary to local ARE (patients 2, 4, and 5a), whilst the remaining lesion increased in size due to local recurrence (patient 1).

Mean tumor volume reduction between GKRS 1 and GKRS 3 was -15% and -56% on the MRI at first follow-up (which was planned 4 weeks after GKRS 3, but in two patients could only be performed at 6 weeks

due to scheduling logistics); mean tumor reduction from GKRS 1 to last follow-up was -37%.

Volume reduction estimates at 1 month (compared to last follow-up) are illustrated in Figure 2. All metastases showed an initial volume reduction at first follow-up. Of these, five lesions [Figure 2a] continued to decrease in volume, whereas the remaining metastases either developed ARE or recurrence at later stages. Figure 3 shows treatment and posttreatment MR images for patient 8, illustrating profound volume reduction as late as 19 months after treatment.

ARE developed in four patients (=4 metastases): 2 metastases demonstrated ARE in the form of an increase in contrast-enhancing volume and significant perilesional edema (patients 2 and 4); one metastasis (patient 6) developed new perilesional edema without tumor volume increase. Metastasis 5a remained unchanged until last follow-up MRI at 10 months when a small volume increase with subtle/minimal perilesional edema was identified. ARE development for patients 2, 4, and 6 took place between posttreatment months 4.7 and 5.7 (average 5.4 months), with its peak at 6-10 months after GKRS 1 [Figure 4]. Patient 4 developed the largest treatment-associated edema (estimated at approximately 20 cm³) with its peak at 8 month follow-up [Figure 5]; further details regarding this case and the specifics of ARE diagnosis can be found elsewhere.^[76,78]

DISCUSSION

The management of intrinsic brainstem metastases remains a challenge despite major developments in the fields of neurosurgery and oncology. In our opinion, the ideal radiotherapeutic management of brainstem metastases requires the development of more "dynamic" protocols enabling the clinician to utilize a set of algorithms to achieve critically needed, prompt tumor reduction. As previously elaborated, the latter relies on the identification of interactive treatment variables defining clinical suitability and radiosurgical feasibility (see "Materials and methods"

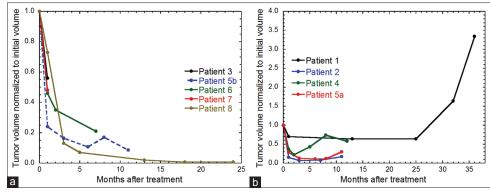

Figure 2: Posttreatment tumor volume dynamics during and after treatment. (a) Monotone/Optimal tumor volume reduction in patients 3, 5b*, 6, 7, and 8. (b) Patients 2, 4, and 5a* show volume increase due to ARE evolvement. Volume increase in patient I due to local recurrence (*same patient with two separate brainstem lesions).

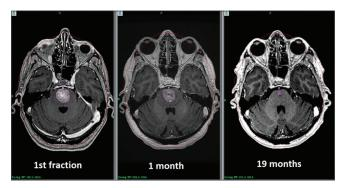

Figure 3:TI-weighted MR images (axial cross-sections) of patient 8. Left: at GKRS I (first fraction). Center: Follow-up at I month showing slight tumor volume reduction. Right: Follow-up at 19 months with evidence of significant tumor volume reduction. The areas interpreted as tumor have been highlighted with a thick solid red line

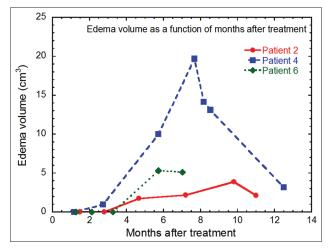

Figure 4:ARE-development in patients 2,4, and 6:post-3R (measurable) edema volume dynamics. Patient 5a developed minimal (hardly measurable) perilesional edema at last follow-up (10 months) and could not be included in the above figure

section, points l-6).^[1,6,8,28,31,32,36,39,43,48,51,57,67,76,78,85,89]. The radiobiological principles of brainstem tolerance have been described elsewhere but warrant to be reemphasized due to their significance.^[63] The entire brainstem has a cumulative

radiation tolerance of up to 54 Gy if a conventional fractionation scheme of 1.8-2.0 Gy/day is employed; furthermore, volumes of up to 10 cm³ (approximately one-third of the brainstem's total volume) may be treated with doses up to 60 Gy using the same fractionation model without major risks for radiation-induced toxicity.[18,54,57,76] Nevertheless, the risk for ARE development seems to increase significantly above a threshold value of 64 Gy; volume-dependent constraints seem less predictive beyond this point.^[57] Although conventional radiotherapy schedules seem able to provide some degree of reassurance with respect to healthy tissue tolerance, their efficiency in terms of delivery time and metastatic tumor ablation remains rather limited. On the other hand, single fraction GKRS delivered by gamma knife and other focused radiation modalities have proven effective addressing metastases; [24,28,35-37,39,42,44,48,50,67,85,86,89] however, brainstem ARE evolvement post-radiosurgery remains a concern, particularly in the face of larger lesions.^[67] Several studies in brainstem metastatic disease have shown an association of shorter survival and poorer clinical/radiographic outcome with larger tumor volumes (>1 cm³).^[28,35,36,39,42,67] Although a number of studies have reported a low rate of post-single fraction GKRS ARE development in the treatment of brainstem metastases, these results ought to be taken with extreme caution as they may be biased by analytical data describing only serious complications. Furthermore, there may be underreporting of radiation-induced side effects due to short survival times associated with primary disease evolution.^[67] Overall, the latter subject remains a matter of debate.

In our experience, the risk of ARE following single fraction GKRS of brainstem metastases is likely to remain low when V_{10Cy} (brainstem) is kept to less than 3 cm³ and is likely to increase when WBRT or any other form of radiation with local impact has been previously applied. In the latter case, we have set the threshold for post-WBRT–GKRS treatment at V_{10Cy} <1 cm³. Considering the above, single fraction GKRS may not always be feasible, particularly in

Surgical Neurology International 2019, 10:14

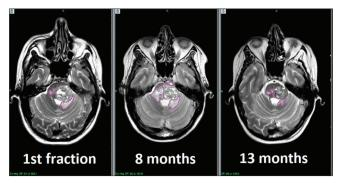

Figure 5:T2-weighted MR images (axial cross-sections) of patient 4. Left: at the first fraction (GKRS 1). Center: Follow-up at 8 months showing peak for edema. Right: Follow-up at 13 months demonstrating significant decrease of edema without corticosteroid treatment. The areas interpreted as edema have been highlighted with a thick solid red line

circumstances of underlying "risk" variables such as prior radiation (such as in cases 4 and 5), "radioresistant" histology (such as in patient 1), and the degree of regional functionality. A number of research groups have reported the benefits of hypofractionated radiotherapy in the management of extra- and intracranial malignant neoplasms. [4,7,15,16,20,21,29,32,33,40,45,48,55,56,58,60,62,63,68,73,76-78,83,87,90] Over the last few years, our group has focused on the use of adaptive hypofractionated radiosurgery on critically located metastatic lesions, including brainstem lesions.^[76-78] As a summary, the proposed 3R technique is based on a series of image-guided, dynamic GKRS interventions aiming to adapt peripheral prescription doses and subsequent intratumoral escalating dose distributions to changing tumor volumes during the week of treatment.^[76,77,78] Trying to keep dose distributions to healthy tissues to a "constant minimum" while increasing the marginal dose at each GKRS is a crucial aspect of this surgical intervention. When applied in the acute/subacute setting, this technique allows prompt tumoricidal effects whilst limiting the risk for ARE development.

As in our case series, hypofractionated schedules (including 3R) may offer a tangible solution, at least equally effective as single fraction GKRS in terms of tumor control, whilst decreasing the risk of associated ARE.[76,78,90] But how do we extrapolate the above information onto an effective radiosurgical regimen in the context of the brainstem? Although the latter question remains a topic of considerable deliberation, we believe the answer may rest in the methodical integration of specific treatment feasibility variables and their projection onto well-known linear quadratic model-based biological effective dose conversions^[15,16,19,20,32,34,62,72,73,75,76] in order to trigger specific biological processes such as reoxygenation, optimization of perfusion kinetics, DNA repair, and radiation-triggered immune responses. The latter hypothesis seems to match suggestions and findings reported by other groups^[5,10,30,41,70,76,79] and will be further discussed elsewhere.

In this study, major challenges at GKRS 1 were identified as a history of previous WBRT (seen in two patients: 4 and 5) and underlying edema in five other patients (patients 1, 4, 6, 7, and 8) which could theoretically increase the risk for ARE. Having anticipated the above, 3R treatments were strategically conceptualized by outlining crucial "ablative" isodose lines primarily on intratumoral contrast-enhancing areas (set at 10, 12, and 15 Gy) whilst keeping radiation dissipation within the 5-Gy-isodose line as constant/homogeneous as possible at each GKRS session. Although four patients developed some evidence of ARE after 3R treatment, we could not correlate the presence of edema at GKRS 1 with radiation-induced toxicity and neurological impairment as all patients remained nearly asymptomatic up to their last follow-up. Based on our experience, we believe clinicians should aim to cover at least 70% of the tumor bed with the 10-Gy isodose unless the patient has previously been treated with radiation; these thresholds should be increased (>80%) in cases of radioresistant histologies. Studies correlating the effects of high dose per fraction (>8-10 Gy) to specific antitumoral responses (improvement of oxygen and perfusion kinetics, induction of tumoral vascular damage, and enhancement of cytotoxic T-cell activity among other traits) seem to provide a rationale to this line thinking.^[5,10,60,70,75-77] However, more studies are warranted to confirm the latter.

As pointed out earlier, we intended to include patients in RPA classes 1 and 2 as best overall survival times are expected in these groups.^[25,26,28,43,51,52,88] However, with the intent of compassionate treatment to prevent severe neurological impairment, two other patients in RPA class 3 were also treated with our regimen and are included in this cohort. Due to the small number of patients included in this study, we found no correlation between RPA classes and best response or ARE frequencies. Yet, taking into consideration the available medical literature, we believe RPA classes and underlying histology should still be considered as relevant prognosticators.^[25,26,28,43,51,52,88]

Advanced age and comorbidity have also been suggested to have a negative impact in terms of focal therapy efficiency and expected clinical outcome; the studies of Debus *et al.*, relating brainstem tolerance to high-dose radiation of skull base tumors, suggested that vascular morbidity and prior skull surgery could potentially affect regional brainstem tolerance thresholds.^[12,76] Yet, despite a number of studies addressing this (some including the Charlson Comorbidity Index), the impact of comorbidity on cranial surgery and brain radiotherapy remains a topic of discussion and warrants further investigation, particularly in the context of hypofractionation^[14,17,22,49,64,74] With respect to our study, three patients (3, 6, 7) had some degree of vascular disease (mainly hypertension); longer survival was observed in patients with less comorbidity, regardless of age (patients 1, 2, 4, 5, and 8). Careful conclusions are to be drawn in this context due to limited number of patients.

hypofractionated As described in our cases, regimes (including 3R) are not free from ARE and tumor recurrence/persistence may also occur. Optimal pretreatment diagnostics and reliable interpretation of post-GKRS high-performance neuroimaging (incl. PET) remain essential^[61,66,82] to differentiate between viable tumor and ARE (e.g. necrosis) as the cause of increase in lesional size, perilesional edema, and contrast enhancement at post-radiation follow-up. This was particularly the case for patient 1 in whom MR perfusion was limited by susceptibility artifact and small lesion size, requiring CT-perfusion and 11C-metionine amino acid PET to verify recurrence and patient 4 with a more conclusive MRI and PET-verified ARE. Multiple studies demonstrate the usefulness of advanced MR techniques such as MR perfusion and diffusion for the evaluation of posterior fossa lesions.^[27,35,53,71,81] The presence of increased rCBV on MR perfusion $^{\scriptscriptstyle [3,11,13,38]}$ with high uptake on amino acid PET such as 11C-methionine^[11,13,38,59,78,80,82] as well as the cautious interpretation of local restricted diffusion^[2,46] support the diagnostic assessment of viable/evolving malignant tumor, whilst their absence provides support for ARE diagnosis. More technical details and information on the number of publications addressing these aspects can be found elsewhere.^[76,78]

Although 3R seems a promising tool in the acute management of metastatic brain lesions, its use in "single"/ non-concomitant settings may not be enough to trigger its true potential. As pointed out in our results, recurrence may be identified at a later stage, particularly in cases of rather radioresistant histologies and/or in long-term primary tumor survivors. The latter was the case for patient 1 where initial tumor reduction was followed by a period of "stable imaging" until focal relapse was identified/confirmed at 34 months after treatment completion after the treatment. Moreover, even with good local tumor control post-3R (at short and long term), issues concerning distant metastatic activity may potentially decimate all achievements made from successful focal treatment and calls for a more comprehensive immunological / oncological approach addressing the containment of the primary tumor or distant, non-CNS, metastases.

Overall, 3R treatment provides particular advantages: (1) it implements a rapid salvage plan with preservation of neurologic function and (2) generates a time window to customize further treatments targeting specific intra- and extracranial responses. In this context, immune-mediated mechanisms aiming to synergize and expand the effects of ionizing radiation on local/distant sites as well as the recognition and use of antigen-based biomarkers predicting response and survival have been of utmost interest.^[69,91] The latter will lead to further studies in the near future.

CONCLUSION

In this study, sequential GKRS treatment according to our proposed 3R regimen proved effective in the management of brainstem metastases in terms of local tumor control and limited radiation-induced toxicity/ARE. Treatment was customized based on high performance imaging, relevant clinical information, dose-volume data, and regional dose constraints. In the context of available data, the presence of perilesional edema should be taken seriously but its presence should not prevent the patient from receiving further radiation therapy in stereotactic conditions. Steroid coverage during the period of treatment and at follow-up should be customized in harmony with symptomatic evolution. Based on the available medical literature, we believe that intrinsic radiobiological factors such as tumor radiosensitivity and optimized oxygenation/perfusion kinetics might have played an essential role on treatment outcome. Further prospective studies with larger number of patients are warranted.

Abbreviations

3R (Rapid Rescue Radiosurgery), RPA (recursive partitioning analysis), ARE (adverse radiation effect), MRI (magnetic resonance imaging), GTV (gross tumor volume), PTV (planning target volume), WBRT (whole brain radiation therapy).

Acknowledgement

We would like to thank Dr. Marina Brigui (Fellowship Program, Department of Neuroradiology, Karolinska University Hospital, Stockholm, Sweden) for having gone through all relevant MRI studies and treatment plans.

Financial support and sponsorship Nil.

Conflicts of interest

There are no conflicts of interest.

REFERENCES

- Andisheh B, Edgren M, Belkic D, Mavroidis P, Brahme A, Lind BK. A comparative analysis of radiobiological models for cell surviving fractions at high doses. Technol Cancer Res Treat 2013;12:183-92.
- Asao C, Korogi Y, Kitajima M, Hirai T, Baba Y, Makino K, et al. Diffusion-weighted imaging of radiation-induced brain injury for differentiation from tumor recurrence. Am J Neuroradiol 2005;26:1455-60.
- Barajas RF, Chang JS, Sneed PK, Segal MR, McDermott MW, Cha S. Distinguishing recurrent intra-axial metastatic tumor from radiation necrosis following gamma knife radiosurgery using dynamic susceptibility-weighted contrast-enhanced perfusion MR imaging. AJNR Am J Neuroradiol 2009;30:367-72.
- Beli I, Koukourakis G, Platoni K, Tolia M, Kelekis N, Kouvaris J, et al. Hypofractionated radiotherapy in non small cell lung cancer: A review of the current literature. Rev Recent Clin Trials 2010;5:103-11.
- Bussink J, Kaanders JH, Rijken PF, Raleigh JA, and Van der Kogel AJ. Changes in blood perfusion and hypoxia after irradiation of a human squamous cell carcinoma xenograft tumor line. Radiat Res 2000;153:398-404.
- 6. Caballero JA, Sneed PK, Lamborn KR, Ma L, Denduluri S, Nakamura JL, et al. Prognostic factors for survival in patients treated with stereotactic radiosurgery for recurrent brain metastases after prior whole brain

Surgical Neurology International 2019, 10:14

radiotherapy. Int J Radiat Oncol Biol Phys 2012;83:303-9.

- Cho YH, Lee JM, Lee D, Park JH, Yoon K, Kim SO, et al. Experiences on two different stereotactic radiosurgery modalities of Gamma Knife and Cyberknife in treating brain metastases. Acta Neurochir (Wien) 2015;157:2003-9; discussion 2009.
- Clark BG, Souhami L, Pla C, Al-Amro AS, Bahary JP, Villemure JG, et al. The integral biologically effective dose to predict brain stem toxicity of hypofractionated stereotactic radiotherapy. Int J Radiat Oncol Biol Phys 1998;40:667-75.
- 9. Cohen JV, Kluger HM. Systemic immunotherapy for the treatment of brain metastases. Front Oncol 2016;6:49.
- Crokart N, Jordan BF, Baudelet C, Ansiaux R, Sonveaux P, Grégoire V, et al. Early reoxygenation in tumors after irradiation: Determining factors and consequences for radiotherapy regimens using daily multiple fractions. Int J Radiat Oncol Biol Phys 2005;63:901-10.
- D'Souza MM, Sharma R, Jaimini A, Panwar P, Saw S, Kaur P, et al. 11C-MET PET/ CT and advanced MRI in the evaluation of tumor recurrence in high-grade gliomas. Clin Nucl Med 2014;39:791-841.
- Debus J, Hug EB, Liebsch NJ, O'Farrel D, Finkelstein D, Efird J, et al. Brainstem tolerance to conformal radiotherapy of skull base tumors. Int J Radiat Oncol Biol Phys 1997;39:967-75.
- Deng SM, Zhang B, Wu YW, Zhang W, Chen YY. Detection of glioma recurrence by IIC-methionine positron emission tomography and dynamic susceptibility contrast-enhanced magnetic resonance imaging: A meta-analysis. Nucl Med Commun 2013;34:758-66.
- 14. Dye NB, Gondi V, Mehta MP. Strategies for preservation of memory function in patients with brain metastases. Chin Clin Oncol 2015;4:24.
- Eaton BR, Gebhardt B, Prabhu R, Shu HK, Curran WJ Jr, Crocker I. Hypofractionated radiosurgery for intact or resected brain metastases: Defining the optimal dose and fractionation. Radiat Oncol 2013;8:135.
- Eaton BR, LaRiviere MJ, Kim S, Prabhu RS, Patel K, Kandula S, et al. Hypofractionated radiosurgery has a better safety profile than single fraction radiosurgery for large resected brain metastases. J Neurooncol 2015;123:103-11.
- Ening G, Schmieder K, Brenke C.Adjunct perioperative factors impacting brain metastasis patient's morbidity and mortality. J Neurol Neurosci 2015;6:1-7.
- Erbagci H, Keser M, Kervancioglu S, Kizilkan N. Estimation of the brain stem volume by stereological method on magnetic resonance imaging. Surg Radiol Anat 2012;34:819-24.
- Ernst-Stecken A, Ganslandt O, Lambrecht U, Sauer R, Grabenbauer G. Phase Il trial of hypofractionated stereotactic radiotherapy for brain metastases: Results and toxicity. Radiother Oncol 2006;81:18-24.
- Fahrig A, Ganslandt O, Lambrecht U, Grabenbauer G, Kleinert G, Sauer R, et al. Hypofractionated stereotactic radiotherapy for brain metastases. Strahlenther Onkol 2007;183:625-30.
- 21. Faria SL. Role of radiotherapy in metastatic non-small cell lung cancer. Front Oncol 2014;4:229.
- Fiorica F, Stefanelli A, Fisichella R, Tirelli U, Berretta M. Comorbidity assessment and radiotherapy in elderly cancer patients. Eur Rev Med Pharmacol Sci 2012;16:1605-6.
- Fortin D, Desjardins A, Benko A, Niyonsega T, Boudrias M. Enhanced chemotherapy delivery by intraarterial infusion and blood-brain barrier disruption in malignant brain tumors: The Sherbrooke experience. Cancer 2005;103:2606-15.
- Fuentes S, Delsanti C, Metellus P, Peragut JC, Grisoli F, Regis J. Brainstem metastases: Management using gamma knife radiosurgery. Neurosurgery 2006;58:37-42.
- Gaspar L, Scott C, Rotman M, Asbell S, Phillips T, Wasserman T, et al. Recursive partitioning analysis (RPA) of prognostic factors in three Radiation Therapy Oncology Group (RTOG) brain metastases trials. Int J Radiat Oncol Biol Phys 1997;37:745-51.
- Grossman R, Ram Z. Recursive partitioning analysis (RPA) classification predicts survival in patients with brain metastases from sarcoma. World Neurosurg 2014;82:1291-4.
- Guzmán-D-Villoria JA, Fernández-García P, Ferreiro-Argüelles C. Differential diagnosis of T2 hyperintense brainstem lesions: Part 1. Focal lesions. Semin Ultrasound CT MR 2010;31:246-59.
- Hatiboglu MA, Chang EL, Suki D, Sawaya R, Wildrick DM, Weinberg JS. Outcomes and prognostic factors for patients with brainstem metastases undergoing stereotactic radiosurgery. Neurosurgery 2011;69:796-806;

discussion 806.

- Higuchi Y, Serizawa T, Nagano O, Matsuda S, Ono J, Sato M, et al. Three-staged stereotactic radiotherapy without whole brain irradiation for large metastatic brain tumors. Int J Radiat Oncol Biol Phys 2009;74:1543-8.
- Hill EJ, Roberts C, Franklin JM, Enescu M, West N, MacGregor TP, et al. Clinical trial of oral Nelfinavir before and during radiation therapy for advanced rectal cancer. Clin Cancer Res 2016;22:1922-31.
- Hoban PW, Jones LC, Clark BG. Modeling late effects in hypofractionated stereotactic radiotherapy. Int J Radiat Oncol Biol Phys 1999;43:199-210.
- 32. Inoue HK, Sato H, Seto K, Torikai K, Suzuki Y, Saitoh J, et al. Five-fraction CyberKnife radiotherapy for large brain metastases in critical areas: Impact on the surrounding brain volumes circumscribed with a single dose equivalent of 14 Gy (V14) to avoid radiation necrosis. J Radiat Res 2014;55:334-42.
- Inoue HK, Sato H, Suzuki Y, Saitoh J, Noda SE, Seto K, et al. Optimal hypofractionated conformal radiotherapy for large brain metastases in patients with high risk factors: A single-institutional prospective study. Radiat Oncol 2014;9:231.
- 34. Inoue HK, Seto KI, Nozaki A, Torikai K, Suzuki Y, Saitoh JI, et al. Three-fraction CyberKnife radiotherapy for brain metastases in critical areas: Referring to the risk evaluating radiation necrosis and the surrounding brain volumes circumscribed with a single dose equivalence of 14 Gy (V14). J Radiat Res 2013;54:727-35.
- Kased N, Huang K, Nakamura JL, Sahgal A, Larson DA, McDermott MW, et al. Gamma knife radiosurgery for brainstem metastases: The UCSF experience. J Neurooncol 2008;86:195-205.
- Kawabe T, Yamamoto M, Sato Y, Barfod BE, Urakawa Y, Kasuya H, et al. Gamma Knife surgery for patients with brainstem metastases. J Neurosurg 2012;117(Suppl):23-30.
- Kelly PJ, Lin YB, Yu AY, Ropper AE, Nguyen PL, Marcus KJ, et al. Linear accelerator-based stereotactic radiosurgery for brainstem metastases: The Dana-Farber/Brigham and Women's Cancer Center experience. J Neurooncol 2011;104:553-7.
- Kickingereder P, Dorn F, Blau T, Schmidt M, Kocher M, Galldiks N, et al. Differentiation of local tumor recurrence from radiation-induced changes after stereotactic radiosurgery for treatment of brain metastasis: Case report and review of the literature. Radiation Oncol 2013;8:52.
- Kilburn JM, Ellis TL, Lovato JF, Urbanic JJ, Bourland JD, Munley MT, et al. Local control and toxicity outcomes in brainstem metastases treated with single fraction radiosurgery: Is there a volume threshold for toxicity? J Neurooncol 2014;117:167-74.
- Kim JW, Park HR, Lee JM, Chung HT, Kim DG, Jung HW, et al. Fractionated stereotactic gamma knife radiosurgery for large brain metastases: A retrospective, single center study. PLoS One 2016;11:e0163304.
- Kissick M, Campos D, van der Kogel A, Kimple R. On the importance of prompt oxygen changes for hypofractionated radiation treatments. Phys Med Biol 2013;58:N279-85.
- Koyfman SA, Tendulkar RD, Chao ST, Vogelbaum MA, Barnett GH, Angelov L, et al. Stereotactic radiosurgery for single brainstem metastases: The Cleveland clinic experience. Int J Radiat Oncol Biol Phys 2010;78:409-14.
- Kurtz G, Zadeh G, Gingras-Hill G, Millar BA, Laperriere NJ, Bernstein M, et al. Salvage radiosurgery for brain metastases: Prognostic factors to consider in patient selection. Int J Radiat Oncol Biol Phys 2014;88:137-42.
- Lamm AF, Elaimy AL, Lamoreaux WT, Mackay AR, Fairbanks RK, Demakas JJ, et al. A review of the clinical outcomes for patients diagnosed with brainstem metastasis and treated with stereotactic radiosurgery. ISRN Surg 2013;2013:652895.
- 45. Latifi K, Oliver J, Baker R, Dilling TJ, Stevens CW, Kim J, et al. Study of 201 non-small cell lung cancer patients given stereotactic ablative radiation therapy shows local control dependence on dose calculation algorithm. Int J Radiat Oncol Biol Phys 2014;88:1108-13.
- Lee, CC, Wintermark M, Xu Z, Yen CP, Schlesinger D, Sheehan J. Application of diffusion-weighted magnetic resonance imaging to predict the intracranial metastatic tumor response to gamma knife radiosurgery. J Neurooncol 2014;118:351-61.
- Lee YW, Cho HJ, Lee WH, Sonntag WE. Whole brain radiation-induced cognitive impairment: Pathophysiological mechanisms and therapeutic targets. Biomol Ther (Seoul) 2012;20:357-70.
- Leeman JE, Clump DA, Wegner RE, Heron DE, Burton SA, Mintz AH. Prescription dose and fractionation predict improved survival after

Surgical Neurology International 2019, 10:14

stereotactic radiotherapy for brainstem metastases. Radiat Oncol 2012;7:107.

- Leone JP, Lee AV, Brufsky AM. Prognostic factors and survival of patients with brain metastasis from breast cancer who underwent craniotomy. Cancer Med 2015;4:989-94.
- Li Y, Xu D, Zhang Z, Zhang Y, Liu D, Liu X, et al. Gamma Knife surgery for brainstem metastases. J Neurosurg 2012;117(Suppl):13-6.
- Likhacheva A, Pinnix CC, Parikh NR, Allen PK, McAleer MF, Chiu MS, et al. Predictors of survival in contemporary practice after initial radiosurgery for brain metastases. Int J Radiat Oncol Biol Phys 2013;85:656-61.
- Liu SH, Murovic J, Wallach J, Cui G, Soltys SG, Gibbs IC, et al. CyberKnife radiosurgery for brainstem metastases: Management and outcomes and a review of the literature. J Clin Neurosci 2016;25:105-10.
- Lober RM, Cho YJ, Tang Y, Barnes PD, Edwards MS, Vogel H, et al. Diffusion-weighted MRI derived apparent diffusion coefficient identifies prognostically distinct subgroups of pediatric diffuse intrinsic pontine glioma. J Neurooncol 2014;117:175-82.
- Luft AR, Skalej M, Schulz JB, Welte D, Kolb R, Burk K, et al. Patterns of age-related shrinkage in cerebellum and brainstem observed in vivo using three-dimensional MRI volumetry. Cereb Corte×1999;9:712-21.
- Ma LH, Li G, Zhang HW, Wang ZY, Dang J, Zhang S, et al. Hypofractionated stereotactic radiotherapy with or without whole-brain radiotherapy for patients with newly diagnosed brain metastases from non-small cell lung cancer. J Neurosurg 2012;117(Suppl):49-56.
- 56. Mangel L, Skriba Z, Major T, Polgar C, Fodor J, Somogyi A, et al. Modelling normal tissue isoeffect distribution in conformal radiotherapy of glioblastoma provides an alternative dose escalation pattern through hypofractionation without reducing the total dose. Acta Oncol 2002;41:162-8.
- Mayo C, Yorke E, Merchant TE. Radiation associated brainstem injury. Int J Radiat Oncol Biol Phys 2010;76:S36-41.
- McTyre E, Helis CA, Farris M, Wilkins L, Sloan D, Hinson WH, et al. Emerging indications for fractionated gamma knife radiosurgery. Neurosurgery 2017;80:210-6.
- Minamimoto R, Saginoya T, Kondo C, Tomura N, Ito K, Matsuo Y, et al. Differentiation of brain tumor recurrence from post-radiotherapy necrosis with 11C-methionine PET:Visual assessment versus quantitative assessment. PLoS One 2015;10:e0132515.
- Minniti G, Scaringi C, Paolini S, Lanzetta G, Romano A, Cicone F, et al. Single-fraction versus multifraction (3×9 Gy) stereotactic radiosurgery for large (>2 cm) brain metastases: A comparative analysis of local control and risk of radiation-induced brain necrosis. Int J Radiat Oncol Biol Phys 2016;95:1142-8.
- Momose T, Nariai T, Kawabe T, Inaji M, Tanaka Y, Watanabe S, et al. Clinical benefit of IIC methionine PET imaging as a planning modality for radiosurgery of previously irradiated recurrent brain metastases. Clin Nucl Med 2014;39:939-43.
- Myrehaug S, Soliman H, Tseng CL, Ruschin M, Larson D, Sahgal A. Why hypofractionate stereotactic radiosurgery for brain metastases? CNS Oncol 2016;5:111-3.
- 63. Navarria P, Pessina F, Cozzi L, Ascolese AM, De Rose F, Fogliata A, et al. Hypo-fractionated stereotactic radiotherapy alone using volumetric modulated arc therapy for patients with single, large brain metastases unsuitable for surgical resection. Radiat Oncol 2016;11:1-10.
- 64. Nieder C, Engljahringer K, Angelo K. Impact of comorbidity on survival after palliative radiotherapy. Strahlenther Onkol 2014;190:1149-53.
- 65. Owonikoko TK, Arbiser J, Zelnak A, Shu HK, Shim H, Robin AM, *et al*. Current approaches to the treatment of metastatic brain tumours. Nat Rev Clin Oncol 2014;11:203-22.
- Patel TR, McHugh BJ, Bi WL, Minja FJ, Knisely JP, Chiang VL.A comprehensive review of MR imaging changes following radiosurgery to 500 brain metastases. AJNR Am J Neuroradiol 2011;32:1885-92.
- Peterson HE, Larson EW, Fairbanks RK, MacKay AR, Lamoreaux WT, Call JA, et al. Gamma knife treatment of brainstem metastases. Int J Mol Sci 2014;15:9748-61.
- Prasanna A, Ahmed MM, Mohiuddin M, Coleman CN. Exploiting sensitization windows of opportunity in hyper and hypo-fractionated radiation therapy. J Thorac Dis 2014;6:287-302.
- Rao M, Zhenjiang L, Meng Q, Sinclair G, Dodoo E, Maeurer M ed., A Practical Guide for Cancer Immunotherapy: Mutant epitopes in cancer. Springer International Publishing AG, 2018; p. 41-68.
- 70. Rao SS, Thompson C, Cheng J, Haimovitz-Friedman A, Powell SN, Fuks Z,

et al.Axitinib sensitization of high single dose radiotherapy. Radiother Oncol 2014;111:88-93.

- Rossi A, Gandolfo C, Morana G, Severino M, Garrè ML, Cama A. New MR sequences (diffusion, perfusion, spectroscopy) in brain tumours. Pediatr Radiol 2010;40:999-1009.
- Santiago A, Barczyk S, Jelen U, Engenhart-Cabillic R, Wittig A. Challenges in radiobiological modeling: Can we decide between LQ and LQ-L models based on reviewed clinical NSCLC treatment outcome data? Radiat Oncol 2016;11:67.
- Schlienger M, Nataf F, Huguet F, Pene F, Foulquier JN, Orthuon A, et al. [Hypofractionated stereotactic radiotherapy for brain metastases]. Cancer Radiother 2010;14:119-27.
- 74. Seve P, Sawyer M, Hanson J, Broussolle C, Dumontet C, Mackey JR. The influence of comorbidities, age, and performance status on the prognosis and treatment of patients with metastatic carcinomas of unknown primary site. Cancer 2006;106:2058-66.
- Shibamoto Y, Miyakawa A, Otsuka S, Iwata H. Radiobiology of hypofractionated stereotactic radiotherapy: What are the optimal fractionation schedules? J Radiat Res 2016;57(Suppl 1):i76-82.
- Sinclair G, Bartek J Jr, Martin H, Barsoum P, Dodoo E.Adaptive hypofractionated gamma knife radiosurgery for a large brainstem metastasis. Surg Neurol Int 2016;7:S130-8.
- Sinclair G, Benmakhlouf H, Brigui M, Maeurer M, Dodoo E. The concept of rapid rescue radiosurgery in the acute management of critically located brain metastases: A retrospective short-term outcome analysis. Surg Neurol Int 2018;9:218.
- Sinclair G, Martin H, Fagerlund M, Samadi A, Benmakhlouf H, Doodo E. Adaptive hypofractionated gamma knife radiosurgery in the acute management of large thymic carcinoma brain metastases. Surg Neurol Int 2017;8:95.
- Soliman H, Das S, Larson DA, Sahgal A. Stereotactic radiosurgery (SRS) in the modern management of patients with brain metastases. Oncotarget 2016;7:12318-30.
- Terakawa Y, Tsuyuguchi N, Iwai Y, Yamanaka K, Higashiyama S, Takami T, et al. Diagnostic accuracy of IIC-methionine PET for differentiation of recurrent brain tumors from radiation necrosis after radiotherapy. J Nucl Med 2008;49:694-9.
- Trifiletti DM, Lee CC, Winardi W, Patel N, Yen CP, Larner JM, et al. Brainstem metastases treated with stereotactic radiosurgery: Safety, efficacy, and dose response. J Neurooncol 2015;125:385-92.
- Tsuyuguchi N, Sunada I, Iwai Y, Yamanaka K, Tanaka K, Takami T, et al. Methionine positron emission tomography of recurrent metastatic brain tumor and radiation necrosis after stereotactic radiosurgery: Is a differential diagnosis possible? J Neurosurg 2003;98:1056-64.
- Vetlova ER, Golanov AV, Gorlachev GE, Dalechina AV, Pronin IN, Dolgushin MB, et al. [Stereotactic radiotherapy for cerebral metastases using CyberKnife]. Zh Vopr Neirokhir Im N N Burdenko 2012;76:37-45; discussion 45.
- Weidle UH, Niewöhner J, Tiefenthaler G. The blood-brain barrier challenge for the treatment of brain cancer, secondary brain metastases, and neurological diseases. Cancer Genomics Proteomics 2015;12:167-77.
- Xue J, Goldman HW, Grimm J, LaCouture T, Chen Y, Hughes L, et al. Dose-volume effects on brainstem dose tolerance in radiosurgery. J Neurosurg 2012;117(Suppl):189-96.
- Yen CP, Sheehan J, Patterson G, Steiner L. Gamma Knife surgery for metastatic brainstem tumors. J Neurosurg 2006;105:213-9.
- Yomo S, Hayashi M.A minimally invasive treatment option for large metastatic brain tumors: Long-term results of two-session Gamma Knife stereotactic radiosurgery. Radiat Oncol 2014;9:132.
- Yomo S, Hayashi M. The efficacy and limitations of stereotactic radiosurgery as a salvage treatment after failed whole brain radiotherapy for brain metastases. J Neurooncol 2013;113:459-65.
- Yoo TVV, Park ES, Kwon DH, Kim CJ. Gamma knife radiosurgery for brainstem metastasis. J Korean Neurosurg Soc 2011;50:299-303.
- Zada G,Yu C, Pagnini PG, Khalessi AA, Zelman V, Apuzzo ML. Early decreased tumor volume following fractionated Gamma Knife Radiosurgery for metastatic melanoma and the role of "adaptive radiosurgery": Case report. Neurosurgery 2010;67:E512-3.
- Zhenjiang L, Rao M, Luo X, Sandberg E, Bartek J Jr, Schoutrop E, et al. Mesothelin-specific immune responses predict survival of patients with brain metastasis. EBioMedicine 2017;23:20-4.