www.surgicalneurologyint.com



Surgical Neurology International

Editor-in-Chief: Nancy E. Epstein, MD, NYU Winthrop Hospital, Mineola, NY, USA.

SNI: Neurovascular

SNI « Open Access

Editor Kazuhiro Hongo, MD Shinsui University, Matsomoto, Japan

Endovascular treatment of idiopathic intracranial hypertension caused by multiple venous sinus stenoses

Yudai Morisaki¹, Ichiro Nakagawa¹, Koji Omoto¹, Takeshi Wada², Kimihiko Kichikawa², Hiroyuki Nakase¹

¹Departments of Neurosurgery, ²Radiology, Nara Medical University, Nara Prefecture, Japan.

E-mail: Yudai Morisaki - dueni5714@naramed-u.ac.jp; *Ichiro Nakagawa - nakagawa@naramed-u.ac.jp; Koji Omoto - koujiplain128@gmail.com; Takeshi Wada - twneuro@m5.kcn.ne.jp; Kimihiko Kichikawa - kkichika@naramed-u.ac.jp; Hiroyuki Nakase - nakasehi@naramed-u.ac.jp



Case Report

***Corresponding author:** Ichiro Nakagawa, Department of Neurosurgery, Nara Medical University, 840 Shijo-cho, Kashihara, Nara 634-8522, Japan.

nakagawa@naramed-u.ac.jp

Received : 14 December 18 Accepted : 02 January 19 Published : 26 March 19

DOI 10.25259/SNI-94-2019

Quick Response Code:



ABSTRACT

Background: Idiopathic intracranial hypertension (IIH) shows symptoms by elevating intracranial pressure. Although sinus stenosis has been detected in many patients with IIH, the role of sinus stenosis in IIH remains obscure. Endovascular treatment for IIH due to transverse sinus stenosis has been frequently documented; however, IIH due to multiple sinus stenoses including the superior sagittal sinus (SSS) is rare. Here, we report a case of IIH due to multiple sinus stenoses treated by sinus stenting.

Case Presentation: A 47-year-old woman suffered from intractable headache with IIH presented with stenosis of the right transverse and SSS. Stent placement was carried out since intracranial hypertension and trans-stenotic cerebral venous pressure gradient (CVPG) were presented, and her intractable headache disappeared.

Conclusion: IIH can be caused by venous sinus stenoses and stent placement could be an appropriate treatment in patients who demonstrated a CVPG.

Keywords: Cerebral venous pressure gradient, idiopathic intracranial hypertension, sinus stenting, venous sinus stenosis

INTRODUCTION

Idiopathic intracranial hypertension (IIH) is a neurological failure caused by elevated intracranial pressure (ICP) in the absence of intracranial mass lesion.^[14] This pathology is supposed to occur most frequently in young obese women and presents with chronic headache and papilledema.^[7] IIH due to stenosis of multiple sinuses stenosis including the superior sagittal sinus (SSS) and transverse sinuses (TS) has rarely been reported. We herein report a patient who presented chronic intractable headache due to elevated ICP associated with multiple venous sinus stenoses. The presence of a cerebral venous pressure gradient (CVPG) can be a good indicator for stent placement, even in patients with multiple sinus stenoses.

This is an open-access article distributed under the terms of the Creative Commons Attribution-Non Commercial-Share Alike 4.0 License, which allows others to remix, tweak, and build upon the work non-commercially, as long as the author is credited and the new creations are licensed under the identical terms.

Authors	Number/ Gender	Gender	Mean	CSF opening	Mean pre-stent	Mean post-stent location	location	Complications	ΗA	PAP	VC	Γ	Follow-up
and year	mean age		BMI	pressure (cmH2O)	pressure gradient (mmHg)	pressure gradient of stent (mmHg) placeme	of stent placement						(months)
Higgins et al., 2003	12/33.1	12F	36.9	33.7	18.9	5.75	NR	none	7/12	5/8	7/12	NR	14.1
Donnet	10/41	8F, 2M	27.3	40.2	19.1	NR	TS9, bil-TS1	none	8/10	10/10	NR	NR	17
Bussiere	10/34	10F	35.9	NR	28.3	11.3	NR	none	10/10	6/6	7/8	NR	20
<i>et at.</i> , 2010 Ahmed	52/34	47F, 5M 30> in 47	30> in 47	32.9	19.1	0.6	TS48, none4	TS48, none4 2 major, 2 minor 40/43 46/46	40/43	46/46	19/19	17/17	24
<i>et al.</i> , 2011 Kunpe	18/38	12F, 6M	31.6	39.6	21.4	2.6	TS17, bil-TS1	TS17, bil-TS1 1majior, 2 minor 10/12 15/16	10/12		NR	NR	44
Randvany	- 12/-	11F, 1M	32.6	39.4	12.4	1.3	TS12	none	7/12	11/12	11/12	NR	16
<i>ei u</i> . 2013 Fields 24 21 2012	15/34	15F	39	NR	24	4	TS12, bil-TS3 1 minor	1 minor	10/15	10/15 15/15	2/3	11/14	14
et ut., 2013 Ducruet et al. 2014	30/33	25F, 5M	NR	NR	NR	NR	NR	1 minor	18/26	NR	NR	NR	22
Our case	1/47	1F	31	34	27	15	TS, SSS	none	1/1	1/1	0/1	0/1	20

CASE PRESENTATION

A 47-year-old woman visited to our institute with a history of chronic intractable headache. Ophthalmologic evaluation demonstrated bilateral papilledema. We examined magnetic resonance (MR) venography depicted stenosis in the right transverse-sigmoid sinus and SSS stenosis [Figure 1a and b]. On MR imaging, hydrocephalus was considered unlikely [Figure 1c and d]. However, cerebrospinal fluid (CSF) was revealed with the optic nerve sheath on both sides, and there was enlargement of the Meckel caves bilaterally [Figure 1e and f]. We measured the CSF pressure by lumbar puncture demonstrated intracranial hypertension at 34 cm H₂O. Since conservatively treatment could not relieve the headache, we suggested ventriculoperitoneal shunt surgery, but the patient declined surgical therapy. We, therefore, planned endovascular stent placement for venous sinus stenosis after CVPG evaluation. Our planned strategy is described herein. If there was evidence of a venous pressure gradient in crossing the stenosis, we assumed this could potentially raise the CSF pressure. If we detected the pressure gradient crossing the stenosis ≥ 8 mmHg, we planned to perform placement of a stent according to the previous report.^[11] Written informed consent form was received from the patient before the intervention.

Before endovascular treatment, the venous sinus pressure gradient was measured. The right internal carotid artery angiography revealed severe stenotic change in the right transverse-sigmoid sinus and SSS [Figure 2]. Using a 6 Fr destination guiding sheath (Terumo, Tokyo, Japan), an Excelsior SL-10 microcatheter (Stryker, Kalamazoo, Michigan, USA) was introduced to the parietal portion of the SSS, the TS, and the right internal jugular vein. The systolic venous pressure was 27 mmHg in the parietal portion of the SSS, 22 mmHg in the TS, and 8 mmHg in the right internal jugular vein. We placed sheaths in the artery and vein from a bilateral femoral approach. We placed a 6-Fr destination guide sheath in the right internal jugular vein. Percutaneous transluminal balloon angioplasty was carried out using a 4 mm × 40 mm Jackal (St Jude, Minnesota, USA) in the SSS. It was also performed using a 6 mm \times 40 mm Jackal in the right TS. However, none of the venous pressure gradients improved, so we decided to place an 8 mm × 21 mm WALLSTENT (Boston Scientific, Marlborough, MA) stent in the right TSS at first. The venous pressure gradients indicated over 8 mmHg between distal and proximal of SSS stenosis after stenting in the right TS; however, we decided to place 8 mm \times 29 mm WALLSTENT stent in the SSS [Figure 3a-d]. The systolic venous pressure was smaller than that of pretreatment. It was 15 mmHg in the parietal portion of the SSS, 13 mmHg in the TS, and 10 mmHg in the right internal jugular vein. No perioperative complications were observed. Her headache and papilledema were completely disappeared after the stents placement. Cerebral angiography 6 months after the procedure demonstrated good stents patency [Figure 3e-h].

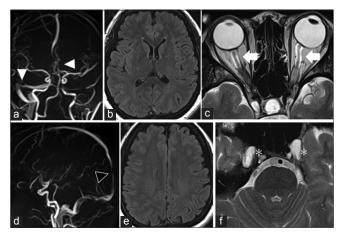

Figure 1: Magnetic resonance venography showed stenosis in the right transverse-sigmoid. (a) (White arrowheads) and in the superior sagittal sinus. (b) (Black arrowhead). On fluid-attenuated inversion recovery imaging, no ventricular enlargement or hydrocephalus is seen. (c and d). On T2-weighted imaging demonstrates accumulated cerebrospinal fluid in the bilateral optic nerve sheaths (white arrow). (e) And expansion of bilateral Meckel caves bilaterally (asterisk) (f).

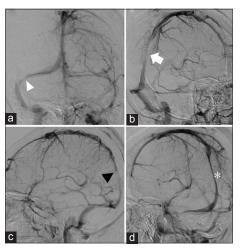

Figure 2: The left internal carotid artery angiography reveals severe stenosis in the right transverse-sigmoid sinus and superior sagittal sinus. (a) Anteroposterior view (white arrowhead). (b) Lateral view (black arrowhead). (c) Right anterior oblique view (white arrow), and. (d) Left anterior oblique view (asterisk).

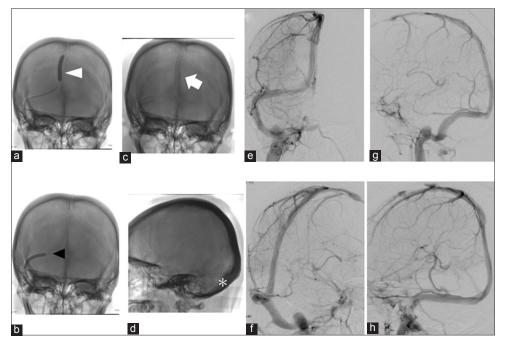

Figure 3: Percutaneous transluminal angioplasty was performed using a 4 mm \times 40 mm Jackal in the superior sagittal sinus (SSS) (white arrowhead). (a) And transverse sinus (TS) (black arrowhead) (b). Stenting is performed in the SSS and right TS portion because each venous pressure gradient had not improved. (c) (White arrow). (d) (Asterisk). The right ICAG demonstrates satisfactory stent patency 3 months after the treatment. (e) Anteroposterior view. (f) Right anterior oblique view. (g) Lateral view; and. (h) Left anterior oblique view.

DISCUSSION

IIH often happens in young, obesity women who are between 20 and 50-year-old.^[2] These patients often complain about severe headache. We often experience hardships for these patients to treat and then often operate multiple CSF shunting but do not

get satisfactory pain control. The relationship between venous sinus stenosis and headache, especially associated with IIH, and the effect of venous sinus stenting for IIH have been established in several reports and meta-analyses.^[5,11] Clinicians who perform endovascular procedures often use the presence of a CVPG to decide which patients could improve headache by placing

endovascular stent of the stenosis venous sinus.^[1] Venous sinus stenosis might cause primary venous hypertension because the resultant elevated hydrostatic pressure disturbs CSF absorption in the arachnoid villi. However, other reports speculated that venous sinus stenosis might be the result rather than the cause of IIH.^[11] Precise mechanism of IIH is still unsolved.

TSS stenosis is found on MRV in most patients with IIH, with a specificity of 93% and a sensitivity of 93%.^[1] The stenosis can be a smooth, tapered narrowing due to extrinsic compression or a discrete intraluminal filling defect causing intrinsic obstruction or a combination of both. However, our patient presented with multiple sinus stenosis, including SSS stenosis. It is speculated that previous asymptomatic SSS thrombosis could be associated with SSS stenosis, and a continuous increase in CVPG would lead to IIH in the present case.

We found eight clinical reports in which intravascular therapy was used for venous sinus stenosis with CVPG [Table 1].^[3,4,6-10,12] The patients who had a CVPG frequently had improvement in headache and papilledema after endovascular stenting. These results suggested, as previous reports had demonstrated, that the disappearance of the gradient with placing stent was effective to improve patients' symptoms. Furthermore, in all patients, transarterial angiography confirmed improved patency of an enhanced flow through the treated sinus. We detected SSS and the right TS had a CVPG at both stenotic sites, so we decided to perform endovascular therapy. CVPG at both sites was improved by stenting. Her symptoms were improved and her subsequent course has been uneventful.

Following MRI and MRV are important for an evaluation of instent restenosis after sinus stent placement because advent of instent restenosis has been recognized by some reports.^[7] In a recent report, Smith *et al.* found an incidence of 35.7% of stent-adjacent stenosis in follow-up.^[10,13] Further study is required to evaluate an effect of anticoagulant medical therapy avoiding instent restenosis after sinus stenting.

CONCLUSION

Endovascular treatment of sinus stenoses is an attractive attention over the past 10 years. We should consider stent placement to treat in patients not responding to anticoagulant therapy or CSF shunting.

Compliance with ethical standards

The procedures performed were in accordance with the ethical standards of the Institutional Ethics Committee and with the 1975 Helsinki declaration and its later amendments.

Declaration of patient consent

The authors certify that they have obtained all appropriate patient consent forms. In the form the patient(s) has/have given

his/her/their consent for his/her/their images and other clinical information to be reported in the journal. The patients understand that their names and initials will not be published and due efforts will be made to conceal their identity, but anonymity cannot be guaranteed.

Financial support and sponsorship

Nil.

Conflicts of interest

There are no conflicts of interest.

REFERENCES

- 1. Ahmed RM, Wilkinson M, Parker GD, Thurtell MJ, Macdonald J, McCluskey PJ, *et al.* Transverse sinus stenting for idiopathic intracranial hypertension: A review of 52 patients and of model predictions. AJNR Am J Neuroradiol 2011;32:1408-14.
- 2. Albuquerque FC, Dashti SR, Hu YC, Newman CB, Teleb M, McDougall CG, *et al.* Intracranial venous sinus stenting for benign intracranial hypertension: Clinical indications, technique, and preliminary results. World Neurosurg 2011;75:648-52.
- 3. Arac A, Lee M, Steinberg GK, Marcellus M, Marks MP. Efficacy of endovascular stenting in dural venous sinus stenosis for the treatment of idiopathic intracranial hypertension. Neurosurg Focus 2009;27:E14.
- 4. Bussière M, Falero R, Nicolle D, Proulx A, Patel V, Pelz D, *et al.* Unilateral transverse sinus stenting of patients with idiopathic intracranial hypertension. AJNR Am J Neuroradiol 2010;31:645-50.
- De Simone R, Ranieri A, Bonavita V. Advancement in idiopathic intracranial hypertension pathogenesis: Focus on sinus venous stenosis. Neurol Sci 2010;31 Suppl 1:S33-9.
- 6. Donnet A, Metellus P, Levrier O, Mekkaoui C, Fuentes S, Dufour H, *et al.* Endovascular treatment of idiopathic intracranial hypertension: Clinical and radiologic outcome of 10 consecutive patients. Neurology 2008;70:641-7.
- 7. Ducruet AF, Crowley RW, McDougall CG, Albuquerque FC. Longterm patency of venous sinus stents for idiopathic intracranial hypertension. J Neurointerv Surg 2014;6:238-42.
- 8. Fields JD, Javedani PP, Falardeau J, Nesbit GM, Dogan A, Helseth EK, *et al.* Dural venous sinus angioplasty and stenting for the treatment of idiopathic intracranial hypertension. J Neurointerv Surg 2013;5:62-8.
- Higgins JN, Cousins C, Owler BK, Sarkies N, Pickard JD. Idiopathic intracranial hypertension: 12 cases treated by venous sinus stenting. J Neurol Neurosurg Psychiatry 2003;74:1662-6.
- 10. Kumpe DA, Bennett JL, Seinfeld J, Pelak VS, Chawla A, Tierney M, *et al.* Dural sinus stent placement for idiopathic intracranial hypertension. J Neurosurg 2012;116:538-48.
- Levitt MR, Hlubek RJ, Moon K, Kalani MY, Nakaji P, Smith KA, et al. Incidence and predictors of dural venous sinus pressure gradient in idiopathic intracranial hypertension and non-idiopathic intracranial hypertension headache patients: Results from 164 cerebral venograms. J Neurosurg 2017;126:347-53.
- 12. Radvany MG, Solomon D, Nijjar S, Subramanian PS, Miller NR, Rigamonti D, et al. Visual and neurological outcomes following

endovascular stenting for pseudotumor cerebri associated with transverse sinus stenosis. J Neuroophthalmol 2013;33:117-22.

- 13. Smith KA, Peterson JC, Arnold PM, Camarata PJ, Whittaker TJ, Abraham MG, *et al.* A case series of dural venous sinus stenting in idiopathic intracranial hypertension: Association of outcomes with optical coherence tomography. Int J Neurosci 2017;127:145-53.
- 14. Yamaguchi R, Sato K, Fujimaki K, Takakura K. A case of stent

placement for intracranial hypertension associated with venous sinus stenosis. J Neuroendovascular Ther 2017;11:203-8.

How to cite this article: Morisaki Y, Nakagawa I, Omoto K, Wada T, Kichikawa K, Nakase H. Endovascular treatment of idiopathic intracranial hypertension caused by multiple venous sinus stenosis. Surg Neurol Int 2019;10:47.