

Surgical Neurology International

Editor-in-Chief: Nancy E. Epstein, MD, NYU Winthrop Hospital, Mineola, NY, USA.

SNI: Spine

Editor Nancy E. Epstein, MD NYU, Winthrop Hospital, Mineola, NY, USA



Congenital absence of a lumbosacral facet joint: A case report

Nitin Maruti Adsul, Manoj Kumar, Shankar Acharya, K. L. Kalra, R. S. Chahal

Department of Ortho Spine Surgery, Sir Ganga Ram Hospital, New Delhi, Delhi.

E-mail: Nitin Maruti Adsul - no1.nitinadsul@gmail.com; Manoj Kumar - drmanojkumar25@gmail.com; Shankar Acharya - spineshankar@gmail.com, K. L. Kalra - kashkalra55@hotmail.com, R. S. Chahal - rupinder72@hotmail.com



Case Report

*Corresponding author: Nitin Maruti Adsul, Department of Ortho Spine Surgery, Sir Ganga Ram Hospital, New Delhi, India.

no1.nitinadsul@gmail.com

Received : 28 December 19 Accepted : 12 January 20 Published : 24 January 20

DOI 10.25259/SNI_606_2019

Quick Response Code:



ABSTRACT

Background: Congenital absence of the lumbosacral facet joint is extremely rare, with only 26 cases reported in the literature. Here, we present a patient with the unilateral absence of the left fifth lumbar inferior articular process and reviewed the relevant literature.

Case Description: A 32-year-old gentleman, who had undergone right L4-5 lumbar microdiscectomy 3 months ago now presented with acute low back and left leg pain following a fall. He is now presented with acute low back and left leg pain following a fall. Plain radiographs of the L-S spine revealed an absent left L5–S1 zygapophyseal joint. The magnetic resonance imaging and computed tomography studies additionally confirmed an absent unilateral left L5 lumbar inferior articular process.

Conclusion: Patients presenting for lumbar surgery may have unilaterally absent lumbosacral zygapophyseal joints, which may impact the outcome of surgical treatment.

Keywords: Congenital absence, Facet joint, Lumbosacral

INTRODUCTION

Congenital absence of the lumbosacral facet joint, most typically involving the L5–S1 level, is extremely rare, having been reported in just 26 cases.^[2] These lesions are likely attributable to defects in the neural arches/ossification centers of the vertebra that occurs during fetal life, around the 9th week of embryonic development. Most cases are asymptomatic and can be managed conservatively.^[5] Here, we report a patient with the unilateral absence of the left fifth lumbar inferior articular process and reviewed the relevant literature.

CASE REPORT

Three months ago, a 32-year-old male had a right L4–L5 lumbar microdiscectomy. Two months ago, he sustained a fall and developed acute left lower extremity sciatica accompanied by positive left-sided 40 degree SLR, and weakness in the left extensor hallucis longus distribution (MRC 4/5). Plain X-rays documented the prior right side L4–L5 hemilaminotomy defect and the absent left L5-S1 zygapophyseal joint [Figure 1]. The MRI revealed a new left-sided L4–L5 disc prolapse. Both the MR and 3D computed tomography (CT) confirmed the absent unilateral

This is an open-access article distributed under the terms of the Creative Commons Attribution-Non Commercial-Share Alike 4.0 License, which allows others to remix, tweak, and build upon the work non-commercially, as long as the author is credited and the new creations are licensed under the identical terms. ©2020 Published by Scientific Scholar on behalf of Surgical Neurology International

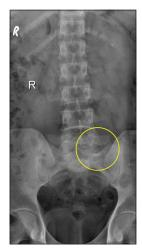

Figure 1: Anteroposterior X-ray image showing the absence of the left L5–S1 zygapophyseal joint.

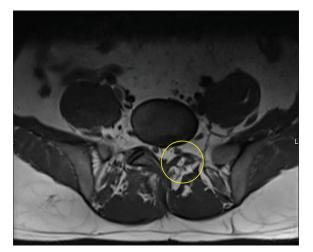

Figure 2: On axial spine MRI, the left inferior articular process of L5 is absent, with the superior articular process of the S1 markedly hypoplastic.

left L5 inferior articular process [Figures 2-4]. After an unsuccessful L4–L5 transforaminal epidural injection, the patient successfully underwent an endoscopic left-sided L4–L5 transforaminal discectomy.

DISCUSSION

Congenital absence of the lumbar facet joint is extremely rare; typically, 80% involve the L5–S1 level.^[2] There are just 26 cases reported in the literature, and two patients had bilateral absence of facets [Table 1].^[2] These lesions likely arise due to the failure of the ossification of three primary ossification centers in the vertebral body (e.g., most probably due to insufficient blood supply during fetal life).^[2]

CT scans along with 3D reconstruction best document these lesions. MRI may additionally confirm further pathological

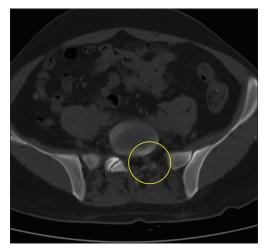

Figure 3: Axial computed tomography scan cut of the spine showing the absence of the L5–S1 facet joint on the left side.

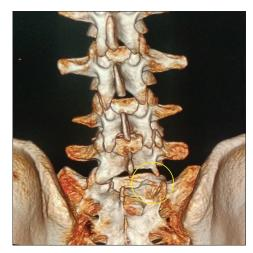

Figure 4: Computed tomography scan 3D reconstruction shows agenesis of the L5 inferior articular process on the left side.

Table 1: Demographics	
Total cases	26
Average age	34.4 years (Range 16–66 years)
Male:female	1:1.2
Left:right	1:1.5
Most common level	L5-S1
Bilateral absence of cases	2

changes, for example, nerve root anomaly (conjoined nerve root),^[1] pedicular defects, spinal bifida, spinal instability, or hypertrophic contralateral facet.^[4]

Clinical presentation

These patients are typically asymptomatic, while others may have mild low back pain easily treated with conservative measures. The cases with a neurological deficit due to spinal instability may be surgically managed, for example, with decompression and/or fusions. Due to the small number of cases reported, the treatment of these lesions remains controversial.^[3]

CONCLUSION

Following a unilateral laminotomy, recurrent contralateral symptoms may be attributed to a new contralateral disc herniation in conjunction with the congenital absence of the contralateral lumbosacral zygapophyseal joint.

Acknowledgment

We would like to thank Dr. Chand Sahai, Senior Anesthesiologist, as part of our surgical team and for correcting grammatical mistakes in manuscript.

Declaration of patient consent

Patient's consent not obtained as patient's identity is not disclosed or compromised.

Financial support and sponsorship

Nil.

Conflicts of interest

There are no conflicts of interest.

REFERENCES

- 1. Kaito T, Kato Y, Sakaura H, Yamamoto K, Hosono N. Congenital absence of a lumbar pedicle presenting with contralateral lumbar radiculopathy. J Spinal Disord Tech 2005;18:203-5.
- Maalouly J, Aouad D, Abd El Nour HG, Nehme A, Jabbour F. Isolated congenital absence of lumbosacral facet joint. Case Rep Orthop 2019;2019:1465460.
- 3. Oh YM, Eun JP. Congenital absence of a cervical spine pedicle: Report of two cases and review of the literature. J Korean Neurosurg Soc 2008;44:389-91.
- 4. Wang Z, Sakakibara T, Kasai Y. Congenital absence of the lumbar facet joint associated with bilateral spondylolysis of the fifth lumbar vertebra. Neurol Med Chir (Tokyo) 2013;53:118-21.
- Yoshioka S, Sairyo K, Sakai T, Yasui N. Congenital absence of lumbosacral articular facet joint associated with conjoined nerve root: A case report. J Orthop Traumatol 2010;11:183-7.

How to cite this article: Adsul NM, Kumar M, Acharya S, Kalra KL, Chahal RS. Congenital absence of a lumbosacral facet joint: A case report. Surg Neurol Int 2020;11:15.