





## **Surgical Neurology International**

Editor-in-Chief: Nancy E. Epstein, MD, NYU Winthrop Hospital, Mineola, NY, USA.

SNI: General Neurosurgery

Eric Nussbaum, MD

National Brain Aneurysm and Tumor Center, Twin Cities, MN, USA



Case Report

# Anterior communicating artery duplication associated with a triplication of anterior cerebral artery – A rare anatomical variation

Francisco Matos Ureña<sup>1</sup>, Jose Gregorio Matos Ureña<sup>1</sup>, Saul Almeida<sup>1</sup>, Nícollas Nunes Rabelo<sup>1</sup>, Julian Reis da Silva<sup>2</sup>, Mauricio Mandel<sup>1</sup>, Manoel Jacobsen Teixeira<sup>1</sup>, Eberval Gadelha Figueiredo<sup>1</sup>

Department of Neurosurgery, University of Sao Paulo, São Paulo, Department of Neurosurgery, Atenas University Center, Paracatu, Minas Gerais, Brazil.

E-mail: Francisco Matos Ureña - fmatosu@gmail.com; Jose Gregorio Matos Ureña - jose\_gregorio15@hotmail.com; Saul Almeida - alm.saul@gmail.com; Nícollas Nunes Rabelo - nicollasrabelo@hotmail.com; Julian Reis da Silva - julian\_reeis@hotmail.com; Mauricio Mandel - mmandel87@yahoo.com.br; Manoel Jacobsen Teixeira - nicollas.rabelo@hc.fm.usp.br; \*Eberval Gadelha Figueiredo - ebgadelha@yahoo.com



#### \*Corresponding author:

Eberval Gadelha Figueiredo, Department of Neurosurgery, University of São Paulo, Brazil - Rua Eneas Aguiar, 255, São Paulo, Brazil.

ebgadelha@yahoo.com

Received: 11 October 19 Accepted: 25 January 20 Published: 06 March 20

DOI

10.25259/SNI\_515\_2019

Quick Response Code:



#### **ABSTRACT**

**Background:** The anterior communicating artery complex may presente several anatomical variations, and many abnormalities have been reported in radiologiacal and cadaveric studies.

Case Description: The authors present a case of a 44-year-old Caucasian female, with a prior history of smoking and arterial systemic hypertension, admitted in the emergency department complaining of a sudden headache, nausea, and vomiting followed by tonic-clonic seizures. Computerized tomography (CT) and angiography (angio-CT) were carried out and showed Fisher Grade IV subarachnoid hemorrhage. Angio-CT revealed an anterior communicating artery (AComA) aneurysm. Minimally invasive craniotomy and microsurgical clipping were performed uneventfully. An unusual anatomical variation of the AComA complex characterized by duplication of the AComA associated with a triplication of anterior cerebral artery (ACA) was observed. The patient was discharged with no neurological deficits.

**Concluision:** This unique anatomical variation of the AComA-ACA complex constitute risck factors for development and rupture of aneurysms.

Keywords: Anatomy, Anterior cerebral artery, Anterior communicating artery

#### INTRODUCTION

The circle of Willis was originally described in 1664.<sup>[8]</sup> It usually shows a large number of morphologic and angiographic anomalies.<sup>[4]</sup> Since the development of new technologies and sophisticated software imaging, surgeons have been able to study and identify new anatomical variations that have not been described in cadaveric studies. The anterior communicating artery complex consists of two anterior cerebral arteries (ACAs), the anterior communicating artery (AComA), and the recurrent arteries of Heubner.<sup>[9]</sup> AComA aneurysms are common and constitute 30.3% of all cerebral aneurysms.<sup>[5]</sup> The anterior communicating artery complex may present several anatomical variations, and many abnormalities have been reported in radiological and cadaveric studies.

This is an open-access article distributed under the terms of the Creative Commons Attribution-Non Commercial-Share Alike 4.0 License, which allows others to remix, tweak, and build upon the work non-commercially, as long as the author is credited and the new creations are licensed under the identical terms.

©2020 Published by Scientific Scholar on behalf of Surgical Neurology International

Several authors have studied these anatomical variations and proposed many common anatomical variations. Understanding the anatomy of the anterior communicating artery complex and its possible variations is fundamental for the treatment of aneurysm in this topography, considering therapeutic planning decision-making process (endovascular or microsurgical clipping) and to prevent complications related to the procedure.

In this paper, we present a case with an unusual association of duplication of the AComA associated with a triplication of ACA. To the best of our knowledge, this is the second description of this kind of variation in the literature, the first that was depicted in the radiological study.

#### **CASE REPORT**

A 44-year-old Caucasian female, with a previous history of smoking and arterial systemic hypertension, was admitted to our emergency department complaining of a sudden headache, nausea, and vomiting. At her initial presentation, she was awake and aware, without any neurological deficits. Six hours after, she presented generalized tonic-clonic seizures. The patient received an attack dose of phenytoin and improved her level of consciousness after the postictal period.

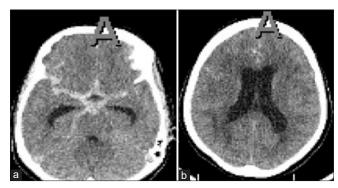

Figure 1: (a and b) Admission axial head computerized tomography scan shows circle of Willis with subarachnoid hemorrhage Fisher IV.

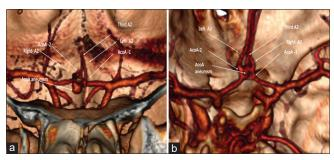

Figure 2: (a) Frontal view showing the inferior anterior orientation of an aneurysm and the trifurcation of A2 and duplication of the ACoA. (b) Posterior view angiography - computerized tomography 3D reconstruction shown in arrows: left, right, and third A2, ACoA 1 and 2, and ACoA aneurysm.

Head computerized tomography (CT) and angiography (angio-CT) were performed. Subarachnoid hemorrhage Fisher Grade IV was diagnosed [Figure 1]. Angio-CT with 3D reconstruction reveals an AComA aneurysm inferiorly and anteriorly projection with a duplication AComA and a trifurcation of the ACA [Figure 2]. It was surgically treated and microsurgical clipping [Figures 3 and 4]. Surgery was uneventful. The patient was discharged with no complications 14 days after the surgery.

#### DISCUSSION

It is well known that some anatomical variations of the A1 artery (diameter asymmetry) are associated with more risk of intracranial aneurysm development and rupture. [3,4,6,7] We sought in the literature for any association between

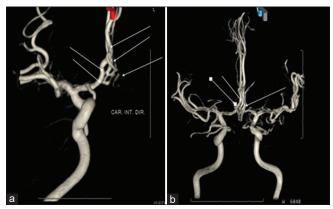

Figure 3: (a) Frontal and (b) coronal view. Postoperative 3D digital subtraction angiography illustrating the described malformation with no residual neck of the ACoA an aneurysm, after surgery, shown in arrows: left, right, and third A2, ACoA 1 and 2, and ACoA aneurysm. Narrows show the anatomy variation.

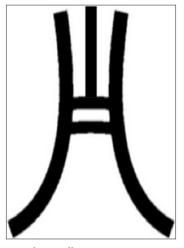

Figure 4: Schematic design illustrating artery anatomy variation of duplication of the AComA and a triplication of the anterior cerebral artery.

triple A2 artery and duplication AComA associated or not with aneurysm. Dimmick and Faulder<sup>[2]</sup> in a retrospective analysis of 300 CT angiograms described a prevalence of 18% of duplication of the AComA, whereas trifurcation ACA varied from 2% to 13%. Cui et al.[1] studied 45 formalin, preserved human brains, and performed microsurgical dissection with especial attention to the anatomical variations of anterior communicating artery complex. They found six brain specimens with trifurcation of the ACA, while double AComA was observed in 25 specimens (55.6%). In addition, they found only one case with triplication of the ACA associated with duplications of the AComA. To the best of our knowledge, he was the first author who described this type of dual anatomical variations in a cadaveric study. The current case is the first radiological description of this very rare anatomical variation.

#### **CONCLUSION**

We reported the first radiological description of a very rare duplication of the AComA associated with triplication of the ACA and a ruptured intracranial aneurysm. Anatomical variations in the ACA-AComA complex constitute risk factors for the development and rupture of aneurysms. The perfect understanding of the regional anatomy and its variants is fundamental for successful endovascular or surgical treatment of aneurysms located at this site.

### Declaration of patient consent

The authors certify that they have obtained all appropriate patient consent.

#### Financial support and sponsorship

Nil.

#### Conflicts of interest

There are no conflicts of interest.

#### REFERENCES

- Cui Y, Xu T, Chen J, Tian H, Cao H. Anatomic variations in the anterior circulation of the circle of Willis in cadaveric human brains. Int J Clin Exp Med 2015;8:15005-10.
- Dimmick SJ, Faulder KC. Normal variants of the cerebral circulation at multidetector CT angiography. Radiographics 2009;29:1027-43.
- He J, Liu H, Huang B, Chi C. Investigation of morphology and anatomic variations of circle of Willis and measurement of diameter of cerebral arteries by 3D-TOF angiography. Sheng Wu Yi Xue Gong Cheng Xue Za Zhi 2007;24:39-44.
- Krayenbuhl HA, Yasargil MG. Cerebral Angiography. 2<sup>nd</sup> ed. New York: Thieme Medical Publishers Inc.; 1982. p. 91-3.
- Sun C, Xv ZD, Yuan ZG, Wang XM, Wang LJ, Liu C. MSCT diagnosis of aneurysms associated with an unusual variant: Atypical triplication anterior cerebral artery. Surg Radiol Anat 2012;34:777-80.
- Tarulli E, Fox AJ. Potent risk factor for aneurysm formation: Termination aneurysms of the anterior communicating artery and detection of A1 vessel asymmetry by flow dilution. AJNR Am J Neuroradiol 2010;31:1186-91.
- Weir B, Macdonald LR. Aneurysms and subarachnoid hemorrhage. In: Wilkins RH, Rengachari S, editors. Neurosurgery. 2<sup>nd</sup> ed. New York: Mc Graw Hil; 1996. p. 2191-213.
- Wolpert SM. The circle of Willis. AJNR Am J Neuroradiol 1997;18:1033-4.
- Zunon-Kipré Y, Peltier J, Haïdara A, Havet E, Kakou M, Le Gars D. Microsurgical anatomy of distal medial striate artery (recurrent artery of Heubner). Surg Radiol Anat 2012;34:15-20.

How to cite this article: Ureña FM, Ureña JG, Almeida S, Rabelo NN, da Silva JR, Mandel M, et al. Anterior communicating artery duplication associated with a triplication of anterior cerebral artery - A rare anatomical variation. Surg Neurol Int 2020;11:36.