www.surgicalneurologyint.com

# Surgical Neurology International ScientificScholar<sup>®</sup> Knowledge is power Publisher of Scientific Journals

Editor-in-Chief: Nancy E. Epstein, MD, Clinical Professor of Neurological Surgery, School of Medicine, State U. of NY at Stony Brook. Editor

SNI: Spine

**Open Access** 

Nancy E. Epstein, MD Clinical Professor of Neurological Surgery, School of Medicine, State U. of NY at Stony Brook

**Original** Article

# Laminectomy versus open-door laminoplasty for cervical spondylotic myelopathy: A clinical outcome analysis

Mauro Dobran<sup>1</sup>, Fabrizio Mancini<sup>1</sup>, Riccardo Paracino<sup>1</sup>, Simona Lattanzi<sup>2</sup>, Lucia di Somma<sup>1</sup>, Davide Nasi<sup>1</sup>, Gianluca Bizzocchi<sup>1</sup>, Denis Aiudi<sup>1</sup>, Maurizio Iacoangeli<sup>1</sup>

Departments of <sup>1</sup>Neurosurgery and <sup>2</sup>Neurology, University, Via Conca, Ancona, Marche, Italy.

E-mail: \*Mauro Dobran - dobran@libero.it; Fabrizio Mancini - niccolomancini@libero.it; Riccardo Paracino - r.paracino@gmail.com; Simona Lattanzi - alfierelattanzisimona@gmail.com; Lucia di Somma - luxgmneuro@libero.it; Davide Nasi - davidenasi83@gmail.com; Gianluca Bizzocchi - gianluca.bizzocchi@outlook.com; Denis Aiudi - denis.aiudi@gmail.com; Maurizio Iacoangeli - m.dobran@univpm.it



## \*Corresponding author: Mauro Dobran, Departments of Neurosurgery, University, Via Conca 70, Ancona - 60020, Marche, Italy.

#### dobran@libero.it

Received : 03 March 2020 Accepted : 25 March 2020 Published: 18 April 2020

DOI 10.25259/SNI\_85\_2020

**Quick Response Code:** 



# ABSTRACT

Background: Cervical spondylotic myelopathy (CSM) is one of the most common diseases in the geriatric population. Decompressive laminectomy or laminoplasty is the predominant surgical procedure of choice, but there remains debate as to which procedure is optimal for managing CSM.

Methods: Here, we retrospectively analyzed 64 patients with CSM undergoing laminectomy (39 patients) versus laminoplasty (25 patients). The data were collected included respective Japanese orthopedic association (JOA) scores, Nurick grades, and Visual analog scale (VAS) values preoperatively versus 12 months postoperatively.

Results: The JOA score after 1 month improved in both groups utilizing laminectomy or laminoplasty. However, at 12 postoperative months, the JOA scores and Nurick grades showed greater improvement following laminoplasty, despite no differences in postoperative pain and complication rates.

Conclusion: Patients with cervical spondylotic myelopathy undergoing laminoplasty (25 patients) showed better 12-month postoperative outcomes (JOA scores and Nurick grades) versus those having laminectomies (39 patients).

Keywords: Cervical laminectomy, Cervical myelopathy, Cervical spondylotic myelopathy, Laminoplasty, Opendoor technique, Spinal cord decompression

# **INTRODUCTION**

Cervical spondylotic myelopathy (CSM) is the most common cause of nontraumatic spinal cord lesions in adults and geriatric patients.<sup>[6,18]</sup> Here, we compared the 12-month postoperative outcomes following open-door laminoplasty (25 patients) versus laminectomy without fusion (39 patients) for patients with multilevel CSM.

# MATERIALS AND METHODS

We retrospectively reviewed the postoperative outcomes (Japanese orthopedic association [JOA] scores, Nurick grades, and Visual analog scale [VAS] scales) for 64 patients with

This is an open-access article distributed under the terms of the Creative Commons Attribution-Non Commercial-Share Alike 4.0 License, which allows others to remix, tweak, and build upon the work non-commercially, as long as the author is credited and the new creations are licensed under the identical terms. ©2020 Published by Scientific Scholar on behalf of Surgical Neurology International

CSM from 2015 to 2018 and MR/CT-documented cord compression. Patients averaged 74.8 years of age (range 57–87 years old) [Table 1]. Those with JOA scores of <12 presenting with 6 months of rapidly progressive neurological deficits underwent three-level laminectomies (39 patients; without fusion) or open-door laminoplasty (25 patients).

#### **Clinical data**

For these patients with CSM, 39 (60.9%) underwent cervical laminectomy without fusion, and 25 (39.1%) had open-door laminoplasty. The mean age of the study cohort was 76.4 and 47 (73.4%) of the patients were male [Table 1].

#### Surgical techniques

#### **Open-door laminoplasty versus laminectomy**

Twenty-five patients underwent the classic Hirabayashi open-door laminoplasty.<sup>[8]</sup> This included a unicortical cut of the laminae along one side and bicortical cut on the other side. Once the bicortical side was elevated, the freed laminae were fixed "open" utilizing titanium miniplates and screws [Figure 1]. Alternatively, 39 multilevel laminectomies without fusion were performed (e.g. laminae removed medial to the facet joints) [Figure 2].

#### Statistics

Values are presented as mean  $\pm$  SD or median. Univariate comparisons were made through the Student's *t*-test, Wilcoxon rank-sum test, or Chi-squared test. Changes in the scores obtained at 12 months after surgery were estimated using linear regression analysis. Data analysis was performed using STATA/IC 13.1 statistical package (StataCorp LP, Texas, USA).

#### RESULTS

Twelve-month postoperative scores JOA scores and Nurick grades were significantly improved for the 25 having opendoor laminoplasty and 39 undergoing cervical laminectomy without fusion [Table 2]. Utilizing a regression analysis, however, the open-door laminoplasty group experienced significantly greater improvement [Table 3].

## Complications

Postoperative complications occurred in 10 (15.6%) patients; five wound infections three new neurological deficits, one pulmonary embolism, and one case of pneumonia. There were no significant differences in the rates of other complications in the cervical laminectomy

	Laminectomy ( <i>n</i> =39)	Laminoplasty ( <i>n</i> =25)	P value*
Age	77.6 (10.2)	74.8 (10.7)	0.314
Male sex	29 (74.4)	18 (72.0)	0.835
VAS	3 (1-4)	3 (1-4)	0.768
Nurick	2 (2-3)	3 (2-3)	0.091
JOA	11 (9-13)	10 (9-13)	0.561

Table 2: Clinical scores before and after surgery.

Before surgery	After surgery	P value*		
3 (1-4)	3 (1-4)	0.822		
3 (2-3)	2 (2-3)	0.001		
11 (9-13)	12 (10-14)	< 0.001		
	3 (1-4) 3 (2-3)	3 (1-4) 3 (1-4) 3 (2-3) 2 (2-3)		

\*Wilcoxon matched-pairs signed ranks test. JOA: Japanese orthopedic association; VAS: Visual analog scale

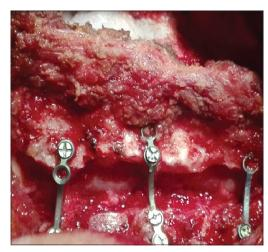

Figure 1: Open door laminoplasty technique.

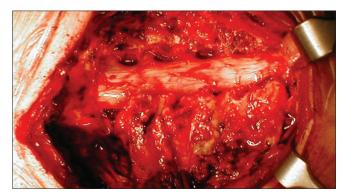

Figure 2: Laminectomy technique.

versus open-door laminoplasty groups (e.g., 18.0% versus 12%, respectively, P = 0.523).

Table 3: Linear regression r	nodel predicting the change in clinica	al score during follow	v-up.		
Dependent variable	Unadjusted		Adjusted*	Adjusted*	
	$\beta$ coefficient (95% CI)	P value	$\beta$ coefficient (95% CI)	P value	
VAS change	-0.06 (-1.22 to 1.09)	0.911	0.27 (-0.66 to 1.20)	0.559	
Nurick change	-0.71 (-1.19 to -0.22)	0.005	-0.55 (-1.04 to -0.70)	0.027	
JOA change	2.00 (0.73 to 3.27)	0.003	1.42 (0.19 to 2.66)	0.025	
JOA change	· · · · · · · · · · · · · · · · · · ·	0.003	, ,		

 $\beta$  coefficients with their 95% CIs and corresponding *P* values from linear regression models are shown with type of intervention (laminectomy versus laminoplasty) as independent variable. \*Adjusted for age, sex, and baseline clinical score values. JOA: Japanese orthopedic association; VAS: Visual analog scale

# DISCUSSION

Postoperative kyphosis and segmental instability after laminectomy are reported in from 6 to 47% of adults but in 100% of children.<sup>[1,7,9,14]</sup> To preserve vertebral stability, Hirabayashi *et al.*, in 1981, described the "opendoor" laminoplasty to treat patients with ossification of the posterior longitudinal ligament (OPLL). This provided decompression of the spinal cord while preserving the posterior elements and cervical segmental motion.<sup>[2,8,12]</sup> Alternatively, laminectomy poses a higher risk of postoperative kyphosis. In this study, we demonstrated in a small number of patients that both techniques (e.g. laminectomy or laminoplasty) resulted in patients' clinical improvement, but additionally found that those undergoing laminoplasty did better overall.<sup>[11,17]</sup>

#### Literature

The literature demonstrates different pros and cons for laminoplasty versus laminectomy. The prospective AOSpine CSM - North America study involving 757 patients with CSM showed no difference in 1-year clinical outcomes between laminectomy with fusion versus laminoplasty (JOA scores of 2.45 and 2.51, respectively).<sup>[5]</sup> Heller et al. found significantly fewer complications and better functional improvement utilizing laminoplasty to treat multilevel CSM.<sup>[6]</sup> Alternatively, Nurboja et al. reported significant improvement in axial pain in the laminectomy group when the decompression extended over more than three levels, while no differences were noted between laminectomy versus laminoplasty for one or two levels of decompression.<sup>[13,16]</sup> Lau et al. showed no differences in the overall readmission rate of 3.4% for both surgical groups, but at long-term follow-up, patients who underwent laminectomy with fusion showed higher complication rates (11.6% vs. 2.2%).<sup>[10]</sup>

The better clinical improvement seen in our series of 25 patients undergoing laminoplasty was based on the JOA score (not the Nurick grades), but there were no significant differences in the rates of pain improvement or complication.<sup>[3,4,15]</sup>

# CONCLUSION

Our 25 patients with multilevel CSM undergoing laminoplasty showed better 12-month postoperative neurological outcomes based on significant improvement in JOA scores versus the 39 patients undergoing laminectomy without fusion.

# Declaration of patient consent

Patient's consent not required as patients identity is not disclosed or compromised.

#### Financial support and sponsorship

Nil.

# **Conflicts of interest**

There are no conflicts of interest.

# REFERENCES

- Butler JC, Whitecloud TS 3<sup>rd</sup>. Postlaminectomy kyphosis. Causes and surgical management. Orthop Clin North Am 1992;23:505-11.
- Casha S, Engelbrecht HA, DuPlessis SJ, Hurlbert RJ. Suspended laminoplasty for wide posterior cervical decompression and intradural access: Results, advantages, and complications. J Neurosurg Spine 2004;1:80-6.
- Dobran M, Mancini F, Nasi D, Scerrati M. A case of deep infection after instrumentation in dorsal spinal surgery: The management with antibiotics and negative wound pressure without removal of fixation. BMJ Case Rep 2017;2017:220792.
- 4. Fehlings MG, Barry S, Kopjar B, Yoon ST, Arnold P, Massicotte EM, *et al.* Anterior versus posterior surgical approaches to treat cervical spondylotic myelopathy: Outcomes of the prospective multicenter AOSpine North America CSM study in 264 patients. Spine (Phila Pa 1976) 2013;38:2247-52.
- Fehlings MG, Santaguida C, Tetreault L, Arnold P, Barbagallo G, Defino H, *et al.* Laminectomy and fusion versus laminoplasty for the treatment of degenerative cervical myelopathy: results from the AOSpine North America and international prospective multicenter studies. Spine J 2017;17:102-8.

- Heller JG, Edwards CC 2<sup>nd</sup>, Murakami H, Rodts GE. Laminoplasty versus laminectomy and fusion for multilevel cervical myelopathy: An independent matched cohort analysis. Spine (Phila Pa 1976) 2001;26:1330-6.
- Herkowitz HN. A comparison of anterior cervical fusion, cervical laminectomy, and cervical laminoplasty for the surgical management of multiple level spondylotic radiculopathy. Spine (Phila Pa 1976) 1988;13:774-80.
- Hirabayashi K, Miyakawa J, Satomi K, Maruyama T, Wakano K. Operative results and postoperative progression of ossification among patients with ossification of cervical posterior longitudinal ligament. Spine (Phila Pa 1976) 1981;6:354-64.
- 9. Kaptain GJ, Simmons NE, Replogle RE, Pobereskin L. Incidence and outcome of kyphotic deformity following laminectomy for cervical spondylotic myelopathy. J Neurosurg 2000;93:199-204.
- Lau D, Winkler EA, Than KD, Chou D, Mummaneni PV. Laminoplasty versus laminectomy with posterior spinal fusion for multilevel cervical spondylotic myelopathy: Influence of cervical alignment on outcomes. J Neurosurg Spine 2017;27:508-17.
- Manzano GR, Casella G, Wang MY, Vanni S, Levi AD. A prospective, randomized trial comparing expansile cervical laminoplasty and cervical laminectomy and fusion for multilevel cervical myelopathy. Neurosurgery 2012;70:264-77.
- 12. Matsunaga S, Sakou T, Nakanisi K. Analysis of the cervical spine alignment following laminoplasty and laminectomy. Spinal Cord 1999;37:20-4.
- 13. Nurboja B, Kachramanoglou C, Choi D. Cervical laminectomy

vs laminoplasty: Is there a difference in outcome and postoperative pain? Neurosurgery 2012;70:965-70.

- 14. Petraglia AL, Srinivasan V, Coriddi M, Whitbeck MG, Maxwell JT, Silberstein HJ. Cervical laminoplasty as a management option for patients with cervical spondylotic myelopathy: A series of 40 patients. Neurosurgery 2010;67:272-7.
- 15. Revanappa KK, Rajshekhar V. Comparison of nurick grading system and modified Japanese orthopaedic association scoring system in evaluation of patients with cervical spondylotic myelopathy. Eur Spine J 2011;20:1545-51.
- Suda K, Abumi K, Ito M, Shono Y, Kaneda K, Fujiya M. Local kyphosis reduces surgical outcomes of expansive open-door laminoplasty for cervical spondylotic myelopathy. Spine (Phila Pa 1976) 2003;28:1258-62.
- 17. Yang L, Gu Y, Shi J, Gao R, Liu Y, Li J, *et al.* Modified plateonly open-door laminoplasty versus laminectomy and fusion for the treatment of cervical stenotic myelopathy. Orthopedics 2013;36:e79-87.
- Yoon ST, Hashimoto RE, Raich A, Shaffrey CI, Rhee JM, Riew KD. Outcomes after laminoplasty compared with laminectomy and fusion in patients with cervical myelopathy: A systematic review. Spine (Phila Pa 1976) 2013;38 22 Suppl 1:S183-94.

How to cite this article: Dobran M, Mancini F, Paracino R, Lattanzi S, di Somma L, Nasi D, *et al.* Laminectomy versus open-door laminoplasty for cervical spondylotic myelopathy: A clinical outcome analysis. Surg Neurol Int 2020;11:73.