www.surgicalneurologyint.com

Publisher of Scientific Journals

Surgical Neurology International Editor-in-Chief: Nancy E. Epstein, MD, Clinical Professor of Neurological Surgery, School of Medicine, State U. of NY at Stony Brook.

SNI: Neurovascular

Editor Kazuhiro Hongo, MD Shinshu University, Matsumoto, Japan



Case of *de novo* cerebral microbleeds in ischemic-type pediatric moyamoya disease

Kohei Inoue, Akihiko Momozaki, Takashi Furukawa, Fumitaka Yoshioka, Atsushi Ogata, Jun Masuoka, Tatsuya Abe

Department of Neurosurgery, Saga University, Saga, Japan.

E-mail: *Kohei Inoue - kohei925@hotmail.co.jp; Akihiko Momozaki - akihikomomo1020@gmail.com; Takashi Furukawa - takafuru3@yahoo.co.jp; Fumitaka Yoshioka - yoshiokf@cc.saga-u.ac.jp; Atsushi Ogata - ogataat@cc.saga-u.ac.jp; Jun Masuoka - masuoka@cc.saga-u.ac.jp; Tatsuya Abe - abet@cc.saga-u.ac.jp



Case Report

***Corresponding author:** Kohei Inoue, Department of Neurosurgery, Saga University, Saga, Japan.

kohei925@hotmail.co.jp

Received : 23 March 2021 Accepted : 19 May 2021 Published : 14 June 2021

DOI 10.25259/SNI_305_2021

Quick Response Code:



ABSTRACT

Background: Studies on pediatric patients with moyamoya disease who presented with *de novo* cerebral microbleeds (CMBs) are extremely rare.

Case Description: Herein, we report a 7-year-old boy with moyamoya disease who had *de novo* CMBs during treatment. He presented with transient left-side motor weakness and was diagnosed with moyamoya disease. He underwent revascularization surgery on the right cerebral hemisphere. Six months after the surgery, he presented with transient right-side motor weakness and MRA revealed progression of stenosis in the left middle cerebral artery. After another 3 months, three *de novo* CMBs were identified. He underwent revascularization surgery on the left side. The symptom disappeared completely after surgery and no additional *de novo* CMBs were identified 1 year after surgery.

Conclusion: This is the first report on *de novo* CMBs in pediatric patients. Although the significance of *de novo* CMBs in pediatric patients is completely unknown, attention should be paid to not only ischemic stroke but also hemorrhagic stroke. Although the short-term course is good in the current case, follow-up period is too short to assess for rebleeding and long-term follow-up is still important. Further, more cases should be collected.

Keywords: De novo cerebral microbleeds, Pediatric moyamoya disease, periventricular anastomosis

INTRODUCTION

Cerebral microbleeds (CMBs) are commonly detected on T2*-weighted imaging (T2*WI) and susceptibility-weighted imaging (SWI) in patients with moyamoya disease.^[7,9-14,16-19] Asymptomatic CMBs can be a predictor of hemorrhagic stroke in adult patients with moyamoya disease.^[14,17] In addition, *de novo* CMBs can be observed during follow-up.^[9,14,21] However, there are several unclear points about this notion. Hemorrhagic stroke is primarily attributed to long-term hemodynamic stress in dilated and fragile moyamoya blood vessels, which are commonly adult-onset.^[7,14,20] Therefore, almost all studies on microbleeds have targeted adult patients with moyamoya disease. Transient ischemic attack (TIA) or ischemic infarcts are common in pediatric patients with moyamoya disease. However, hemorrhage is not.^[1-4] Therefore, there are extremely few reports on CMBs in pediatric patients with moyamoya disease, and previous studies have not assessed for *de novo* CMBs. Herein, we report a case of *de novo* CMBs during treatment in a pediatric patient with moyamoya disease.

This is an open-access article distributed under the terms of the Creative Commons Attribution-Non Commercial-Share Alike 4.0 License, which allows others to remix, tweak, and build upon the work non-commercially, as long as the author is credited and the new creations are licensed under the identical terms. ©2021 Published by Scientific Scholar on behalf of Surgical Neurology International

CASE DESCRIPTION

A 7-year-old boy initially presented with transient left-side motor weakness and then visited the pediatric department of a local hospital. He was diagnosed with moyamoya disease based on magnetic resonance angiography (MRA) results [Figure 1a] and was then referred to the neurosurgical department of our hospital. Repeat TIA did not occur, and the patient was then followed up in the outpatient department. Right middle cerebral artery (MCA) stenosis progressed during the 1-year follow-up [Figure 1b]. Hence, the risk for TIA gradually increased. Single-photon emission computed tomography with iodine-123 iodoamphetamine (123I-IMP SPECT) revealed preserved cerebral blood flow (CBF) and a significant decrease in vascular reserve in the right hemisphere [Figure 1c and d]. The patient underwent direct and indirect revascularization surgery on the right cerebral hemisphere. The symptoms disappeared after surgery, and the patient was followed up again in the outpatient department. He presented with transient right side motor weakness 6 months after surgery. MRA revealed good angiogenesis from the external carotid system to the right cerebral hemisphere and progression of stenosis in the left MCA [Figure 2a]. 123I-IMP SPECT showed preserved CBF and a significant decrease in vascular reserve in the left hemisphere [Figure 2b and c]. T2*WI and SWI revealed the absence of CMBs in the left hemisphere [Figure 3a

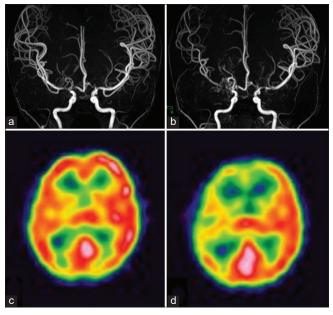

Figure 1: (a) Initial magnetic resonance angiography (MRA) showed stenosis in the terminal portion of the bilateral internal carotid artery. (b) MRA performed after 1 year revealed progression of stenosis in the right middle cerebral artery. (c and d) Single-photon emission computed tomography with iodine-123 iodoamphetamine revealed preserved cerebral blood flow and a significant decrease in vascular reserve in the right hemisphere.

and b]. However, three de novo CMBs were identified after 3 months [Figure 3c and d]. No cerebral aneurysm was detected on digital subtraction angiography of the left internal carotid and left vertebral arteries [Figure 4a and b]. The abnormal collaterals from the anterior choroidal artery form periventricular anastomosis, which continued to the MCA through the medullary artery [Figure 4a-c]. The CMBs occurred on the peripheral side of the abnormal collaterals. In addition to the exacerbation of ischemic symptoms due to left MCA stenosis, the patient was considered at risk for hemorrhagic stroke. Thus, he underwent direct and indirect revascularization surgery on the left side. The symptom disappeared completely after surgery, and magnetic resonance imaging showed good angiogenesis from the external carotid system to the left cerebral hemisphere [Figure 5a]. No additional de novo CMBs were identified 1 year after surgery [Figure 5b and c]. Further, MRA revealed

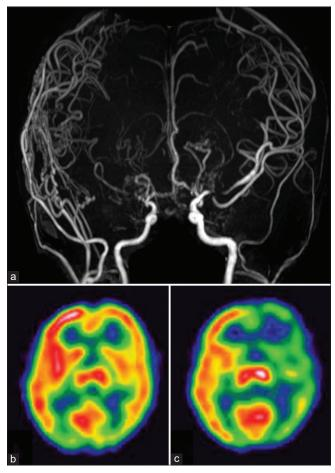

Figure 2: (a) Magnetic resonance angiography revealed good angiogenesis from the external carotid system to the right cerebral hemisphere and progression of stenosis in the left middle cerebral artery. (b and c) Single-photon emission computed tomography with iodine-123 iodoamphetamine showed preserved cerebral blood flow and a significant decrease in vascular reserve in the left hemisphere.

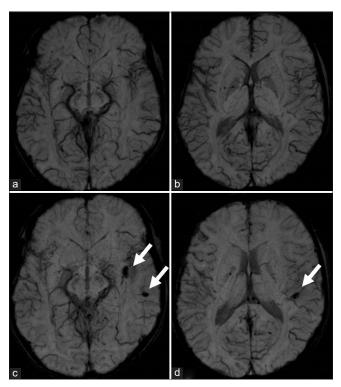

Figure 3: (a and b) Six months after the initial surgery, susceptibility-weighted imaging (SWI) revealed the absence of cerebral microbleeds (CMBs) in the left hemisphere. (c and d) Nine months after the initial surgery, SWI showed three *de novo* CMBs in the left hemisphere (white arrows).

shrinkage of the anterior choroidal artery and disappearance of abnormal collaterals [Figure 5d and e].

DISCUSSION

In adult moyamoya disease, intracerebral and intraventricular hemorrhage is a major symptom, and it can be caused by the rupture of dilated and fragile moyamoya vessels caused by long-term hemodynamic stress. Recently, it has been shown that moyamoya vessels flow back into the medullary artery through periventricular anastomosis and perfuse the cerebral cortex, and vulnerability of periventricular anastomosis is considered to be the cause of hemorrhage. Funaki et al. classified the periventricular anastomosis into three types according to the perforating artery: lenticulostriate, thalamic, and choroidal type.^[5] In this case, the collateral network was the choroidal type. Although the appearance of the CMBs was not around the periventricular anastomosis, it was considered that there was a hemodynamic stress through this abnormal anastomosis. In recent years, attention has been paid to the relationship between moyamoya disease and CMBs. Kuroda et al. have reported that the annual risk of hemorrhagic stroke is 6.6% in adult patients with asymptomatic CMBs.^[14] Revascularization can reduce hemodynamic stress in moyamoya vessels and the risk of hemorrhagic stroke.[6,8,20,21]

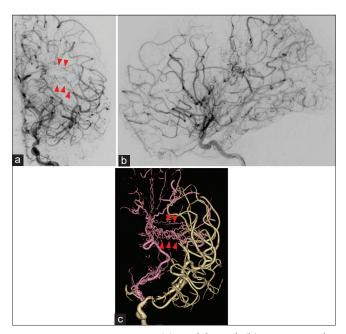

Figure 4: Anteroposterior (a) and lateral (b) views on the left internal carotid angiography revealed the absence of cerebral aneurysm. Left internal carotid angiography (a) and three-dimension reconstruction angiography (c) revealed the abnormal collaterals from the anterior choroidal artery form periventricular anastomosis, which continued to the middle cerebral artery through the medullary artery (red arrowheads).

All studies have included adult patients. Asymptomatic CMBs can be a significant predictor of hemorrhagic stroke in adult patients with moyamoya disease. To the best of our knowledge, asymptomatic CMBs are extremely rare in pediatric patients, and there are only two reports, seven available cases.^[17,19] There are even fewer studies on de novo CMBs. Kuroda et al. showed that the annual incidence of *de novo* microbleeds was 1.7% in adult patients.^[14] However, there is no previous study on de novo CMBs in pediatric patients, and this is the first report on this condition. Thus, its significance is completely unknown. In the current case, de novo CMBs were characterized by the progression of stenosis in the left MCA. Pediatric patients with hemorrhagic moyamoya disease often presented with TIAs before the hemorrhage.^[1,15] Ahn et al. reported that the mean duration of the symptoms before hemorrhage was 19.2 months.^[1] Unlike adult cases, hemodynamic stress on the fragile moyamoya vessels of pediatric moyamoya disease should be short-term. In pediatric patients with moyamoya disease who present with TIA due to the relatively rapid progression of vascular stenosis, hemodynamic stress on the moyamoya vessels is increasing and some of the patients may present hemorrhagic events. De novo CMBs in pediatric patients with moyamoya disease may reflect such sudden hemodynamic stress. Although the short-term course is good

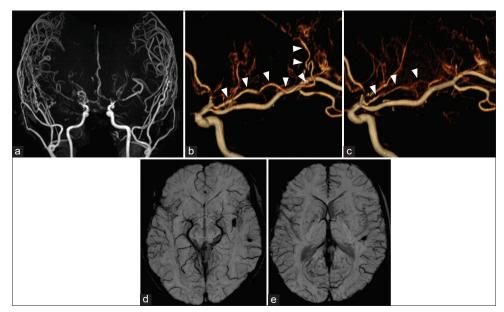

Figure 5: (a) Magnetic resonance angiography (MRA) showed good angiogenesis from the external carotid system to the bilateral cerebral hemispheres. (b and c) Susceptibility-weighted imaging revealed no additional *de novo* cerebral microbleeds 1 year after surgery. Postoperative MRA (e) revealed shrinkage of the anterior choroidal artery and disappearance of abnormal collaterals (white arrowheads) compared to preoperative MRA (d).

in the current case, follow-up period is too short to assess for rebleeding and long-term follow-up is still important. More cases of *de novo* CMBs in pediatric patients with moyamoya disease should be evaluated.

CONCLUSION

Herein, we report a case of *de novo* CMBs in a pediatric patient with moyamoya disease. The significance of *de novo* CMB is unknown because it is an extremely rare condition. However, attention should be paid to not only ischemic stroke but also hemorrhagic stroke. Hence, more cases should be collected.

Acknowledgment

We would like to thank Enago for the English language review.

Declaration of patient consent

Patient's consent not required as patients identity is not disclosed or compromised.

Financial support and sponsorship

Nil.

Conflicts of interest

There are no conflicts of interest.

REFERENCES

- 1. Ahn JH, Wang KC, Phi JH, Lee JY, Cho BK, Kim IO, *et al.* Hemorrhagic moyamoya disease in children: Clinical features and surgical outcome. Childs Nerv Syst 2012;28:237-45.
- Baba T, Houkin K, Kuroda S. Novel epidemiological features of moyamoya disease. J Neurol Neurosurg Psychiatry 2008;79:900-4.
- Bao XY, Wang QN, Zhang Y, Zhang Q, Li DS, Yang WZ, et al. Epidemiology of moyamoya disease in china: Single-center, population-based study. World Neurosurg 2019;122:e917-23.
- Chen PC, Yang SH, Chien KL, Tsai IJ, Kuo MF. Epidemiology of moyamoya disease in Taiwan: A nationwide populationbased study. Stroke 2014;45:1258-63.
- Funaki T, Takahashi JC, Houkin K, Kuroda S, Takeuchi S, Fujimura M, *et al.* Angiographic features of hemorrhagic moyamoya disease with high recurrence risk: A supplementary analysis of the Japan adult moyamoya trial. J Neurosurg 2018;128:777-84.
- 6. Irikura K, Miyasaka Y, Kurata A, Tanaka R, Yamada M, Kan S, *et al.* The effect of encephalo-myo-synangiosis on abnormal collateral vessels in childhood moyamoya disease. Neurol Res 2000;22:341-6.
- Ishikawa T, Kuroda S, Nakayama N, Terae S, Kudou K, Iwasaki Y. Prevalence of asymptomatic microbleeds in patients with moyamoya disease. Neurol Med Chir (Tokyo) 2005;45:495-500.
- 8. Jiang H, Ni W, Xu B, Lei Y, Tian Y, Xu F, *et al.* Outcome in adult patients with hemorrhagic moyamoya disease after combined extracranial-intracranial bypass. J Neurosurg 2014;121:1048-55.
- 9. Kazumata K, Shinbo D, Ito M, Shichinohe H, Kuroda S, Nakayama N, *et al.* Spatial relationship between cerebral microbleeds, moyamoya vessels, and hematoma in moyamoya

disease. J Stroke Cerebrovasc Dis 2014;23:1421-8.

- Kikuta K, Takagi Y, Nozaki K, Hanakawa T, Okada T, Mikuni N, *et al.* Asymptomatic microbleeds in moyamoya disease: T2*-weighted gradient-echo magnetic resonance imaging study. J Neurosurg 2005;102:470-5.
- Kikuta K, Takagi Y, Nozaki K, Okada T, Hashimoto N. Histological analysis of microbleed after surgical resection in a patient with moyamoya disease. Neurol Med Chir (Tokyo) 2007;47:564-7.
- 12. Kikuta K, Takagi Y, Nozaki K, Sawamoto N, Fukuyama H, Hashimoto N. The presence of multiple microbleeds as a predictor of subsequent cerebral hemorrhage in patients with moyamoya disease. Neurosurgery 2008;62:104-12.
- 13. Kuroda S, Houkin K. Moyamoya disease: Current concepts and future perspectives. Lancet Neurol 2008;7:1056-66.
- Kuroda S, Kashiwazaki D, Ishikawa T, Nakayama N, Houkin K. Incidence, locations, and longitudinal course of silent microbleeds in moyamoya disease: A prospective T2*weighted MRI study. Stroke 2013;44:516-8.
- 15. Liu P, Han C, Li DS, Lv XL, Li YX, Duan L. Hemorrhagic moyamoya disease in children: Clinical, angiographic features, and long-term surgical outcome. Stroke 2016;47:240-3.
- Mori N, Miki Y, Kikuta K, Fushimi Y, Okada T, Urayama S, et al. Microbleeds in moyamoya disease: Susceptibilityweighted imaging versus T2*-weighted imaging at 3 Tesla.

Invest Radiol 2008;43:574-9.

- 17. Qin Y, Ogawa T, Fujii S, Shinohara Y, Kitao S, Miyoshi F, *et al.* High incidence of asymptomatic cerebral microbleeds in patients with hemorrhagic onset-type moyamoya disease: A phase-sensitive MRI study and meta-analysis. Acta Radiol 2015;56:329-38.
- Sun W, Yuan C, Liu W, Li Y, Huang Z, Zhu W, *et al.* Asymptomatic cerebral microbleeds in adult patients with moyamoya disease: A prospective cohort study with 2 years of follow-up. Cerebrovasc Dis 2013;35:469-75.
- 19. Wenz H, Wenz R, Maros M, Ehrlich G, Al-Zghloul M, Groden C, *et al.* Incidence, locations, and longitudinal course of cerebral microbleeds in European moyamoya. Stroke 2017;48:307-13.
- 20. Yamamoto S, Kuroda S. Long-term effect of surgical revascularization on silent microbleeds in adult moyamoya disease: A case report. Surg Neurol Int 2017;8:99.
- 21. Yamao Y, Takahashi JC, Funaki T, Mineharu Y, Kikuchi T, Okada T, *et al.* Revascularization surgery in childhood associated with a low incidence of microbleeds in adult patients with moyamoya. World Neurosurg 2020;133:e716-21.

How to cite this article: Inoue K, Momozaki A, Furukawa T, Yoshioka F, Ogata A, Masuoka J, Abe T. Case of *de novo* cerebral microbleeds in ischemic-type pediatric moyamoya disease. Surg Neurol Int 2021;12:284.