www.surgicalneurologyint.com

Publisher of Scientific Journals

Surgical Neurology International Editor-in-Chief: Nancy E. Epstein, MD, Clinical Professor of Neurological Surgery, School of Medicine, State U. of NY at Stony Brook.

SNI: General Neurosurgery

Eric Nussbaum, MD National Brain Aneurysm and Tumor Center, Twin Cities, MN, USA



Editor

Case Report

Bilateral central retinal artery occlusion: An exceptional complication after frontal parasagittal meningioma resection

Jafeth Lizana¹, Carlos M. Dulanto Reinoso², Nelida Aliaga³, Walter Marani⁴, Nicola Montemurro⁵

Departments of ¹Neurosurgery and ²Ophthalmology, Hospital Nacional Guillermo Almenara, Lima, Peru, ³Department of Neurosurgery, School of Biomedical Sciences, Universidad Austral, Buenos Aires, Argentina, ⁴Department of Neurosurgery, Mater Dei Hospital, Bari, ⁵Department of Neurosurgery, Azienda Ospedaliera Universitaria Pisana, University of Pisa, Pisa, Italy.

E-mail: Jafeth Lizana - jafethlizana@gmail.com; Carlos M. Dulanto Reinoso - carlos.dulanto.r@upch.pe; Nelida Aliaga - nelida.aliaga.s@gmail.com; Walter Marani - wmarani10@gmail.com; *Nicola Montemurro - nicola.montemurro@unipi.it



*Corresponding author: Nicola Montemurro, Department of Neurosurgery, Azienda Ospedaliera Universitaria Pisana, University of Pisa, Pisa, Italy.

nicola.montemurro@unipi.it

Received : 08 June 2021 Accepted : 17 July 2021 Published : 09 August 2021

DOI 10.25259/SNI_571_2021

Quick Response Code:



ABSTRACT

Background: Central retinal artery occlusion (CRAO) is a rare acute disease associated with great morbidity. It is reported as a complication of surgical procedures, but rarely associated with brain surgery and no reports before due to parasagittal meningioma resection.

Case Description: We present the case of a 41-year-old female who underwent surgery for a parasagittal meningioma and developed a bilateral CRAO as an acute postoperative complication. Most common causes, such as cardiac embolism, carotid pathology and coagulation problems, were discussed and all clinical and neuroradiological exams performed were reported.

Conclusion: Bilateral CRAO as results of brain surgery is extremely rare; however, if it occurs, it should be early recognized and treated to minimize its high morbidity.

Keywords: Case report, Ophthalmic artery, Postoperative management, Retinal artery occlusion, Surgical complication

INTRODUCTION

Non-arteritic central retinal artery occlusion (CRAO) has an incidence of 0.85/100000/year. It has often been related to different surgical procedures; however, rarely to brain surgeries.^[10] Furthermore, clinical presentation of bilateral CRAO is very uncommon and its incidence is about 1–2% of the cases and only isolated reported cases are associated with autoimmune vasculitis such as lupus, Wegener's granulomatosis, and endocarditis.^[4,9,21] CRAO leads to comorbidity, impacting on patient's quality of life. At present, there is little evidence about which treatment can be effective in case of CRAO due to low tolerance to ischemia of the ophthalmic artery (OA) and to the irreversibility of this condition after short time.^[20]

CASE PRESENTATION

Here, we reported a 41-year-old female with a medical history of obesity and diabetes type 2, who underwent surgical resection of a frontal parasagittal with no intraoperative surgical

This is an open-access article distributed under the terms of the Creative Commons Attribution-Non Commercial-Share Alike 4.0 License, which allows others to remix, tweak, and build upon the work non-commercially, as long as the author is credited and the new creations are licensed under the identical terms. ©2021 Published by Scientific Scholar on behalf of Surgical Neurology International

and anesthetic complications and developed complete blindness on awakening as a complication. Postoperative ophthalmological examination revealed bilateral mydriasis and non-reactive to light in both eyes, although bilateral mydriasis can occur after general anesthesia.^[22] Fluorescein angiography showed adequate choroidal filling in both eyes with delayed arterial phase and all subsequent phases; as well as, in late phases an absence of bilateral optic nerve staining occurred, confirming a bilateral CRAO [Figure 1]. The photopic and scotopic electroretinogram showed a prolonged latency and decreased extent of the a and b waves. Postoperative digital subtraction angiography was performed showing adequate blood flow through both OAs and a significant decrease in bilateral choroidal blush [Figures 2]. The echocardiography performed did not reveal vegetations or other valvular alterations. Carotid Doppler showed mild non-obstructive diffuse atheromatosis and type I atheroma plaques in both common carotids, both with biphasic flow, without stenosis and with preserved flow velocities. Whole-body vessels CTA scans were not contributory. Different hematological tests were normal. Brain MRI showed no suggestive lesions of stroke in the DWI sequence and intra-orbital segment hyperintensity in

T2-weighted sequences, suggesting for bilateral optic nerve infarction [Figure 2]. Patient started an early treatment with hyperbaric chamber sessions, continuing with this at discharge, even if patient reported only a very slight improvement in the visual deficit, referring only shadows in her peripheral visual field.

DISCUSSION

CRAO is an ophthalmological emergency due to the short time retina tolerates ischemia (12–15 min) and this is due to the fact that the oxygen consumption rate (13 ml/100 g/min) of the retina is even greater than the brain (3.8 ml/100 g/min).^[20] Although studies in animals found a 100 min tolerance to ischemia, it is very likely that the human retina tolerates arterial flow loss for less time.^[8,20]

The supply of the internal and external retina is the central retinal artery and the posterior short ciliary arteries, respectively.^[11] However, it is reported that only 5% of central retinal occlusions are due to occlusion of the OA; in addition, these arteries are not the only ones responsible for their irrigation in all cases since there are anatomical

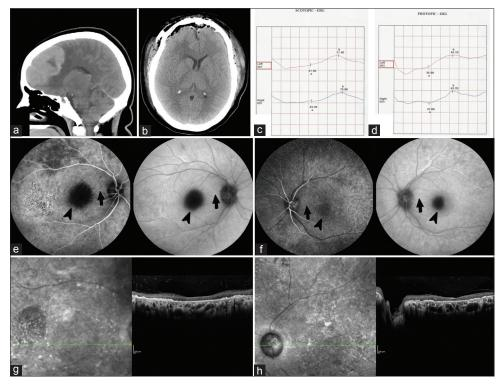

Figure 1: Preoperative (a) and postoperative (b) CT head scans show the site of a parasagittal meningioma and its subsequent complete resection. Bilateral electroretinogram in scotopic (c) and phototopic (d) protocols, which show prolonged latencies, decreased amplitudes and distortion in a and b waves, as signs of moderate to severe diffuse retinopathy in both eyes. Right (e) and left (f) eyes retinal fluorescein biography shows delay in the arterial phase as well as in the optic nerve head hypofluorescence in late phases. The macula is marked with black arrows while the absence of cilioretinal arteries with black arrowheads. Spectral domain optical coherence tomography (at 3 months after surgery) of the right eye (g) and left eye (h) show chronic changes caused by CRAO.

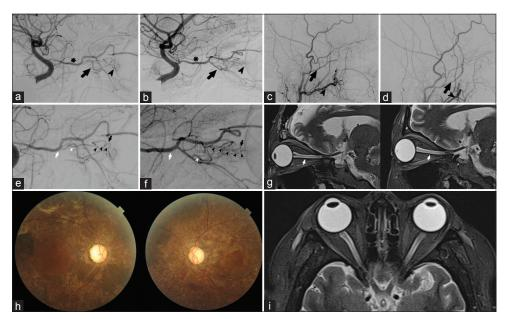

Figure 2: Postoperative right (a) and left (b) internal carotid digital subtraction angiography (DSA) shows ophthalmic artery (black asterisks) on the same side, the ciliary arteries (black arrows) and the attenuated choroidal blush of the eye (black arrowheads). Right (c) and left (d) external carotids DSA shows no choroidal blush nor the presence of some dangerous anastomosis of the ophthalmic artery with the middle meningeal artery (black arrows) or with the internal maxillary (black arrowheads). Postoperative DSA (e) shows the right ophthalmic artery (white arrow), the origin of the central retinal artery (white arrowhead), and the delay in filling in phase of the distal portion of the central retinal artery (black arrowheads), which is partially supplied by the vascular ring of Zinn (black arrow). (f) shows left ophthalmic artery (white arrow), the posterior ciliary artery (white arrowhead), in addition to a delay in the filling of the central retinal artery (black arrow heads) and partial replacement through the vascular ring of Zinn (black arrow). Sagittal (g) T2-weighted brain MRI shows hyperintensity of both optic nerves in its intra-orbital segment (white arrowhead), suggestive of bilateral optic nerve infarction. Right and left fundi (h) at 3 months follow-up after surgery. Axial (i) T2-weighted brain MRI shows hyperintensity of both optic nerves.

variants.^[11] CRAO can be due to several conditions such as embolism, prothrombotic states, genetic diseases, infections, ophthalmological diseases, obstetric pathology, cancer, iatrogenesis, and cosmetic procedures, following a head trauma but also after surgical procedures such as spine, cardiac ophthalmology surgeries, radical neck debulking, endovascular procedures.^[1-3,5,6,13-19] The general and incidence of visual loss as a postsurgical complication is 0.002% in non-ocular nor cardiac surgery.^[19] Risk factors are high blood pressure, blood loss with high crystalloid reposition, prone position, long hours surgery, as also diabetes, and smoking habit.^[12,19,23] A postoperative clinical presentation of bilateral CRAO secondary to elective brain surgery is uncommon and to the best of our knowledge we did not found any previously similar cases report. Given that all hematological tests performed were negative, we believe that our patient reported a bilateral CRAO due to several factors such as diabetes, anemia, microembolism, and/or hemodynamic instability during surgery, resulting in a multifactorial etiology, although the real cause remains unknown. One third of ocular ischemia are due to microemboli in the absence of severe carotid stenosis on Doppler echography,^[7] and this kind of patient remain

a high-risk patient (7%) for stroke during the peri-event CRAO period.

CONCLUSION

The present image report showed a rare case of bilateral CRAO as an acute complication of cranial surgery, which is extremely unusual according to the bibliography, reporting all clinical and neuroradiological exams performed to understand what the cause is, even if it remains unknown.

Declaration of patient consent

The author certifies that he has obtained all appropriate patient consent.

Financial support and sponsorship

Nil.

Conflicts of interest

There are no conflicts of interest.

REFERENCES

- 1. Berg KT, Harrison AR, Lee MS. Perioperative visual loss in ocular and nonocular surgery. Clin Ophthalmol 2010;4:531-46.
- Canseco JA, Schroeder GD, Patel PD, Grasso G, Chang M, Kandziora F, *et al.* Regional and experiential differences in surgeon preference for the treatment of cervical facet injuries: A case study survey with the AO spine cervical classification validation group. Eur Spine J 2021;30:517-23.
- 3. Cho SC, Jung C, Lee JY, Kim SJ, Park KH, Woo SJ. Retinal artery occlusion after intravascular procedures: Case series and literature review. Retina 2019;39:766-78.
- 4. Costello F, Gilberg S, Karsh J, Burns B, Leonard B. Bilateral simultaneous central retinal artery occlusions in Wegener granulomatosis. J Neuroophthalmol 2005;25:29-32.
- Cumurcu T, Doganay S, Demirel S, Cankaya C. Traumatic optic neuropathy and central retinal artery occlusion following blunt ocular trauma. J Clin Med Res 2011;3:55-7.
- Goodwin PL, Vaphiades MS, Johnson AP, Stroud CE. Bilateral central retinal artery occlusion associated with moyamoya syndrome in a sickle cell disease patient. Neuroophthalmology 2008;32:21-6.
- Hayreh SS, Podhajsky PA, Zimmerman MB. Retinal artery occlusion: Associated systemic and ophthalmic abnormalities. Ophthalmology 2009;116:1928-36.
- Hayreh SS, Zimmerman MB, Kimura A, Sanon A. Central retinal artery occlusion. Retinal survival time. Exp Eye Res 2004;78:723-36.
- 9. Hua L, Patel K, Corbett JJ. Bilateral central retinal artery occlusion in a patient with systemic lupus erythematosus. J Stroke Cerebrovasc Dis 2015;24:e139-41.
- Kitthaweesin K, Moontawee K, Thanathanee O. Sudden visual loss and total ophthalmoplegia after brain surgery. Neuroophthalmology 2009;33:59-61.
- 11. Michalinos A, Zogana S, Kotsiomitis E, Mazarakis A, Troupis T. Anatomy of the ophthalmic artery: A review concerning its modern surgical and clinical applications. Anat Res Int 2015;2015:591961.
- 12. Montemurro N, Perrini P, Rapone B. Clinical risk and overall survival in patients with diabetes mellitus, hyperglycemia and glioblastoma multiforme. A review of the current literature. Int J Environ Res Public Health 2020;17:8501.

- Montemurro N, Santoro G, Marani W, Petrella G. Posttraumatic synchronous double acute epidural hematomas: Two craniotomies, single skin incision. Surg Neurol Int 2020;11:435.
- 14. Montemurro N. Intracranial hemorrhage and COVID-19, but please do not forget "old diseases" and elective surgery. Brain Behav Immun 2021;92:207-8.
- Murthy RK, Perez L, Priluck JC, Grover S, Chalam KV. Acute, bilateral, concurrent central retinal artery occlusion in sickle cell disease after use of tadalafil (Cialis). JAMA Ophthalmol 2013;131:1471-3.
- Myers MA, Hamilton SR, Bogosian AJ, Smith CH, Wagner TA. Visual loss as a complication of spine surgery: A review of 37 cases. Spine 1997;22:1325-9.
- 17. Park KH, Kim YK, Woo SJ, Kang SW, Lee WK, Choi KS, *et al.* Iatrogenic occlusion of the ophthalmic artery after cosmetic facial filler injections: A national survey by the Korean retina society. JAMA Ophthalmol 2014;132:714-23.
- Perrini P, Pieri F, Montemurro N, Tiezzi G, Parenti GF. Thoracic extradural haematoma after epidural anaesthesia. Neurol Sci 2010;31:87-8.
- Ripart J, Desmonts JM. Loss of vision after anaesthesia for nonophthalmic surgery: A persistent problem. Eur J Anaesthesiol 2009;26:524-6.
- Tobalem S, Schutz JS, Chronopoulos A. Central retinal artery occlusion-rethinking retinal survival time. BMC Ophthalmol 2018;18:1-6.
- 21. Vukkadala T, Balaji A, Azad SV, Kumar V. Bilateral central retinal artery occlusion in a patient with diagnosed Takayasu's arteritis. Indian J Ophthalmol Case Rep 2021;1:71.
- 22. Weng W, Gao W, Zhao X, Mao Q, Gao G, Feng F. Bilateral mydriasis secondary to propofol administration in a patient with hypertensive cerebellar hemorrhage. J Neurosurg Anesthesiol 2018;30:278-9.
- 23. Xia T, Zarbin MA, Bhagat N. Retinal artery occlusions in young adults; a neuro-surgical complication. Invest Ophthalmol Vis Sci 2018;59:4278-8.

How to cite this article: Lizana J, Reinoso CM, Aliaga N, Marani W, Montemurro N. Bilateral central retinal artery occlusion: An exceptional complication after frontal parasagittal meningioma resection. Surg Neurol Int 2021;12:397.