



Surgical Neurology International

Editor-in-Chief: Nancy E. Epstein, MD, Clinical Professor of Neurological Surgery, School of Medicine, State U. of NY at Stony Brook.

SNI: Neuro-Oncology

Mitsutoshi Nakada, MD Kanazawa University, Ishikawa, Japan



Case Report

ScientificScholar®

Publisher of Scientific Journals

Extraosseous extradural ewing sarcoma of the thoracic spine: Case report and literature review

Minaam Farooq¹, Biah Mustafa¹, Kashif Ali Sultan^{2,3}, Mohammad Ashraf⁴, Naveed Ashraf², Abubakar Siddiqua^{3,5}

Department of Neurosurgery, King Edward Medical University, Department of Neurosurgery, Allama Iqbal Medical College, Jinnah Hospital Lahore, Lahore, Punjab, Pakistan, Farooq Hospital, Westwood, Lahore, Pakistan, President Glasgow Neuro Society, Wolfson School of Medicine, University of Glasgow, Scotland, United Kingdom, ⁵Department of Neurology, Ameeruddin Medical College, Lahore, Punjab, Pakistan.

E-mail: Minaam Farooq - minaamkemu2018@gmail.com; Biah Mustafa - biahmustafa97@gmail.com; *Kashif Ali Sultan - sultankashif11@gmail.com; Mohammad Ashraf - mohammad _5676@hotmail.com; Naveed Ashraf - drnashraf@yahoo.com; Abubakar Siddique - naqsham _2009@yahoo.com



*Corresponding author:

Kashif Ali Sultan, Department of Neurosurgery, Allama Iqbal Medical College, Jinnah Hospital Lahore and Farooq Hospital, Westwood Lahore, Punjab Pakistan.

sultankashif11@gmail.com

Received: 08 August 2021 Accepted: 02 October 2021 Published: 25 October 2021

DOI

10.25259/SNI_790_2021

Quick Response Code:



ABSTRACT

Background: As part of the 'small round-cell tumor' family, Ewing's sarcoma (ES) is a malignant mesenchymal tumor classified as a primitive neuroectodermal tumor (PNET). Within the PNETs, spinal extraosseous extradural lesions are exceedingly rare.

Case Description: A 19-year-old male presented with a one-month history of back pain and paraparesis with loss of urinary control. The MRI revealed an intradural, extramedullary mass at the T3-T4 level. Intraoperatively, the tumor was solely extradural, without evidence of local invasion; it was entirely removed. Due to the high risk of metastasis, the patient was subsequently treated with chemotherapy and radiation. In addition, similar studies on PNETs were reviewed.

Conclusion: A 19-year-old male presented with a paraparesis attributed to an extraosseous extradural ES at the T3-T4 level. Following total gross resection, he was successfully managed with chemotherapy and radiation. The patient has been in remission for one month.

Keywords: Ewing's sarcoma, Extradural, Extraskeletal, Primitive neuroectodermal tumor, Spine

INTRODUCTION

Primary spinal extradural Ewing's sarcoma (ES), also known as primitive neuroectodermal tumors (PNETs), are rare. According to the World Health Organization classification, PNET is an undifferentiated round cell tumor that arises from primitive neuroepithelial cells. They constitute a heterogeneous group of malignant tumors of childhood and early adulthood. Spinal Epidural PNET/peripheral PNET have an incidence of <1% of primary spinal tumors.[4]

Here, we evaluated a 19-year-old male with an extradural extraosseous T3-T4 ES managed with total gross excision, radiation, and chemotherapy, showing no evidence of recurrence a month later.

CASE PRESENTATION

Clinical presentation

A 19-year-old male presented with a progressive T5-level paraparesis, a T5 sensory level, and sphincter dysfunction of one month's duration [Table 1].

This is an open-access article distributed under the terms of the Creative Commons Attribution-Non Commercial-Share Alike 4.0 License, which allows others to remix, tweak, and build upon the work non-commercially, as long as the author is credited and the new creations are licensed under the identical terms. ©2021 Published by Scientific Scholar on behalf of Surgical Neurology International

Radiological evaluation

The thoracic MRI showed an intradural extramedullary lesion at the T3-T4 level; it was well-defined, predominantly right-sided with significant cord compression and lobulated, measuring 3.6 cm \times 1.7 cm \times 1.5 cm with "tentacles" extending superiorly. On MRI, it was isointense on T1, and heterogeneously hyperintense on T2 weighted sequences, showing partial peripheral enhancement with Gadolinium-DTPA. There was also obliteration of CSF tab the level of T3/ T4 maximal compression [Figures 1 and 2].

Table 1: Summary of current case.		
Parameter	Current Case	
Age	19 years	
Gender	Male	
Presenting Complaint	Back pain, paraparesis, sphincter	
	dysfunction	
Location of Tumor	Intradural, extra medullary lesion	
Level of Tumor	T3-T4	
Resection	Complete	
Adjuvant treatment	CT + RT	
CD99	Positive	
t(11:22)	Positive	
Outcome	NED (1 month)	
NED: No evidence of disease		

Surgery

The patient underwent a T3-T4 laminectomy. The lesion proved to be entirely extradural in location and was soft and vascular; the lesion was fully excised. However, there was profuse intraoperative bleeding, requiring 1 unit of RBC transfusion.

Pathology and molecular cytogenetics confirmation of the diagnosis of epidural EWS

The histological examination revealed a malignant neoplasm consistent with Epidural EWS; cells were arranged in groups, sheets, and nests. Individual tumor cells were round/ oval, had uniform round nuclei and clear cytoplasm; a few cells showed a high nucleus to cytoplasm (N/C) ratio and prominent nucleoli. Atypical mitotic figures and areas of necrosis were also seen. [Figure 3].

Molecular cytogenetics further confirmed the diagnosis, along with a fluorescence in situ hybridization analysis to assess the EWS gene locus.

Adjuvant therapy

Following confirmation, the patient was treated with a multiagent chemotherapy regimen as well as radiation therapy.

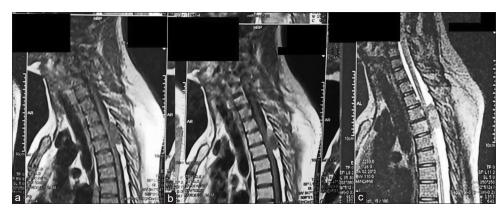

Figure 1: Preoperative sagittal view of current case showing (a) T1 (without contast), (b) T1 (with contrast), (c) T2 (without contrast)

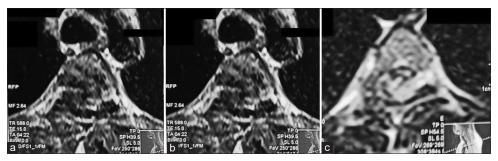

Figure 2: Preopertaive axial view of current case showing (a) T1 (without contrast), (b) T1 (with contrast), (c) T2 (without contrast).

Review of literature

Forty-three studies have previously reported a total of 59 cases. The findings of these studies, including our current case, are summarised in [Table 2].

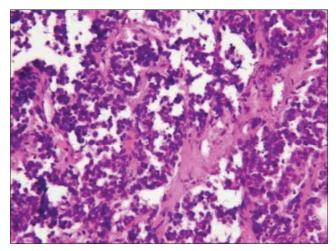

Figure 3: Immunohistochemically, the cells were positive for CD99. The complete reactivity pattern of the specimen is shown in Table 2.

Table 2: Summary of literature review.	
Feature	Frequency
Gender	M (<i>n</i> =35)
	F (<i>n</i> =25)
Level	Cervical (<i>n</i> =11)
	Cervicothoracic (<i>n</i> =6)
	Thoracic (n=15)
	Thoracolumbar (<i>n</i> =3)
	Lumbar (n=15)
	Lumbosacral (<i>n</i> =6)
Resection	Sacral (n=2)
Resection	Partial $(n=31)$
	Complete (n =28) N/A (n =1)
Adjuvant treatment	RT only $(n=2)$
Adjuvant treatment	CT only $(n=2)$
	RT + CT (n=47)
	None $(n=2)$
	N/A (n=2)
CD99	+(n=22)
	N/A (<i>n</i> =38)
t(11:22)	+(n=5)
-()	- (n=1)
	N/A (<i>n</i> =54)
Outcome	DOD (<i>n</i> =20)
	NED (<i>n</i> =33)
	AWD $(n=3)$
	N/A (<i>n</i> =4)

M: Male, F: Female, N/A: Not applicable, RT: Radiotherapy, CT: Chemotherapy, DOD: Dead of disease, NED: No evidence of disease, AWD: Alive with disease

DISCUSSION

Till today, about 40 case reports/series of extradural spinal ED have been reported, mostly occurring in adolescents and young adults and mostly in males. The most common presenting complaint is chronic back pain, paraparesis, and sphincter dysfunction later in the clinical course.

Most extradural ES involve multiple levels and may vary in location for each case, mostly presenting in the sacral region. CT scans best document dumb-bell-shaped tumors with foraminal widening, [1] and scalloping of bones, [6] soft tissue mass with or without pleural and rib damage. [5] Periodic acid-Schiff stain was positive in all reported cases. On light microscopy, poorly differentiated, small round cells are seen with mitotic figures, a high N/C ratio, and scanty cytoplasm that form nests, sheets, lobules, or occasionally rosettes. On electron microscopy, scanty cytoplasmic organelles are seen, accompanied by growth cones suggestive of glial cell differentiation.^[5] About 95% of the EES cases show nonspecific CD99 (MIC2) positivity.[3] Other tumor markers that are usually ordered include CD-34, CD-20, CD-10, Tdt, and others. The t(11;22) (q24;q12) translocation is a chromosomal abnormality seen in 90% of cases of ES, which results in the formation of a fusion transcript.[2] Treatment regimens include partial/gross total resection, followed by radiotherapy and chemotherapy. Cases not receiving any adjuvant therapy typically died only a few months later.

CONCLUSION

Extraskeletal Ewing sarcomas are exceedingly rare. The best outcomes are achieved with gross total resection, followed by adjuvant radiation and chemotherapy.

Declaration of patient consent

The authors certify that they have obtained all appropriate patient consent.

Financial support and sponsorship

Nil.

Conflicts of interest

There are no conflicts of interest.

REFERENCES

- Allam K, Sze G. MR of primary extraosseous Ewing sarcoma. AJNR Am J Neuroradiol 1994;15:305-7.
- Delattre O, Zucman J, Plougastel B, Desmaze C, Melot T, Peter M, et al. Gene fusion with an ETS DNA-binding domain caused by chromosome translocation in human tumours. Nature 1992;359:162-5.

- Folpe AL, Goldblum JR, Rubin BP, Shehata BM, Liu W, Dei Tos AP, et al. Morphologic and immunophenotypic diversity in Ewing family tumors: A study of 66 genetically confirmed cases. Am J Surg Pathol 2005;29:1025-33.
- García-Moreno R, Bernal-García LM, Pineda-Palomo M, Botana-Fernández M, Gilete-Tejero IJ, Cabezudo-Artero JM. Sarcoma de Ewing extraesquelético epidural. Caso clínico y revisión de la literatura. Neurocirugia 2015;26:151-6.
- Patil AS, Gupta PP, Iratwar SW. Primary spinal extradural extraosseous primitive neuroectodermal Tumor/Ewing's

- sarcoma: A critical analysis and review. Asian J Neurosurg 2021;16:276-80.
- Shin JH, Lee HK, Rhim SC, Cho KJ, Choi CG, Suh DC. Spinal epidural extraskeletal Ewing sarcoma: MR findings in two cases. AJNR Am J Neuroradiol 2001;22:795-8.

How to cite this article: Farooq M, Mustafa B, Sultan KA, Ashraf M, Ashraf N, Siddique A. Extraosseous extradural ewing sarcoma of the thoracic spine: Case report and literature review. Surg Neurol Int 2021;12:542.