www.surgicalneurologyint.com

Surgical Neurology International

Editor-in-Chief: Nancy E. Epstein, MD, Clinical Professor of Neurological Surgery, School of Medicine, State U. of NY at Stony Brook. Editor

SNI: Spine

ScientificScholar[®]

Publisher of Scientific Journals

Case Report

Knowledge is power

Open Access

Nancy E. Epstein, MD Clinical Professor of Neurological Surgery, School of Medicine, State U. of NY at Stony Brook

Diagnosis of spinal dural defect using three-dimensional fast steady-state MR in patient with superficial siderosis: A case report

Noritaka Sano^{1,2}, Takeshi Kawauchi¹, Narufumi Yanagida³, Sadaharu Torikoshi¹, Hiroyuki Ikeda¹, Tadakazu Okoshi⁴, Makoto Hayase¹, Masaki Nishimura¹, Hiroki Toda¹

¹Department of Neurousurgery, Japanese Red Cross Fukui Hospital, Fukui, ²Department of Neurosurgery, Kyoto University Graduate School of Medicine, Kyoto, Departments of ³Neurology and ⁴Pathology, Japanese Red Cross Fukui Hospital, Fukui, Japan.

E-mail: *Noritaka Sano - n_sano@kuhp.kyoto-u.ac.jp; Takeshi Kawauchi - hayato281@gmail.com; Narufumi Yanagida - yanasoi@kuhp.kyoto-u.ac.jp; Sadaharu Torikoshi - sr358@kuhp.kyoto-u.ac.jp; Hiroyuki Ikeda - rocky@kuhp.kyoto-u.ac.jp; Tadakazu Okoshi - tokoshi.patho@gmail.com; Makoto Hayase - hayase.makoto@gmail.com; Masaki Nishimura - masakins@kuhp.kyoto-u.ac.jp; Hiroki Toda - hi-toda@kitano-hp.or.jp



*Corresponding author: Noritaka Sano, Department of Neurosurgery, Kyoto University Graduate School of Medicine, Kyoto, Japan.

n_sano@kuhp.kyoto-u.ac.jp

Received : 09 June 2022 Accepted : 22 June 2022 Published : 08 July 2022

DOI 10.25259/SNI_531_2022

Quick Response Code:



ABSTRACT

Background: Spinal dural defects can result in superficial siderosis (SS) of the central nervous system. Closure of the defect can stop or slow the progression of the disease. Here, we evaluated, whether preoperative threedimensional fast steady-state acquisition MR could adequately detect these defects and, thus, facilitate their closure and resolution.

Case Description: A 65-year-old right-handed male presented with a 33-year history of the left C8 root avulsion and a 3-year history of slowly progressive gait difficulties and hearing loss. The T2*-weighted imaging revealed symmetrical hemosiderin deposition throughout his central nervous system. A left C6-C7 dural defect involving only inner layer was identified using a three-dimensional MR (3D-FIESTA). It was treated through a left C6-7 hemilaminectomy and successfully sealed with adipose tissue and fibrin glue. Subsequently, the progression of cerebellar ataxia was halted, nevertheless the sensorineural hearing loss worsened even over the next 2 years.

Conclusion: 3D-FIESTA reconstruction was approved to be useful tool for identifying the tiny hole of the inner dural layer responsible for SS.

Keywords: Detection, Dural defect, Magnetic resonance imaging, Superficial siderosis

INTRODUCTION

Superficial siderosis (SS) of the central nervous system is a progressive disease caused by hemosiderin deposition due to repeated hemorrhage into the subarachnoid space.^[4] Symptoms of classical SS include the slow progression of cerebellar ataxia, hearing loss, myelopathy, and dementia.^[4] It is typically due to a spinal dural defect and subsequent fluid collection in the epiarachnoid space.^[8] More recently, duplicated dura matter and a collection of fluid between the two layers have been reported in some patients with SS.^[6] Repair of the dural defect often stabilizes or resolves symptoms.^[2,7] Constructive interference in steady-state (CISS)-magnetic resonance imaging (MRI) or fast imaging employing steady-state acquisition (FIESTA)-MRI has

This is an open-access article distributed under the terms of the Creative Commons Attribution-Non Commercial-Share Alike 4.0 License, which allows others to remix, transform, and build upon the work non-commercially, as long as the author is credited and the new creations are licensed under the identical terms. ©2022 Published by Scientific Scholar on behalf of Surgical Neurology International

been reported to be useful for detecting the defect.^[6] Here, we report a 65-year-old male with SS, whose spinal dural defect was identified by three-dimensional FIESTA-MRI and successfully closed by a minimally invasive surgery.

CASE DESCRIPTION

A 65-year-old man presented with a history of the left C8 root avulsion 33 years before, 3-year history of slowly progressive gait difficulties and hearing loss, and a 2-week history of a headache. A neurological examination revealed sensorineural deafness, mild truncal ataxia, and findings consistent with the long-standing left C8 root avulsion. The brain CT on arrival demonstrated a left chronic subdural hematoma, and following evacuation, the headache was promptly resolved [Figure 1a]. In addition, the patient underwent neck clipping of a right middle cerebral artery aneurysm, because a latent subarachnoid hemorrhage from the aneurysm was suspected on brain MRI [Figures 1b and c]. The CSF was xanthochromic and engorged pial vessels were prominent throughout the surface of the cerebrum [Figure 1d]. The whole brain surface was yellowish, and we confirmed microscopically the hemosiderin-laden macrophages on the surface of the arachnoid [Figure 1e]. However, no evidence of bleeding was observed around the aneurysm. Thereafter, a cervical spinal inner dural defect and fluid collection between the two dural layers around it was detected by CT myelography and spinal MRI, which facilitated accurate surgical closure of the defect.

MRI results and laboratory studies

T2*WI after the evacuation surgery revealed hemosiderin deposition throughout both cerebral hemispheres and cerebellar hemispheres as well as spinal cord [Figure 1b],

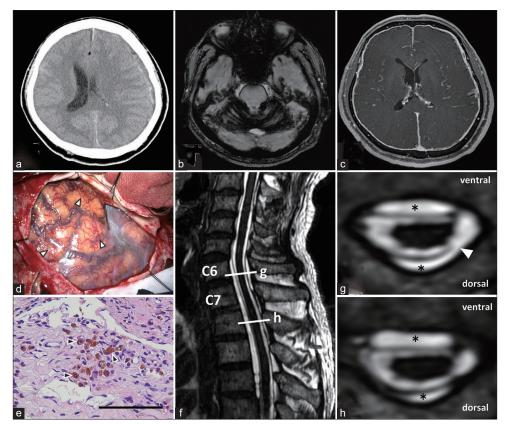

Figure 1: Key features and imaging findings before the dural defect closure operation. (a) Brain CT: chronic thin left subdural hematoma. (b) Brain T2*-MRI: thick symmetrical deposition of hemosiderin on surface of cerebellum/brainstem. (c) Contrast Brain MRI: marked dural thickening/ enhancement, consistent with CSF hypovolemia. (d) Intraoperative view during aneurysmal clipping: diffuse hemosiderin deposition, and engorged pial vessels throughout the surface of the cerebrum (arrowheads). (e) Hematoxylin-eosin stain of arachnoid: hemosiderin-laden macrophages (arrowheads) is prominent on the surface (original magnification $\times 200$, black bar = 100 μ m). (f) Sagittal reverse FIESTA-MRI: longitudinal ventral/dorsal fluid collection interdurally from C6 to Th4. (g and h) Axial reverse FIESTA-MRI: fluid collection (asterisk) adjacent to the dural sac, and dural defect at the left C6/7 level (arrowhead). Cross-sections as indicated by the lines in Figure 1f.

and the dura matter was thickened and remarkably enhanced by gadolinium consistent with intracranial hypovolemia [Figure 1c]. Reversed FIESTA-MRI (TR = 4.6 ms, TE = 1.9 ms, ST = 0.5 mm; Discovery MR750w 3.0Tesla, General Electric; Fairfield, CT) revealed an accumulation of CSF between two dural layers of C6-Th4, involving both the dorsal and ventral dural layers [Figures 1f-h]. A 3D reconstruction of FIESTA-MRI scan was used to visualize the range of duplicated dura matter and the characteristic shape of the outer layer [Figures 2a-c].

A lumbar puncture before the craniotomy revealed opening pressure of 7 cmH₂O, xanthochromia (4200 red blood cells/ μ L), and an elevated protein level (146 mg/dL) [Table 1].

Surgery and postoperative course

After completing a left C6-7 hemilaminectomy, no extradural fluid collection was identified, and a nearly identical dural structure to the preoperative 3D-FIESTA-MRI was confirmed [Figure 2d]. Once a 5-mm incision was made in the outer dural layer, CSF within the interdural space flowed out, and a fistula of inner dural layer was found exactly at the

site of exposure which was closed completely with an adipose tissue and fibrin glue [Figure 2e].

Postoperatively, the reverse FIESTA-MRI revealed slight decrease of CSF in the interdural space [Figures 3a-c]. One year later, xanthochromia and high protein concentration in the CSF were resolved, and the cerebrospinal pressure was normalized [Table 1]. Over the next 2 postoperative years, cerebellar ataxia and headache have resolved. However, the deposition of hemosiderin on T2*WI did not change and sensorineural hearing loss has worsened even thereafter [Table1].

DISCUSSION

Etiology of SS

Here, we reported a case of SS related to duplicated dura matter caused by a defect of the inner dural layer, which is detected utilizing 3D-FIESTA-MRI and minimized the operative invasiveness. Kumar *et al.* first reported cases of spinal dural defect treated by surgical repair.^[8] Cheng *et al.* considered that an increased epidural pressure may damage the fragile venous plexus, leading to recurrent microbleeding.^[2] Recently, Hosokawa *et al.* suggested that the

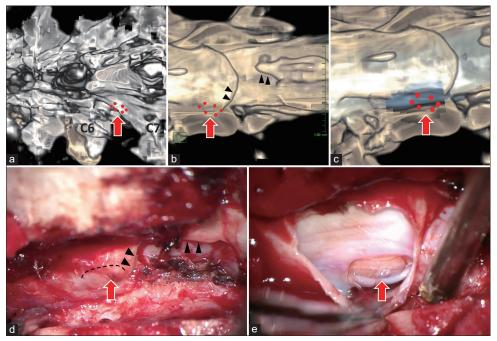

Figure 2: (a) A 3D-reconstruction of the FIESTA-MRI: preoperatively estimated location of the dural defect left side at C6/7. (b) A dorsal view of 3D-FIESTA-MRI showing the characteristic surface structure. (c) After opening the outer layer of the dura, a blue-colored spinal cord is shown through the opening. (d) Intraoperative photograph showing the identical duplicated dural folds around C6/7 (broken line: incision in outer dura). (e) Another intraoperative photograph showing the inner dural defect. All red arrows/red dots indicate the same dural defect, with black arrowheads in (b) and (d) indicate the same characteristic folds of the outer dural layer.

defect of inner dural layer cause dissection between two dural layers, and subsequent continuous leak of blood according to Monro–Kellie hypothesis.^[6,10]

Repair of spinal dural defects to treat SS

Various imaging modalities have been utilized to identify the dural defects responsible for SS. Kumar *et al.* reported the usefulness of dynamic CT myelography,^[9] and Arishima *et al.* used coronary angioscope as a spinal endoscope along with CT myelography.^[1] Egawa *et al.* suggested

Table 1: Pre- and post-operative findings.						
	Presurgery	12 months Postsurgery	3 years Postsurgery			
MRI findings						
Interdural fluid	-	Ť	\rightarrow			
collection						
Hemosiderin	-					
deposition						
CSF findings						
Appearance	Xanthochromia	Clear	-			
Protein	146	54↓	-			
(mg/dL)						
Total	0.2	0 1	-			
bilirubin						
(mg/dL)	1000					
RBCs	4200	000↓	-			
(number of						
cells/mm³) Initial	7	15.5				
	/	15.5	-			
pressure (cmH ₂ O)						
Symptoms						
Headache	Progressive	Improved	Improved			
Sensorineural	Progressive	Worsened	Worsened			
hearing loss	11081000110					
Cerebellar	Progressive	Improved	Improved			
ataxia		<u>r</u> • • • •				

using CISS-MRI for detecting the defect,^[3] and Hosokawa et al. proposed the use of CISS reverse MRI.^[6] Hingwala et al. emphasized the usefulness of a 3D reconstruction image for visualizing the structure adjacent to CSF.^[5] Representative literatures focusing on imaging modalities to find spinal dural defects are listed in Table 2. In this case, 3D-FIESTA-MRI showed that the fluid collection was isolated and surrounded by the duplicated dural layers, which was suggested by Hosokawa et al.[6] Although we could not see a spinal dural defect from the outside, we could confidently identify the location of the defect with only a 5-mm incision of the outer layer thanks to the nearly identical 3D dural image. Therefore, 3D-FIESTA-MRI might be useful for minimizing the surgical invasiveness, especially for cases with fluid collection in the interdural space.

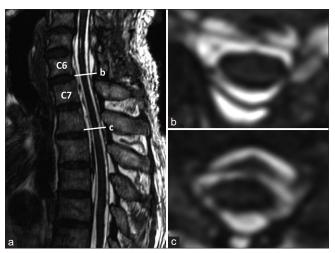

Figure 3: (a) Postoperative sagittal reverse FIESTA-MRI: interdural fluid collection was slightly decreased. (b and c) Axial reverse FIESTA-MRI showing a slight decrease of CSF in the interdural space. Both pictures are cross-sections corresponding to lines in Figure 3a.

Table 2: Review of the representative literature of SS treated by dural closure.						
	Imaging modality	Cause of SS	Surgical treatment	Neurological outcome		
Kumar <i>et al.</i> (2005) ^[9] (3 cases) Egawa <i>et al.</i> (2013) ^[3] (2 cases)	CT (dynamic) myelography CISS MRI	Spinal dural defect (3/3 cases) Spinal dural defect (2/2 cases)	Defect closure (muscle piece) Defect closure (suture)	Stabilized (1/3) Not documented (2/3) Headache improved (1/2), stabilized (1/2) Ataxia and hearing loss worsened (1/2), stabilized (1/2)		
Arishima <i>et al.</i> (2017) ^[1] (2 cases) Hosokawa <i>et al.</i> (2018) ^[6] (3 cases) Present case (2022)	Spinal endoscopy CT myelography CISS reverse MRI 3D-FIESTA-MRI	Spinal dural defect (2/2 cases) Spinal inner dural defect (3/3 cases) Spinal inner dural defect	(fat/fibrin glue)	Headache improved (2/2) Other symptoms stabilized (2/2) Stabilized (3/3) Ataxia and headache improved Sensorineural hearing loss worsened		

CONCLUSION

The 3D-FIESTA-MRI was an excellent tool for visualizing the dural defect responsible for SS of the central nervous system and was critical for preoperative planning to occlude the fistula with a minimal invasiveness.

Declaration of patient consent

The authors certify that they have obtained all appropriate patient consent.

Financial support and sponsorship

Nil.

Conflicts of interest

There are no conflicts of interest.

REFERENCES

- 1. Arishima H, Higashino Y, Yamada S, Akazawa A, Arai H, Tsunetoshi K, *et al.* Spinal endoscopy combined with selective CT myelography for dural closure of the spinal dural defect with superficial siderosis: technical note. J Neurosurg Spine 2017;28:96-102.
- 2. Cheng CY, Chen MH, Wang SJ, Lin KP. A proposed mechanism of superficial siderosis supported by surgical and neuroimaging

findings. Med Hypotheses 2011;76:823-6.

- 3. Egawa S, Yoshii T, Sakaki K, Inose H, Kato T, Kawabata S, *et al.* Dural closure for the treatment of superficial siderosis. J Neurosurg Spine 2013;18:388-93.
- 4. Fearnley JM, Stevens JM, Rudge P. Superficial siderosis of the central nervous system. Brain 1995;118 Pt 4:1051-66.
- Hingwala D, Chatterjee S, Kesavadas C, Thomas B, Kapilamoorthy TR. Applications of 3D CISS sequence for problem solving in neuroimaging. Indian J Radiol Imaging 2011;21:90-7.
- Hosokawa M, Murata K, Hironishi M, Koh J, Nishioka K, Nakao N, *et al.* Superficial siderosis associated with duplicated dura mater detected by CISS reverse MRI. J Neurol Sci 2018;392:38-43.
- 7. Kumar N, Lane JI, Piepgras DG. Superficial siderosis: Sealing the defect. Neurology 2009;72:671-3.
- Kumar N, Cohen-Gadol AA, Wright RA, Miller GM, Piepgras DG, Ahlskog JE. Superficial siderosis. Neurology 2006; 66:1144-52.
- 9. Kumar N, Lindell EP, Wilden JA, Davis DH. Role of dynamic CT myelography in identifying the etiology of superficial siderosis. Neurology 2005;65:486-8.
- 10. Mokri B. The Monro-Kellie hypothesis: Applications in CSF volume depletion. Neurology 2001;56:1746-8.

How to cite this article: Sano N, Kawauchi T, Yanagida N, Torikoshi S, Ikeda H, Okoshi T, *et al.* Diagnosis of spinal dural defect using threedimensional fast steady-state MR in patient with superficial siderosis: A case report. Surg Neurol Int 2022;13:296.