# Publisher of Scientific Journals

Editor-in-Chief: Nancy E. Epstein, MD, Professor of Clinical Neurosurgery, School of Medicine, State U. of NY at Stony Brook.

Surgical Neurology International

SNI: Neuroanesthesia and Critical Care

Ramsis Ghaly, MD Ghaly Neurosurgical Associates, Aurora, Illinois, USA

Editor



# Original Article

# A prospective-randomized placebo-controlled trial comparing the effects of nebulized dexmedetomidine v/s dexmedetomidine-lignocaine mixture on intraoperative hemodynamics and surgical field quality in patients undergoing endoscopic transnasal transsphenoidal pituitary tumor surgery

Ranganatha Praveen<sup>1</sup>, Manikandan Sethuraman<sup>1</sup>, Smita Vimala<sup>1</sup>, Unnikrishnan Prathapadas<sup>1</sup>, Ajay Prasad Hrishi<sup>1</sup>, Prakash Nair<sup>2</sup>, Sarath Surendran<sup>1</sup>, Arvin Ahuja<sup>1</sup>, Revikrishnan Sreekumar<sup>1</sup>, Bijith Vishnu<sup>3</sup>, Matham Gowtham<sup>2</sup>

<sup>1</sup>Department of Anesthesiology, Division of Neuroanesthesia and Critical Care, Departments of <sup>2</sup>Neurosurgery and <sup>3</sup>Nursing, Sree Chitra Tirunal Institute for Medical Sciences and Technology, Trivandrum, Kerala, India.

E-mail: Ranganatha Praveen - drrpcs@gmail.com; Manikandan Sethuraman - kanmanisethu@gmail.com; Smita Vimala - smita\_vimala@yahoo.com; Unnikrishnan Prathapadas - drunniz@sctimst.ac.in; \*Ajay Prasad Hrishi - drajaysct@gmail.com; Prakash Nair - prakashnair@sctimst.ac.in; Sarath Surendran - sarathpurapuzha@gmail.com; Arvin Ahuja - arvinahuja@yahoo.com; Revikrishnan Sreekumar - revikrishnan@gmail.com; Bijith Vishnu - bijithstat@gmail.com; Matham Gowtham - gowtham23390@gmail.com



\*Corresponding author: Ajay Prasad Hrishi, Department of Anesthesiology, Division of Neuroanesthesia and Critical Care, Sree Chitra Tirunal Institute for Medical Sciences and Technology, Trivandrum, Kerala, India. drajaysct@gmail.com

Received: 22 October 2023 Accepted: 16 November 2023 Published: 15 December 2023

DOI 10.25259/SNI\_858\_2023

Ouick Response Code:



# ABSTRACT

**Background:** During transnasal transsphenoidal pituitary surgery (TNTSS), the primary objective is to maintain stable hemodynamics while ensuring ideal surgical conditions. This study aimed to investigate the effect of nebulized dexmedetomidine on hemodynamic parameters and the quality of the surgical field during TNTSS.

**Methods:** Seventy-five patients scheduled for TNTSS were randomized into three groups of 25 each and received preoperative nebulization with 5 mL of nebulizing fluid consisting of 1.5  $\mu$ g/kg of dexmedetomidine with saline in dexmedetomidine (D) group; 1.5  $\mu$ g/kg of dexmedetomidine with 2% lignocaine in dexmedetomidine-lignocaine (DL) group and normal saline in the control (S) group. Heart rate (HR), mean blood pressure, Formmers score, anesthetic requirement, and emergence were evaluated for each group.

**Results:** Group S had significantly higher HR and mean arterial pressure than the other two groups across various time points during surgery (P < 0.01). The total requirements for fentanyl, propofol, sevoflurane, and labetalol and the incidence of delayed emergence were significantly higher in the S group compared to the other two groups (P < 0.01). The D and DL groups exhibited significantly better surgical field conditions than the S group. In all the parameters assessed, patients in the D group outperformed those in the DL group.

**Conclusion:** The administration of nebulized dexmedetomidine, both alone and in combination with lignocaine, resulted in stable hemodynamics, favorable operative conditions, reduced anesthetic requirement, and facilitated prompt emergence during TNTSS. Nebulized dexmedetomidine proved superior to its combination with lignocaine across all evaluated parameters.

Keywords: Dexmedetomidine, Lignocaine, Nebulization, Pituitary surgery, Transnasal transsphenoidal surgery

This is an open-access article distributed under the terms of the Creative Commons Attribution-Non Commercial-Share Alike 4.0 License, which allows others to remix, transform, and build upon the work non-commercially, as long as the author is credited and the new creations are licensed under the identical terms. ©2023 Published by Scientific Scholar on behalf of Surgical Neurology International

# INTRODUCTION

The anesthetic objective in transnasal transsphenoidal pituitary surgery (TNTSS) is to ensure stable hemodynamics in ideal surgical conditions, along with prompt and smooth recovery for early neurological evaluation.<sup>[12]</sup> A relatively bloodless surgical field enhances visibility and is conventionally achieved by applying adrenaline-soaked gauze to the nasal mucosa at the procedure's outset, often leading to tachycardia and hypertension. These hemodynamic disturbances manifest at various TNTSS stages, such as endoscope insertion, mucosal resection, sphenoid drilling, and sellar dissection.<sup>[12,33]</sup> Moreover, the use of exogenous catecholamines and resultant exaggerated hemodynamic responses could result in adverse cardiovascular events in the perioperative period, especially in patients with secretary pituitary tumors such as Cushing's disease and Acromegaly.<sup>[22]</sup> Furthermore, the standard anesthetic and analgesic concentrations are often inadequate to dampen these undesired hemodynamic responses, necessitating additional doses and resulting in delayed postoperative recovery.<sup>[4]</sup> In addition, these residual effects can precipitate respiratory distress in the postoperative period, especially in the setting wherein nasal packing is routinely done.<sup>[12]</sup> This is further compounded by the inability to provide continuous positive airway pressure ventilation as it is contraindicated in the immediate postoperative period in patients undergoing TNTSS due to the risk of tension pneumocephalus.<sup>[32]</sup>

Various adjuvants, such as lignocaine and dexmedetomidine, have been shown to enhance the surgical field and reduce anesthetic requirements in TNTSS.<sup>[12,17]</sup> Dexmedetomidine's selective a2A-receptor agonism induces sedation, analgesia, sympatholysis, and obtund stress responses during intubation and surgery.<sup>[3,18,21]</sup> Intravenous dexmedetomidine use in TNTSS provides hemodynamic stability, an optimal surgical field, and reduced anesthetic requirements.<sup>[12,31]</sup> Lignocaine, by topical and intravenous route, has been found to provide optimal surgical field and blunts hemodynamic responses to stress in nasal endoscopic procedures, in addition to reducing the inhalational anesthetic requirements during TNTSS.[5,17,28] Although nebulized dexmedetomidine and its mixture with lignocaine have effectively attenuated intubation responses in other surgical settings, its impact on the hemodynamic and perioperative surgical condition during TNTSS has not been explored.<sup>[14,27]</sup> Therefore, in this study, we aim to evaluate the efficacy of nebulized dexmedetomidine in providing optimal surgical conditions along with stable hemodynamics in patients presenting for TNTSS surgery.

## MATERIALS AND METHODS

This prospective, double-blinded, and randomized controlled trial received approval from the Institutional

Ethics Committee (SCT/IEC/1720/SEPTEMBER/2021) and was registered with the Clinical Trials Registry India (CTRI/2022/03/052460). The study included consenting patients aged 18-60 years presenting with pituitary tumors of any gender and classified as American Society of Anesthesiologist (ASA) physical status 1 or 2 and a Glasgow Coma Scale score (GCS) of 15 undergoing elective TNTSS. Exclusion criteria encompassed patients with GCS <15, elevated intracranial pressure, pregnancy, nursing mothers, pituitary apoplexy, and individuals with Cushing's and Acromegaly accompanied by cardiac abnormalities. In addition, the study did not include patients with severe concurrent medical conditions such as decompensated heart failure, advanced liver disease, renal failure, medication allergies, or a history of prior nasal surgery.

Using a computer-generated random number table, patients were allocated into three groups: the dexmedetomidine group, n = 25 (group D); the dexmedetomidine-lignocaine group, n = 25 (group DL); and the control group, n = 25 (group S) [Figure 1]. An anesthesia technician, who was not involved in the study, prepared the nebulization medication in the operating room from a sealed, opaque envelope containing the randomly assigned numbers. Group D patients received nebulization of dexmedetomidine at a dosage of 1.5 µg/kg mixed with saline, resulting in a total volume of 5 mL. Group DL patients received nebulization of dexmedetomidine at a dosage of 1.5 µg/kg combined with 2% lignocaine to a total volume of 5 mL. Meanwhile, Group S patients received nebulization with 5 mL of saline.

## Anesthesia protocol

Standard ASA pre-induction monitors, such as a pulse oximeter, electrocardiogram, and non-invasive blood pressure (BP), were applied in the operating room. Radial artery cannulation was performed under local anesthesia. The patient received nebulization for 10 min, after which anesthesia was induced with injections of fentanyl (2 µg/kg) and propofol, titrated to achieve a loss of verbal response. Endotracheal intubation was facilitated using atracurium (0.5 mg/kg), and a throat pack was inserted following intubation. Anesthesia was maintained using a combination of oxygen and medical air (1:1), sevoflurane at a concentration of 0.8-1 minimum alveolar concentration (MAC), and continuous infusions of fentanyl  $(1-2 \mu g/kg/h)$ and atracurium (0.3 mg/kg/h) to maintain a bispectral index within the range of 40-60. All patients were ventilated to ensure normal carbon dioxide levels, and normothermia was maintained throughout the procedure.

The surgery was performed by an experienced neurosurgeon using a Mayfield 3-pin head clamp to facilitate neuronavigation. The infusions of fentanyl and atracurium were discontinued at the time of graft harvesting from

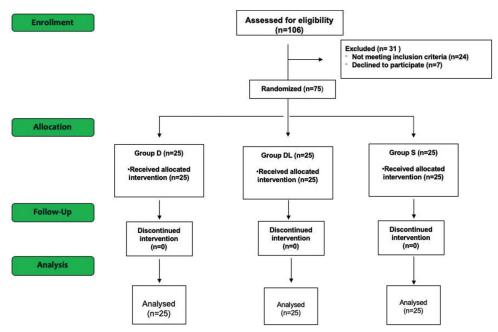

**Figure 1:** Consort flow chart describing the patient recruitment and randomization into groups, D: Dexmedetomidine, DL: Dexmedetomidine-Lignocaine and S: Control.

the thigh for packing the sphenoid defect. In addition, ondansetron (0.1 mg/kg) and paracetamol (15 mg/kg) were administered. Sevoflurane was discontinued at the end of the surgery following the final nasal packing. The Mayfield head pins were subsequently removed, and comprehensive oral suction was performed, including removing the throat pack. Patients were ventilated with 100% oxygen, and after the reversal of neuromuscular blockade, they were extubated once it was confirmed that they exhibited sufficient respiratory efforts and appropriate response to simple commands. Subsequently, patients were monitored in the intensive care unit for the following 24 hours.

#### Study protocol

Hemodynamic parameters, including heart rate (HR), systolic BP, diastolic BP, and mean BP (MBP), were monitored at various time points during anesthesia and surgery, denoted as follows: T0 (Baseline), T1 (post-nebulization), T2 (post-anesthesia induction), T3 (post-intubation), T4 (pre-nasal endoscope insertion), T5 (at endoscope insertion), T6 (before adrenaline pack placement), T7 (during adrenaline packing), T8 (during mucosal resection), T11 (after discontinuing fentanyl infusion), T12 (after stopping inhalational agent), T13 (after extubation), and T14 (30 min post-extubation).

In the event of MBP or HR > 20% of the baseline, additional intravenous bolus doses of fentanyl (50  $\mu$ g/bolus) were administered. If elevated BP or HR values persisted, additional intravenous boluses of propofol (30 mg/bolus)

and labetalol (5 mg/bolus) were given, and the sevoflurane MAC was increased up to 1. These boluses were repeated to maintain optimal hemodynamics (HR and BP within 20% of baseline). Intravenous mephentermine boluses (3 mg/bolus) were administered when BP < 20% of baseline, and atropine (0.6 mg) was prepared for administration if HR dropped below 40 beats/min. Total doses of fentanyl and propofol (during intubation and head clamping), fentanyl infusion, and additional amounts of propofol and fentanyl at different time points were documented. The use of labetalol, mephentermine, and sevoflurane MAC at various time points was also recorded. Emergence and extubation times were noted, as well as postoperative nausea and vomiting (PONV), pain, and the need for supplementary analgesia during the 24-hour postoperative period. The surgical field quality during the procedure was evaluated by surgeons using Formmer's scores, with a score of one considered excellent, one and two as acceptable, and three and above as indicative of unacceptable surgical conditions.

#### Statistical analysis

We conducted the statistical analysis using SPSS Inc., Chicago, IL, version 26.0. Continuous variables were presented as mean  $\pm$  standard deviation or median (interquartile range) for skewed data, while categorical data were described using frequency, ratio, and percentage (%). We employed one-way analysis of variance (ANOVA) and the Kruskal–Wallis test to compare continuous and categorical parameters between groups. ANOVA for repeated measures was used to compare continuous variables within the groups. P < 0.05 was considered statistically significant for intergroup comparisons.

The sample size was determined based on the available literature, specifically regarding Formmer's score from a prior study. In this study, the proportion of outcomes with Formmer's scores >3 in the control group was 53%, whereas in the treatment group, it was 16%.<sup>[38]</sup> To detect this difference in outcomes with a significance level of 5% and a power of 80%, a sample size of 25 patients per group was calculated. Consequently, the total sample size for our study was 75 patients.

## **RESULTS**

Overall, 106 patients were screened for eligibility; 24 did not meet the inclusion criteria, and seven declined participation. Other 75 patients who participated in the study were randomized into the S, D, and DL groups, comprising 25 patients in each group. All these patients completed the study [Figure 1]. There was no significant difference in patient demographics and baseline characteristics of the three groups [Table 1]. The S group exhibited a significantly higher HR than the D group at T4 to T 14-time points, and the DL group displayed an increased HR compared to the D group during various time frames of surgery [Table 2]. Nonetheless, these HR changes were not clinically significant, and none of the patients in any group experienced tachycardia or bradycardia [Table 2]. Although the baseline mean arterial pressure (MAP) and HR were comparable across all groups, the S group showed a significantly higher MAP than the D and DL groups during T5, T7, T8, T9, T12, and T13 time points [Table 2]. Moreover, a significant increase in MAP (>20% of baseline) was noted in the S group after adrenaline packing and mucosal resection, which was absent in the other two groups (P < 0.01) [Table 2].

The S group, compared to the D and DL groups, required additional doses of fentanyl to attenuate the stress responses during endoscope insertion (T5), adrenaline packing (T7), and mucosal resection (T8) [Table 3]. Median fentanyl use during these time frames was significantly higher in the S group (P < 0.001). Moreover, the DL group had a higher median fentanyl use at the T8 time point (P < 0.01) as compared to group D. Median propofol use was significantly higher in the S group compared to the D group (P = 0.007) [Table 3]. The median use of labetalol was significantly higher in the S group than in the D and DL groups at the T7 time point [Table 4]. In addition, the D group had a significantly lower median use of labetalol compared to the DL and S groups during the extubation time point (P = 0.012). Furthermore, the total dose of labetalol used throughout the surgery was significantly higher in the S group than in the D group (P = 0.007), although there was no significant difference in the use of mephentermine.

The S group required a significantly higher MAC to maintain optimal hemodynamics than the D group from endoscopic insertion until tumor resection (T5 to T10) (P < 0.01). Moreover, a higher MAC of sevoflurane was needed in the S group compared to the DL group during the T8 and T9 time frames. The DL group required a significantly higher MAC from T5 to T8 than the D group [Figure 2]. The total fentanyl used during the entire intraoperative period was found to be considerably lower in the D group as compared to the DL and S groups (P < 0.01). In addition, the total intraoperative use of propofol and the induction dose of propofol was significantly lower in the D and DL groups compared to the S group (P = 0.000) [Table 4].

In the D group, 16 patients (64%) achieved a grade one Formmer score, as compared to two patients (8%) in the DL group and none in the S group, which was statistically significant (P = 0.000). A combination of grade 1 and grade 2 Formmer scores considered an acceptable surgical field was observed in all patients (100%) in the D group versus 22 patients (88%) in the DL group versus 16 patients (64%) in the S group. Formmer scores of >3, indicating a

| Table 1. Comparison of demographic data, patient characteristics, tunior characteristics, and surgery duration between the studied groups. |                |                |                |         |  |
|--|----------------|----------------|----------------|---------|--|
| Patient demographics   | Group S        | Group D        | Group DL       | P-value |  |
| Age (years)  | 46.24 (±12.38) | 46.08 (±12.07) | 44.40 (±11.14) | 0.832   |  |
| Weight (kg)  | 65.80 (±11.31) | 73.16 (±13.90) | 70.76 (±12.23) | 0.113   |  |
| Sex (male/female)  | 12/13          | 11/14          | 11/14          | 0.948   |  |
| ASA I/ASA II   | 16/9           | 16/9           | 12/13          | 0.420   |  |
| Hypertension (yes/no)  | 6/19           | 7/18           | 8/17           | 0.82    |  |
| Diabetes (yes/no)  | 5/20           | 3/22           | 7/18           | 0.368   |  |
| Hypothyroidism (yes/no)  | 7/18           | 11/14          | 7/18           | 0.383   |  |
| Hypocortisolism (yes/no)   | 6/19           | 6/19           | 7/18           | 0.932   |  |
| Diagnosis (NFPT/acromegaly/cushings/prolactinoma)  | 20/1/1/3       | 17/2/3/3       | 16/1/1/7       | 0.537   |  |
| Duration of surgery (min)  | 226.8 (±18.19) | 229.2 (±17.78) | 231.2 (±23.50) | 0.739   |  |

Table 1: Comparison of demographic data patient characteristics tumor characteristics and surgery duration between the studied groups

Data expressed as mean (SD) or absolute numbers. D: Dexmedetomidine, DL: Dexmedetomidine-lignocaine, S: Control, ASA: American society of anesthesiologist, NFPT: Non-functional pituitary tumor, SD: Standard deviation

| Table 2: The comparison of HR and mean blood pressure at different time frames among study groups. |                                |                                  |                                |                |   |                                 |                               |                |
|--|--------------------------------|----------------------------------|--------------------------------|----------------|---|---------------------------------|-------------------------------|----------------|
| Stages   | HR in beats/min (mean±SD)      |                                  |                                |                | Mean arterial pressure in mm Hg (mean±SD) |                                 |                               |                |
|  | Group S<br>( <i>n</i> =25)     | Group D<br>( <i>n</i> =25)       | Group DL<br>(n=25)             | Р              | Group S<br>( <i>n</i> =25)                | Group D<br>( <i>n</i> =25)      | Group DL<br>(n=25)            | Р              |
| T0 (Baseline)<br>T1 (Post<br>nebulization)   | 76.08 (±4.88)<br>73.96 (±4.33) | 77.6 (±8.87)<br>71.64 (±8.39)    | 76.28 (±8.34)<br>70.72± (7.27) | 0.744<br>0.237 | 93.63±6.98<br>94.38±6.24                  | 96.51±6.1<br>93.11±6.03         | 93.65±8.86<br>90.19±8.2       | 0.294<br>0.095 |
| T2 (Anesthesia<br>induction)   | 66.8 (±3.87)                   | 68.76 (±7.17)                    | 66.8± (6.91)                   | 0.436          | 87.09±5.26                                | 89.74±5.32                      | 86.89±7.17                    | 0.178          |
| T3 (Intubation)  | 78.16 (±6.79)                  | $72.92 (\pm 7.2)^{\Omega\Omega}$ | 74.44± (6.23)                  | 0.023*         | 96.37±5.96                                | $93.49 {\pm} 5.02$              | $91.52 \pm 7.54^{\circ}$      | 0.027*         |
| T4 (Pre endoscope insertion)   | 70.64 (±4.29)                  | 70.52 (±6.92)                    | 69.72± (4.61)                  | 0.808          | 90.46±5.04                                | 91.63±3.79                      | 88.84±7.4                     | 0.217          |
| T5 (Endoscope insertion)   | 79.64 (±6.84)                  | 77.56 (±7.29)                    | 83.52 (±7.72)##                | 0.017*         | 106.69±6.63                               | 98.96±4.32 <sup>Ω</sup>         | 101.9±10.59 <sup>Φ</sup>      | 0.003**        |
| T6 (Pre adrenaline pack)   | 79.32 (±2.98)                  | 76.2 (±6.26) <sup>Ω</sup>        | 78.96 (±5.79)                  | 0.076          | 103.37±7.08                               | 96.88±4.57 <sup>ΩΩ</sup>        | 97.56±9.5 <sup>ΦΦ</sup>       | 0.004**        |
| T7 (Adrenaline pack)   | 90.88 (±4.65)                  | 85.0 (±7.21) <sup>ΩΩ</sup>       | 89.44 (±7.13)#                 | 0.005**        | 116.4±5.15                                | 107.58±6.32 <sup>Ω</sup>        | $107.88 \pm 10.07^{\Phi\Phi}$ | 0.000**        |
| T8 (Mucosal resection)   | 89.4 (±4.57)                   | 81.32 (±6.71) <sup>ΩΩ</sup>      | 87.08 (±6.89)##                | 0.01*          | 115.87±5.94                               | 103.72±5.66 <sup>Ω</sup>        | 107.24±9.56 <sup>ΦΦ</sup>     | 0.000**        |
| T9 (Sphenoid<br>drilling)  | 80.6 (±3.8)                    | 76.08 (±5.92) <sup>ΩΩ</sup>      | 79.0 (±5.02)#                  | 0.007**        | 105.21±5.88                               | 97.68±4.37 <sup>Ω</sup>         | 99.84±8.93 <sup>ΦΦ</sup>      | 0.001**        |
| T10 (Tumour resection)   | 72.88 (±3.47)                  | 70.76 (±5.48)                    | 74.64 (±4.58)##                | 0.015*         | 95.34±5.45                                | 92.92±4.31                      | 92.68±7.73                    | 0.229          |
| T11 (Fentanyl infusion cessation)  | 75.72 (±5.04)                  | 74.76 (±5.06)                    | 78.28 (±4.58)##                | 0.037*         | 98.88±4.8                                 | 95.68±4.63                      | 94.96±7.75                    | 0.050          |
| T12 (Sevoflurane cessation)  | 80.64 (±4.42)                  | 77.72 (±5.18) <sup>Ω</sup>       | 81.8 (±5.13)##                 | 0.014*         | 102.01±4.87                               | 97.54±5.01 <sup>Ω</sup>         | 97.24±7.72 <sup>ΦΦ</sup>      | 0.010*         |
| T13 (Extubation)   | 85.4 (±4.28)                   | 82.4 (±6.19)                     | 86.64 (±5.35)##                | 0.019*         | $104.88 \pm 4.91$                         | $99.45 \pm 5.14^{\Omega\Omega}$ | $100.2 \pm 7.54^{\circ}$      | 0.004**        |
| T14 (1 h post<br>extubation)   | 75.64 (±3.41)                  | 72.64 (±5.1) <sup>Ω</sup>        | 75.96 (±4.5)##                 | 0.017*         | 95.38±4.03                                | 93.32±4.87                      | 92.92±7.21                    | 0.248          |

\*P<0.05 b/w C, D and DL \*\*P<0.01 b/w C, D and DL,  $^{\Omega}P$ <0.05 b/w C and D,  $^{\Omega\Omega}P$ <0.01 b/w C and D,  $^{\Phi}P$ <0.05 b/w C and DL,  $^{\Phi}P$ <0.01 b/w C and DL,  $^{\#}P$ <0.05 b/w D and DL,  $^{\#}P$ <0.05 b/w D and DL. D: Dexmedetomidine, DL: Dexmedetomidine-lignocaine, S: Control, HR: Heart rate, SD: Standard deviation

| Table 3: Comparison of various additional | l intravenous medications used at | t different time frames ar | nong study groups. |
|---|-----------------------------------|----------------------------|--------------------|
|   |                                   |                            |                    |

| Group S     | Group D   | Group DL  | P-value  |
|-------------|---|---|--|
| 50 (25-50)  | $0 (0-0)^{\Omega\Omega}$  | $0 (0-50)^{\Phi}$   | <0.001**   |
| 75 (50-100) | $50 \ (0-50)^{\Omega\Omega}$  | $50 (50-50)^{\Phi\Phi}$   | < 0.001**  |
| 50 (50-100) | $0 (0-0)^{\Omega\Omega}$  | 50 (50-50) <sup>Φ##</sup>   | < 0.001**  |
| 0 (0-30)    | $0 (0-0)^{\Omega\Omega}$  | 0 (0-30)  | 0.007**  |
| 0 (0-30)    | 0 (0-0)   | 0 (0-0)   | 0.065  |
| 5 (0-5)     | $0 (0-0)^{\Omega\Omega}$  | $0 \ (0-0)^{\Phi}$  | 0.002**  |
| 0 (0-5)     | 0 (0-0)   | 5 (0-5)   | 0.057  |
| 10 (5-15)   | $0 (0-10)^{\Omega\Omega}$   | 10 (5-10)   | 0.007**  |
| 5 (5-10)    | 5 (0-5) <sup>Ω</sup>  | 5 (5–5)   | 0.012*   |
| 3 (3-6)     | 3 (0-6)   | 3 (3-6)   | 0.229  |
|             | 50 (25-50) 75 (50-100) 50 (50-100) 0 (0-30) 0 (0-30) 5 (0-5) 0 (0-5) 10 (5-15) 5 (5-10) | $\begin{array}{c cccc} 50 & (25-50) & 0 & (0-0)^{\Omega\Omega} \\ \hline 50 & (25-50) & 50 & (0-50)^{\Omega\Omega} \\ \hline 75 & (50-100) & 50 & (0-0)^{\Omega\Omega} \\ \hline 50 & (50-100) & 0 & (0-0)^{\Omega\Omega} \\ \hline 0 & (0-30) & 0 & (0-0)^{\Omega\Omega} \\ \hline 0 & (0-30) & 0 & (0-0)^{\Omega\Omega} \\ \hline 5 & (0-5) & 0 & (0-0)^{\Omega\Omega} \\ \hline 0 & (0-5) & 0 & (0-0) \\ \hline 10 & (5-15) & 0 & (0-10)^{\Omega\Omega} \\ \hline 5 & (5-10) & 5 & (0-5)^{\Omega} \end{array}$ | $\begin{array}{c ccccc} & & & & & & & & & & & & & & & & &$ |

Data expressed as median (IQR). \*P<0.05 b/w C, D and DL, \*\*P<0.01 b/w C, D and DL,  $^{\circ P}$ <0.05 b/w C and D,  $^{\Omega \Omega}P$ <0.01 b/w C and D,  $^{\Phi}P$ <0.05 b/w C and DL,  $^{\phi}P$ <0.01 b/w C and DL,  $^{\phi}P$ <0.01 b/w C and DL,  $^{\phi}P$ <0.05 b/w D and DL,  $^{\pm P}$ <0.01 b/w D and DL. D: Dexmedetomidine, DL: Dexmedetomidine-lignocaine, S: Control, IQR: Interquartile range

compromised surgical field, were found to be significantly higher in groups S and DL, with nine patients (32%) in the

S group, three patients (12%) in the DL group, and none in the D group [Table 4]. Patients in the D group experienced

| Table 4: Comparison of the surgical field, total intravenous anesthetics used, and recovery characteristics among study groups. |                |                                |                                   |         |  |
|---|----------------|--------------------------------|-----------------------------------|---------|--|
|   | Group S        | Group D                        | Group DL                          | P-value |  |
| Formmer's surgical field score  |                |                                |                                   |         |  |
| 1 (Excellent surgical condition) ( <i>n</i> )   | 0              | $16^{\Omega\Omega}$            | 2##                               | 0.000** |  |
| 2 (Good surgical condition) $(n)$   | 16             | 9                              | 20##                              | 0.006** |  |
| >3 (Poor surgical condition) ( <i>n</i> )   | 9              | $0^{\Omega\Omega}$             | $3^{\Phi}$                        | 0.002** |  |
| 1 and 2 (Surgically accepted) ( <i>n</i> )  | 16             | $25^{\Omega\Omega}$            | $22^{\Phi}$                       | 0.002** |  |
| Total intravenous anesthetic used   |                |                                |                                   |         |  |
| Total fentanyl ((µg/kg)   | 10.41±1.49     | $7.67 \pm 0.76^{\Omega\Omega}$ | 9.01±0.6 <sup>Φ##</sup>           | 0.000** |  |
| Total propofol (mg/kg)  | 2.21±0.28      | $1.45 \pm 0.19^{\Omega\Omega}$ | $1.57 \pm 0.37^{\oplus}$          | 0.000** |  |
| Propofol (during induction) (mg/kg)   | $1.8 \pm 0.17$ | $1.37 \pm 0.10^{\Omega\Omega}$ | $1.28 \pm 0.21^{\oplus}$          | 0.000** |  |
| Recovery characteristics  |                |                                |                                   |         |  |
| Emergence time  | 16.4±1.38      | 11.24±1.39 <sup>ΩΩ</sup>       | $13.72 \pm 1.2^{\Phi \Phi \# \#}$ | 0.000** |  |
| Extubation time   | 17.8±1.32      | 12.5±1.3 <sup>ΩΩ</sup>         | 14.88±1.33 <sup>ΦΦ##</sup>        | 0.000** |  |
| PONV (Yes/no)   | 10/15          | 5/20                           | 6/19                              | 0.249   |  |
| Rescue analgesics (Yes/no)  | 4/21           | 3/22                           | 3/22                              | 0.891   |  |

Data expressed as absolute numbers or mean (SD). \*\*P<0.01 b/w C, D and DL,  $^{\Omega}P$ <0.05 b/w C and D,  $^{\Omega}P$ <0.01 b/w C and D,  $^{\Phi}P$ <0.05 b/w C and DL,  $^{\Phi}P$ <0.01 b/w C and DL,  $^{P}P$ <0.01 b/w D and DL,  $^{\pm}P$ <0.01 b/w D and DL. PONV: Postoperative nausea and vomiting, D: Dexmedetomidine, DL: Dexmedetomidine-lignocaine, S: Control, SD: Standard deviation

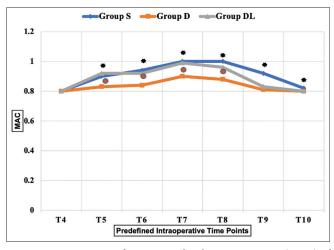

significant early emergence and extubation compared to the DL and S groups (P = 0.000). No significant differences were observed in the onset of PONV or the requirement for rescue analgesics among the three groups [Table 4].

# DISCUSSION

Our study marks the first attempt to assess the impact of nebulized dexmedetomidine, either alone or in combination with lignocaine, on the surgical field, hemodynamic stability, and anesthetic requirements in TNTSS. We discovered that pre-anesthesia nebulization of dexmedetomidine or its combination with lignocaine in TNTSS patients resulted in several favorable outcomes compared to saline nebulization. These outcomes included optimal intraoperative hemodynamic parameters, improved surgical conditions, reduced anesthetic requirements, and facilitated early emergence and extubation.

One of the distinctive challenges in endoscopic TNTSS, compared to endoscopic nasal surgeries, is the need to maintain sufficient cerebral blood flow (CBF) and ensure early emergence for neurological assessment. Induced hypotension, often used to minimize bleeding in endoscopic nasal surgery, can jeopardize CBF in TNTSS.<sup>[12]</sup> The use of additional anesthetics to mitigate intraoperative hemodynamic disturbances can delay emergence and lead to residual effects, which can be problematic in the postoperative period. Various regional anesthetic techniques described for TNTSS to blunt stress responses are associated with complications.<sup>[32]</sup> While topical and intravenous lignocaine are known to provide an optimal surgical field and blunt hemodynamic stress responses, their impact on reducing anesthetic requirements is debatable.<sup>[17,26,28]</sup>

Dexmedetomidine has been safely used as an adjuvant in central neuraxial and peripheral nerve blocks, with substantial bioavailability when absorbed through the nasal and buccal mucosa.<sup>[6,8,9,16]</sup> Intravenous and intranasal cotton-soaked dexmedetomidine have been found to achieve optimal surgical fields and reduce anesthetic requirements in TNTSS.<sup>[12,15]</sup> Recently, nebulization has emerged as a novel route for dexmedetomidine administration, safely used for various purposes in different medical settings.<sup>[2,11,24,39]</sup> Furthermore, combinations of nebulized lignocaine and dexmedetomidine have been demonstrated as effective in procedures related to airway anesthesia.<sup>[13,14,23,34,37]</sup> Our study demonstrates that nebulized dexmedetomidine (1.5  $\mu$ g/kg) and its combination with lignocaine effectively mitigated the intubation response in TNTSS, similar to previous studies involving intravenous dexmedetomidine in TNTSS.<sup>[12,25,29]</sup>

The patients in the control group experienced a significant increase in MAP from the baseline during adrenaline packing and mucosal resection, necessitating higher sevoflurane MAC, additional doses of fentanyl, propofol, and labetalol to maintain stable hemodynamics. However, patients who received nebulized dexmedetomidine alone or in combination with lignocaine maintained stable hemodynamics throughout the surgery. In addition, the total requirement of fentanyl, propofol, and sevoflurane was significantly lower in these groups as compared to the control group. The sympatholytic properties of dexmedetomidine could have blunted the response to noxious stimuli during various surgical stages, resulting in a significantly reduced requirement for anesthetics.<sup>[12,20,35,36]</sup> Our findings align with the previous studies involving intravenous dexmedetomidine in TNTSS, leading to early emergence and extubation.<sup>[7,12]</sup>

In our study, patients in the dexmedetomidine groups had optimal surgical fields, with a substantial percentage of patients having excellent Formmers grades. In contrast, many patients in the control group experienced poor surgical conditions. Dexmedetomidine's ability to attenuate stressinduced hypertension also aided in minimizing surgical field bleeding, resulting in better operating conditions.<sup>[1,18,31,36]</sup> The use of intravenous dexmedetomidine in TNTSS has been associated with hypotension and bradycardia, necessitating the use of atropine in one study.<sup>[35]</sup> In addition, another study reported prolonged hypotension for up to 30 min following administering an intravenous dexmedetomidine loading dose before anesthesia induction.<sup>[7]</sup> This type of hypotensive response may not be well-tolerated, particularly in specific subsets of TNTSS patients, such as those with pre-existing cardiac conditions like Cushing's and Acromegaly, where cardiac compromise is a concern. In our study, the control group necessitated significantly higher doses of labetalol and anesthetics to achieve stable hemodynamics. Moreover, there was no significant difference regarding the need for vasopressor therapy between the dexmedetomidine and the control group, indicating the better hemodynamic profile offered by nebulized dexmedetomidine. Therefore, our study on nebulized dexmedetomidine, which achieves similar effects to intravenous dexmedetomidine but without hemodynamic perturbations, could offer a distinct advantage in this particular context.

Intravenous dexmedetomidine during TNTSS has been associated with a lower incidence of PONV and reduced need for postoperative rescue analgesics.<sup>[7,12]</sup> However, in our study, there were no differences in the incidence of PONV or the requirement for postoperative analgesics among the groups. The relatively prolonged duration of surgery and variations in bioavailability in the nebulized route compared to the intravenous route could account for our results.<sup>[6,16]</sup>

Our findings indicate that the D group outperformed the DL group in terms of stable hemodynamic profile, providing an excellent surgical field with reduced anesthetic requirement and emergence time. This difference may be attributed to the altered behavior of nebulized particles of the two compatible drug preparations, which may differ from the properties of individually nebulized drug preparation particles.[19,30] The particle size of the nebulized mixture of dexmedetomidine and lignocaine may vary when compared to nebulized dexmedetomidine particles alone, leading to differences in their deposition across the nasal and respiratory mucosa. The pH and pKa of the nebulized mixture of dexmedetomidine and lignocaine would be altered compared to nebulized dexmedetomidine particles alone, making it less favorable for absorption across the nasal mucosa.<sup>[10,30]</sup> Several other factors also influence the drug absorption across the nasal mucosa, including particle size (particles larger than ten µg tend to deposit in the nose, while those smaller than five mcg may reach the lungs), pH/pKa (each drug has a specific value for effective absorption), and molecular weight (inversely proportional to absorption).<sup>[10,19,30]</sup> In addition, the type of compressor used in the nebulizer is known to produce particles of varied sizes.<sup>[19,30]</sup> Consequently, we hypothesize that lignocaine, when mixed with dexmedetomidine for nebulization, could reduce the availability and absorption of dexmedetomidine across the nasal mucosa compared to dexmedetomidine alone, resulting in the superior performance of dexmedetomidine alone in nebulization.

#### Limitations

While most of the cases were operated on by the same surgeon, a small number were operated on by other surgeons with more than five years of experience in TNTSS. We included patients with a good ASA grade and normal cardiac function, and further studies including higher ASA grade patients with borderline cardiac function will help confirm the advantages described in our research over intravenous dexmedetomidine in TNTSS. In our study, lignocaine and dexmedetomidine were mixed and nebulized to save time. Nebulizing lignocaine and dexmedetomidine separately might yield different results when comparing the dexmedetomidine alone and combination groups.

# CONCLUSION

Administering nebulized dexmedetomidine at a dose of  $1.5 \mu g/kg$ , both alone and in combination with lignocaine, ensured stable hemodynamics and favorable surgical conditions during TNTSS surgery. In addition, it reduced the

need for anesthetics and promoted a prompt and seamless emergence from anesthesia in this group of patients. Notably, nebulized dexmedetomidine outperformed its combination with nebulized lignocaine in achieving excellent surgical conditions, reducing the need for anesthetics, and facilitating early post-anesthesia recovery.

# Ethical approval

The author(s) declare that they have taken the ethical approval from IEC - SCT/IEC/1720/SEPTEMBER/ 2021.

# Declaration of patient consent

The authors certify that they have obtained all appropriate patient consent.

# Financial support and sponsorship

Nil.

# **Conflicts of interest**

There are no conflicts of interest.

# Use of artificial intelligence (AI)-assisted technology for manuscript preparation

The authors confirm that there was no use of artificial intelligence (AI)-assisted technology for assisting in the writing or editing of the manuscript and no images were manipulated using AI.

# REFERENCES

- 1. Abdallah MY, Khafagy YW, AbdAllah MY. Efficacy of dexmedetomidine versus propofol in patients undergoing endoscopic transnasal transsphenoidal pituitary tumor resection. Anesth Essays Res 2021;15:368-74.
- 2. Abdel-Ghaffar HS, Kamal SM, El Sherif FA, Mohamed SA. Comparison of nebulised dexmedetomidine, ketamine, or midazolam for premedication in preschool children undergoing bone marrow biopsy. Br J Anaesth 2018;121:445-52.
- 3. Afonso J, Reis F. Dexmedetomidine: Current role in anesthesia and intensive care. Rev Bras Anestesiol 2012;62:118-33.
- 4. Ali Z, Prabhakar H, Bithal PK, Dash HH. Bispectral indexguided administration of anesthesia for transsphenoidal resection of pituitary tumors: A comparison of 3 anesthetic techniques. J Neurosurg Anesthesiol 2009;21:10-5.
- Altermatt FR, Bugedo DA, Delfino AE, Solari S, Guerra I, Muñoz HR, *et al.* Evaluation of the effect of intravenous lidocaine on propofol requirements during total intravenous anaesthesia as measured by bispectral index. Br J Anaesth 2012;108:979-83.
- 6. Anttila M, Penttilä J, Helminen A, Vuorilehto L, Scheinin H. Bioavailability of dexmedetomidine after extravascular doses in healthy subjects. Br J Clin Pharmacol 2003;56:691-3.

- Bala R, Chaturvedi A, Pandia MP, Bithal PK. Intraoperative dexmedetomidine maintains hemodynamic stability and hastens postoperative recovery in patients undergoing transsphenoidal pituitary surgery. J Neurosci Rural Pract 2019;10:599-605.
- Bharti N, Praveen R, Bala I. A dose-response study of caudal dexmedetomidine with ropivacaine in pediatric day care patients undergoing lower abdominal and perineal surgeries: A randomized controlled trial. Paediatr Anaesth 2014;24:1158-63.
- 9. Bharti N, Sardana DK, Bala I. The analgesic efficacy of dexmedetomidine as an adjunct to local anesthetics in supraclavicular brachial plexus block: A randomized controlled trial. Anesth Analg 2015;121:1655-60.
- 10. Dehghan MH, Gaikwad VM, Dandge B. Nasal absorption of drugs-barriers and solutions. Res J Pharm Tech 2009;2:634-41.
- 11. Geetha K, Padhy S, Karishma K. Comparison of single-shot nebuliser protocol between dexmedetomidine and ketamine in children undergoing magnetic resonance imaging. J Perioper Pract 2022;32:346-53.
- 12. Gopalakrishna KN, Dash PK, Chatterjee N, Easwer HV, Ganesamoorthi A. Dexmedetomidine as an anesthetic adjuvant in patients undergoing transsphenoidal resection of pituitary tumor. J Neurosurg Anesthesiol 2015;27:209-15.
- Groeben H, Mitzner W, Brown RH. Effects of the alpha2-adrenoceptor agonist dexmedetomidine on bronchoconstriction in dogs. Anesthesiology 2004;100:359-63.
- Gu W, Xu M, Lu H, Huang Q, Wu J. Nebulized dexmedetomidine-lidocaine inhalation as a premedication for flexible bronchoscopy: A randomized trial. J Thorac Dis 2019;11:4663-70.
- 15. Hrishi PA, Ruby K, Nair P. A novel use of a novel drug: Preoperative nasal preparation with dexmedetomidine fortransnasal transsphenoidal neurosurgery approach in skull base neurosurgery. Indian J Neurosurg 2017;6:170-5.
- 16. Iirola T, Vilo S, Manner T, Aantaa R, Lahtinen M, Scheinin M, *et al.* Bioavailability of dexmedetomidine after intranasal administration. Eur J Clin Pharmacol 2011;67:825-31.
- 17. Jain D, Bhagat H, Jain D. Effect of intravenous lignocaine infusion on the quality of emergence in patients undergoing transsphenoidal resection of pituitary tumors-a prospective, randomized controlled trial. Surg Neurol Int 2020;11:154.
- 18. Jan S, Ali Z, Nisar Y, Naqash IA, Zahoor SA, Langoo SA, et al. A comparison of dexmedetomidine and clonidine in attenuating the hemodynamic responses at various surgical stages in patients undergoing elective transnasal transsphenoidal resection of pituitary tumors. Anesth Essays Res 2017;11:1079-83.
- 19. Kamin W, Schwabe A, Krämer I. Inhalation solutions: Which one are allowed to be mixed? Physico-chemical compatibility of drug solutions in nebulizers. J Cyst Fibros 2006;5:205-13.
- 20. Kang R, Jeong JS, Ko JS, Lee SY, Lee JH, Choi SJ, et al. Intraoperative dexmedetomidine attenuates norepinephrine levels in patients undergoing transsphenoidal surgery: A randomized, placebo-controlled trial. BMC Anesthesiol 2020;20:100.
- 21. Khan ZP, Ferguson CN, Jones RM. Alpha-2 and imidazoline receptor agonists. Their pharmacology and therapeutic role. Anaesthesia 1999;54:146-65.

- 22. Konay AS, Williams A, Chacko AG, Singh G. A prospective randomized trial comparing topical intranasal lidocaine and levobupivacaine in patients undergoing endoscopic binostril transnasal transphenoidal resection of pituitary tumors. J Neurosurg Anesthesiol 2021;33:51-7.
- 23. Kumar A, Kumar P, Sinha C, Kumar A, Kumar R, Kumar A. Dexmedetomidine nebulization as adjuvant to lignocaine during awake flexible fiberoptic intubation. Saudi J Anaesth 2019;13:152-3.
- 24. Kumar NR, Jonnavithula N, Padhy S, Sanapala V, Naik VV. Evaluation of nebulised dexmedetomidine in blunting haemodynamic response to intubation: A prospective randomised study. Indian J Anaesth 2020;64:874-9.
- 25. Mathew PJ, Jain A, Wig J, Mukherjee KK, Gupta A. Randomized controlled trial of intravenous dexmedetomidine for control of hemodynamics, surgical bleeding, and recovery profile during transsphenoidal pituitary surgery. J Neuroanaesth Crit Care 2020;7:10.
- 26. Mishra P, Kaushik M, Dehadaray A, Qadri H, Raichurkar A, Seth T. Preparation of nose for nasal endoscopy: Cotton pledget packing versus topical spray. A prospective randomized blinded study. Eur Arch Otorhinolaryngol 2013;270:117-21.
- 27. Misra S, Behera BK, Mitra JK, Sahoo AK, Jena SS, Srinivasan A. Effect of preoperative dexmedetomidine nebulization on the hemodynamic response to laryngoscopy and intubation: A randomized control trial. Korean J Anesthesiol 2021;74:150-7.
- 28. Moeen SM, Mandour AM, Soliman OM, Osman MM. Effect of lidocaine infusion on intraoperative bleeding during functional endoscopic sinus surgery: A randomized controlled trial. Minerva Anestesiol 2022;88:901-9.
- 29. Niyogi S, Biswas A, Chakraborty I, Chakraborty S, Acharjee A. Attenuation of haemodynamic responses to laryngoscopy and endotracheal intubation with dexmedetomidine: A comparison between intravenous and intranasal route. Indian J Anaesth 2019;63:915-23.
- O'Callaghan C, Barry PW. The science of nebulised drug delivery. Thorax 1997;52(Suppl 2):S31-44.
- Salimi A, Sharifi G, Bahrani H, Mohajerani SA, Jafari A, Safari F, *et al.* Dexmedetomidine could enhance surgical satisfaction in trans-sphenoidal resection of pituitary adenoma. J Neurosurg Sci 2017;61:46-52.

- 32. Sawka AM, Aniszewski JP, Young WF Jr., Nippoldt TB, Yanez P, Ebersold MJ. Tension pneumocranium, a rare complication of transsphenoidal pituitary surgery: Mayo clinic experience 1976-1998. J Clin Endocrinol Metab 1999;84:4731-4.
- 33. Sharma BS, Sawarkar DP, Suri A. Endoscopic pituitary surgery: Techniques, tips and tricks, nuances, and complication avoidance. Neurol India 2016;64:724-36.
- 34. Sharma GK, Verma SP. Is nebulized lidocaine adequate topical anesthesia for diagnostic transnasal tracheoscopy? Ann Otol Rhinol Laryngol 2015;124:545-9.
- 35. Soliman R, Fouad E. The effects of dexmedetomidine and magnesium sulphate in adult patients undergoing endoscopic transnasal transsphenoidal resection of pituitary adenoma: A double-blind randomised study. Indian J Anaesth 2017;61:410-7.
- 36. Sonbol AM, Ahmed SG. Comparative evaluation of dexmedetomidine versus magnesium sulphate on the adequacy of hypotensive anesthesia and postoperative recovery for patients undergoing endoscopic transnasal transphenoidal pituitary tumor resection. Egypt J Hosp Med 2022;86:59-65.
- 37. Sriramka B, Warsi ZH, Sahoo J. Effects of adding dexmedetomidine to nebulized lidocaine on control of hemodynamic responses to laryngoscopy and intubation: A randomized clinical trial. J Anaesthesiol Clin Pharmacol 2023;39:11-7.
- Tang C, Huang X, Kang F, Chai X, Wang S, Yin G, et al. Intranasal dexmedetomidine on stress hormones, inflammatory markers, and postoperative analgesia after functional endoscopic sinus surgery. Mediators Inflamm 2015;2015:939431.
- 39. Zanaty OM, El Metainy SA. A comparative evaluation of nebulized dexmedetomidine, nebulized ketamine, and their combination as premedication for outpatient pediatric dental surgery. Anesth Analg 2015;121:167-71.

How to cite this article: Praveen R, Sethuraman M, Vimala S, Prathapadas U, Hrishi AP, Nair P, *et al.* A prospective-randomized placebocontrolled trial comparing the effects of nebulized dexmedetomidine v/s dexmedetomidine-lignocaine mixture on intraoperative hemodynamics and surgical field quality in patients undergoing endoscopic transnasal transsphenoidal pituitary tumor surgery. Surg Neurol Int. 2023;14:431. doi: 10.25259/SNI\_828\_2023

#### Disclaimer

The views and opinions expressed in this article are those of the authors and do not necessarily reflect the official policy or position of the Journal or its management. The information contained in this article should not be considered to be medical advice; patients should consult their own physicians for advice as to their specific medical needs.