www.surgicalneurologyint.com



Surgical Neurology International

Editor-in-Chief: Nancy E. Epstein, MD, Professor of Clinical Neurosurgery, School of Medicine, State U. of NY at Stony Brook.

SNI: Neurovascular

**Editor** Kazuhiro Hongo, MD Shinshu University, Matsumoto, Japan



Case Report Traumatic arteriovenous fistula of the middle meningeal artery treated with selective coil embolization: A case report

Ryo Aiura<sup>®</sup>, Eisuke Hirose, Marina Hirato<sup>®</sup>, Arisa Umesaki, Sadayoshi Nakayama, Tomoyuki Tsumoto

Department of Neurosurgery, Showa University Fujigaoka Hospital, Yokohama, Japan.

E-mail: \*Ryo Aiura - ryo.aiura@med.showa-u.ac.jp; Eisuke Hirose - heisuke0327@gmail.com; Marina Hirato - marihira@med.showa-u.ac.jp; Arisa Umesaki - aumesaki79@gmail.com; Sadayoshi Nakayama - sadanakayama@hotmail.co.jp; Tomoyuki Tsumoto - tsumoto1029@gmail.com



\***Corresponding author:** Ryo Aiura, Department of Neurosurgery, Showa University Fujigaoka Hospital, Yokohama, Japan.

ryo.aiura@med.showa-u.ac.jp

Received: 06 January 2024 Accepted: 27 January 2024 Published: 16 February 2024

**DOI** 10.25259/SNI\_19\_2024

**Quick Response Code:** 



## ABSTRACT

**Background:** Dural arteriovenous fistulas (AVFs) are reportedly induced by trauma. We report a rare case of traumatic AVF with a direct shunt from the middle meningeal artery (MMA) to the middle meningeal vein (MMV) and multiple drainage routes after head trauma. The patient was effectively treated with selective coil embolization alone without liquid embolic material.

**Case Description:** A 56-year-old woman was admitted to the emergency department with mild disturbance of consciousness caused by a head contusion after alcohol consumption. She exhibited impaired consciousness with a Glasgow coma scale score of 14 (E4V4M6), complained of headache, and presented with a hemorrhage in the left ear. Computed tomography suggested a skull fracture and cerebral hemorrhage. Magnetic resonance imaging conducted on the 4<sup>th</sup> day after the injury indicated shunt disease with a feeder in the right MMA. Cerebral angiography on the 7<sup>th</sup> day suggested a direct shunt from the right MMA to the MMV aligned with the temporal bone fracture line, with multiple drainage route perfusion. Coil embolization was performed on the 14<sup>th</sup> day to occlude the shunt point selectively. In the final image, the MMA was absent, and the MMV, superior sagittal sinus, or pterygoid plexus was not visible through the shunt. Her symptoms improved, and she was discharged on the 20<sup>th</sup> day and did not exhibit recurrence at the 1-year follow-up.

**Conclusion:** AVF with a direct shunt from the MMA to MMV after head trauma can be effectively and safely treated with coil embolization alone, despite the need for long-term postoperative follow-up.

Keywords: Middle meningeal artery, Middle meningeal vein, Selective coil embolization, Temporal bone fracture, Traumatic arteriovenous fistula

# INTRODUCTION

Dural arteriovenous fistulas (dAVFs) are reported to be induced by trauma, frequently having severe neurologic consequences, including hemorrhage, intracranial hypertension, focal deficits, and seizures. Posttraumatic dAVFs of the middle meningeal artery (MMA) are rare.<sup>[2,11]</sup> Here, we report a rare case of a traumatic arteriovenous fistula (AVF) with a direct shunt from the MMA to the middle meningeal vein (MMV) and multiple drainage routes after head

This is an open-access article distributed under the terms of the Creative Commons Attribution-Non Commercial-Share Alike 4.0 License, which allows others to remix, transform, and build upon the work non-commercially, as long as the author is credited and the new creations are licensed under the identical terms. ©2024 Published by Scientific Scholar on behalf of Surgical Neurology International

trauma. The patient was effectively treated with selective coil embolization alone without the need for liquid embolic material.

## **CASE PRESENTATION**

A 56-year-old woman fell and hit her head after consuming alcohol. She was brought to the emergency room due to a mild disturbance of consciousness. On arrival, she exhibited impaired consciousness with a Glasgow coma scale score of 14 (E4V4M6), complained of headache, and presented with hemorrhage in the left ear. Computed tomography (CT) of the head suggested right traumatic subarachnoid hemorrhage, cerebral contusion of the right temporal lobe, right pneumoencephalopathy, and longitudinal fracture of the left petrous bone [Figure 1].

To assess the cerebral contusion in the right temporal lobe, magnetic resonance imaging of the head was conducted on the 4<sup>th</sup> day after the injury. It suggested the involvement of the right MMA and a vein, indicating the occurrence of shunt disease [Figure 2]. Cerebral angiography of the external carotid artery (ECA) performed seven days post-injury aided in the visualization of the MMA, MMV, diploic vein (DV), superior sagittal sinus (SSS), and pterygoid plexus (PP) [Figure 3]. Cone-beam CT (CBCT) of the ECA revealed a right temporal bone fracture that was not evident on the CT scan. In addition, a direct shunt was observed from the MMA to the MMV in conjugation with the fracture line. In the lower segment of this shunt, the MMA was clearly visualized due to the presence of the contrast. However, in the regions above the shunt, the entire contrast agent in the MMA perfused the MMV, causing the MMA to appear darkened and showing a tram track appearance [Figure 4]. Considering the single direct shunt from the MMA to the MMV, coil embolization was selected as the treatment method.

A 5Fr FUBUKI guiding catheter (Asahi Intecc Co., Ltd., Aichi, Japan), along with an intermediate catheter Guidepost (Tokai Medical Products, Aichi, Japan), was used to approach the right MMA. Subsequently, CHIKAI (Asahi Intecc Co., Ltd.) was used to guide the GREACH (Tokai Medical Products) to the shunt point. Coil embolization commenced from the MMA distal to the shunt point and continued until immediately before the point. At the shunt point, the MMV was embolized with the coil, concluding with proximal MMA embolization. Seven coils were used for the embolization. In the final image, the MMA was no longer visible, and the MMV, DV, SSS, and PP were absent [Figure 5]. Postoperatively, the headache symptoms experienced by the patient had improved; she was discharged on the 20th day after the injury and exhibited no recurrence at the 1-year follow-up.

## DISCUSSION

Here, we present a case of dAVF with a single shunt from the MMA to the MMV and multiple drainage routes early in the injury after a temporal bone fracture. The patient was treated successfully with coil embolization alone.

The incidence of traumatic AVF involving MMA is 8 (1.8%) in 446 head trauma cases, signifying its relative rarity.<sup>[2]</sup> Most cases were associated with skull fractures, seven with epidural or subdural hematomas, three with multiple drainages from the MMV, and one with an MMA-to-MMV shunt [Table 1].<sup>[1,2,6,9,10,12]</sup> Among the patients who underwent endovascular treatment, coil embolization alone was performed only for the patients included in the present study. Coils and liquid embolic material were used in the remaining cases.

The MMA courses within the dura mater on the inner surface of the skull and in cases of head trauma with compromised

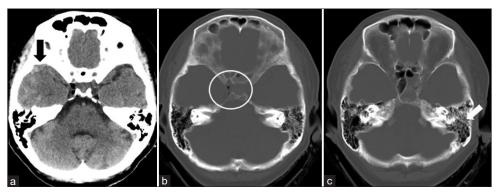

**Figure 1:** (a-c) Head computed tomography reveals a cerebral contusion in the right temporal lobe (black arrow), right pneumoencephalopathy (circle), and a left petrous bone fracture (white arrow).

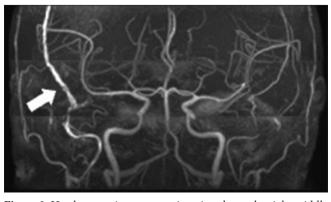

Figure 2: Head magnetic resonance imaging shows the right middle meningeal artery and a vein, indicating shunt disease (white arrow).

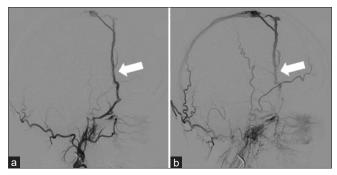

**Figure 3:** (a and b) Early (a) and late (b) arterial phases of external carotid arteriography suggest perfusion from the middle meningeal artery into the superior sagittal sinus, diploic vein, and pterygoid venous plexus (arrow).

dura mater; moreover, the MMA is susceptible to injury.<sup>[6]</sup> Histologically, the MMA lacks a tunica media in its intracranial segment.<sup>[3]</sup> These factors supposedly contribute to trauma-induced bleeding from the MMA into the veins, leading to AVFs.<sup>[7]</sup>

Anatomically, venous tracts in the periosteal dura are parallel to the MMA and its major branches, typically accompanied by two veins, creating a tram-track appearance. In addition, MMVs communicate with each other and with the venous sinus through DVs. Typically, they enter the PP through the foramen ovale but often open into the temporal venous plexus through the guiding venous tract before reaching the skull base.<sup>[2,8]</sup>

Unlike non-traumatic dAVF, traumatic AVF often involves only a single shunt in a single artery.<sup>[5]</sup> It is typically treated with transarterial embolization using coils, liquid material, or a combination of both. Proximal occlusion is ineffective in such cases, and secure occlusion of the shunt is imperative.<sup>[4]</sup>

In this case, a temporal bone fracture resulting from head trauma damaged the MMA specifically. This damage may have caused a direct shunt from the MMA to the MMV at a specific site, leading to perfusion to the DV, SSS, and PP through the MMV. Using CBCT, we accurately located the shunt point for perfusion from the MMA to MMV. This allowed us to secure the MMA and MMV beyond the shunt point using a microcatheter, and we occluded the shunt using selective coil embolization without the need for liquid embolic material.

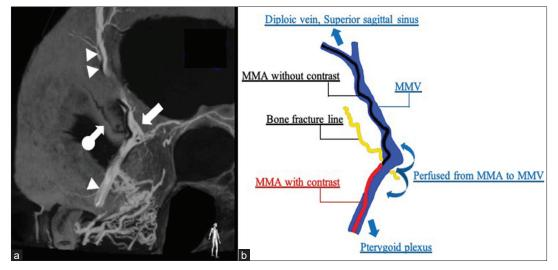

**Figure 4:** (a and b) Cone-beam computed tomography (a) and schema (b). Direct shunt from the middle meningeal artery (MMA) to middle meningeal vein (MMV)(arrow) along the bone fracture line (ball arrow). Proximal MMA with contrast (arrowhead) and distal MMA without contrast (double arrowhead).

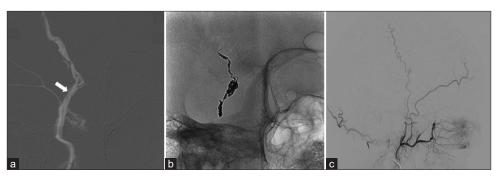

**Figure 5:** (a and b) Shunt point is identified (arrow), and seven coils are used for occlusion. (c) After coil embolization, the middle meningeal artery is no longer visualized.

Table 1: Clinical profiles of traumatic arteriovenous fistulas with a shunt from the MMA to MMV.								
Reference	Case	Age and sex	Bone fracture	Hemorrhage	Features of feeder	Drainage route from MMV	IVR treatment	Result
Freckman <i>et al.</i> <sup>[2]</sup>	1 2	65, F 40, M	Frontal, parietal Sphenoid, temporal, occipital	EDH EDH	Single branch Unknown	PP Unknown	None None	Fatal outcome Survival with severe deficits
	3	62, F	Sphenoid	SDH	Several branches	SS, SSS	None	Apallic syndrome
	4	44, F	Sphenoid	SDH, IPH	Single branch	SPS, Basilar plexus	None	Survival with severe deficits
	5	47, M	Sphenoid, both temporal	IPH	Unknown	Unknown	None	Fatal outcome
	6	44, M	Parietal	SDH	Unknown	Unknown	None	Good recovery
Takeuchi <i>et al.</i> <sup>[9]</sup>	7	57, M	-	SDH, contusion	Single branch	SS	None	Survival with sever deficits
Takeuchi <i>et al.</i> <sup>[10]</sup>	8	21, M	Temporal	SAH	Single branch	SS, CS	Unknown	Good
Vassilyadi <i>et al.</i> <sup>[12]</sup>	9	12, M	Temporal	EDH, SAH, contusion	Three branches	SS	Coil, nBCA	Good
Minami et al. <sup>[6]</sup>	10	36, M	-	-	Pseudoaneurysm	CS	Coil, glue	No deficit
Almefty et al. <sup>[1]</sup>	11	60s	-	IPH, SAH	Pseudoaneurysm	Unknown	nBCA	Stable neurological status
Our case	12	56, F	Temporal, sphenoid	Contusion	Single branch	DV, SSS, PP	Coil	Good

nBCA: N-butyl cyanoacrylate, MMA: Middle meningeal artery, MMV: Middle meningeal vein, F: Female, M: Male, EDH: Epidural hematoma, SDH: Subdural hematoma, IPH: Intraparenchymal hemorrhage, SAH: Subarachnoid hemorrhage, PP: Pterygoid plexus, SSS: Superior sagittal sinus; SPS: Superior petrosal sinus, CS: Cavernous sinus, DV: Diploic vein, IVR: Interventional radiology, SS: Sphenoparietal sinus

## CONCLUSION

We encountered a case of traumatic AVF with a direct shunt from the MMA to MMV and multiple drainage routes after head trauma. In contrast to non-traumatic dAVF, traumatic AVF commonly exhibits a direct shunt. In cases of traumatic AVF with such a direct shunt, preoperative identification of the shunt point is important, and CBCT proves to be highly useful for this. When the shunt site is identified accurately, selective coil embolization alone can be used to treat the shunt safely.

#### Ethical approval

The Institutional Review Board approval is not required.

#### Declaration of patient consent

The authors certify that they have obtained all appropriate patient consent.

#### Financial support and sponsorship

Nil.

## **Conflicts of interest**

There are no conflicts of interest.

# Use of artificial intelligence (AI)-assisted technology for manuscript preparation

The authors confirm that there was no use of artificial intelligence (AI)-assisted technology for assisting in the writing or editing of the manuscript and no images were manipulated using AI.

## REFERENCES

- Almefty RO, Kalani MY, Ducruet AF, Crowley RW, McDougall CG, Albuquerque FC. Middle meningeal arteriovenous fistulas: A rare and potentially high-risk Dural arteriovenous fistula. Surg Neurol Int 2016;7(Suppl 9):S219-22.
- Freckmann N, Sartor K, Herrmann HD. Traumatic arteriovenous fistulae of the middle meningeal artery and neighbouring veins or Dural sinuses. Acta Neurochir (Wien) 1981;55:273-81.
- 3. Hassler O. Medial defects in the meningeal arteries. J Neurosurg 1962;19:337-40.
- Kawaguchi T, Kawano T, Kaneko Y, Ooasa T, Ooigawa H, Ogasawara S. Traumatic lesions of the bilateral middle meningeal arteries--case report. Neurol Med Chir (Tokyo) 2002;42:221-3.
- Luo CB, Teng MM, Chang FC, Chang CY. Traumatic indirect carotid cavernous fistulas: Angioarchitectures and results of transarterial embolization by liquid adhesives in 11 patients. Surg Neurol 2009;71:216-22.

- 6. Minami H, Miki T, Kakita H, Matsumoto H, Tominaga S, Yamaura I, *et al.* Traumatic aneurysm of the middle meningeal artery presenting with traumatic middle meningeal arteriovenous fistula: A case report. J Neuroendovasc Ther 2015;9:84-9.
- Nakamura K, Tsugane R, Ito H, Obata H, Narita H. Traumatic arterio-venous fistula of the middle meningeal vessels. J Neurosurg 1966;25:424-9.
- 8. Shapiro M, Raz E, Nossek E, Srivatanakul K, Walker M, Mir O, *et al.* Dural venous system: Angiographic technique and correlation with *ex vivo* investigations. J Neurointerv Surg 2022;14:196-201.
- Takeuchi S, Takasato Y, Masaoka H, Hayakawa T, Otani N, Yoshino Y, *et al.* Case of traumatic Dural arteriovenous fistula presenting as an acute subdural hematoma and an intracerebral hematoma. A case report. No Shinkei Geka [Neurol Surg] 2008;36:907-10.
- Takeuchi S, Takasato Y, Masaoka H, Hayakawa T, Otani N, Yoshino Y, *et al.* A case of traumatic middle meningeal arteriovenous fistula on the side of the head opposite to the injured side. No Shinkei Geka [Neurol Surg] 2009;37:983-6.
- 11. Tao Y, Niu Y, Zhu G, Chen Z. Endovascular treatment of a traumatic Dural arteriovenous fistula of the superior sagittal sinus using dual lumen balloon microcatheter. Neurosciences (Riyadh) 2016;21:158-6.
- 12. Vassilyadi M, Mehrotra N, Shamji MF, Michaud J. Pediatric traumatic Dural arteriovenous fistula. Can J Neurol Sci 2009;36:751-6.

How to cite this article: Aiura R, Hirose E, Hirato M, Umesaki A, Nakayama S, Tsumoto T. Traumatic arteriovenous fistula of the middle meningeal artery treated with selective coil embolization: A case report. Surg Neurol Int. 2024;15:51. doi: 10.25259/SNI\_19\_2024

#### Disclaimer

The views and opinions expressed in this article are those of the authors and do not necessarily reflect the official policy or position of the Journal or its management. The information contained in this article should not be considered to be medical advice; patients should consult their own physicians for advice as to their specific medical needs.